Southbay October 2023
Webcases

23-1001

Andrew Xiao and Malary Mani; SFVA

72-year-old male with retroperitoneal mass & enlarged supraclavicular lymph nodes. He undergoes lymph node excision.



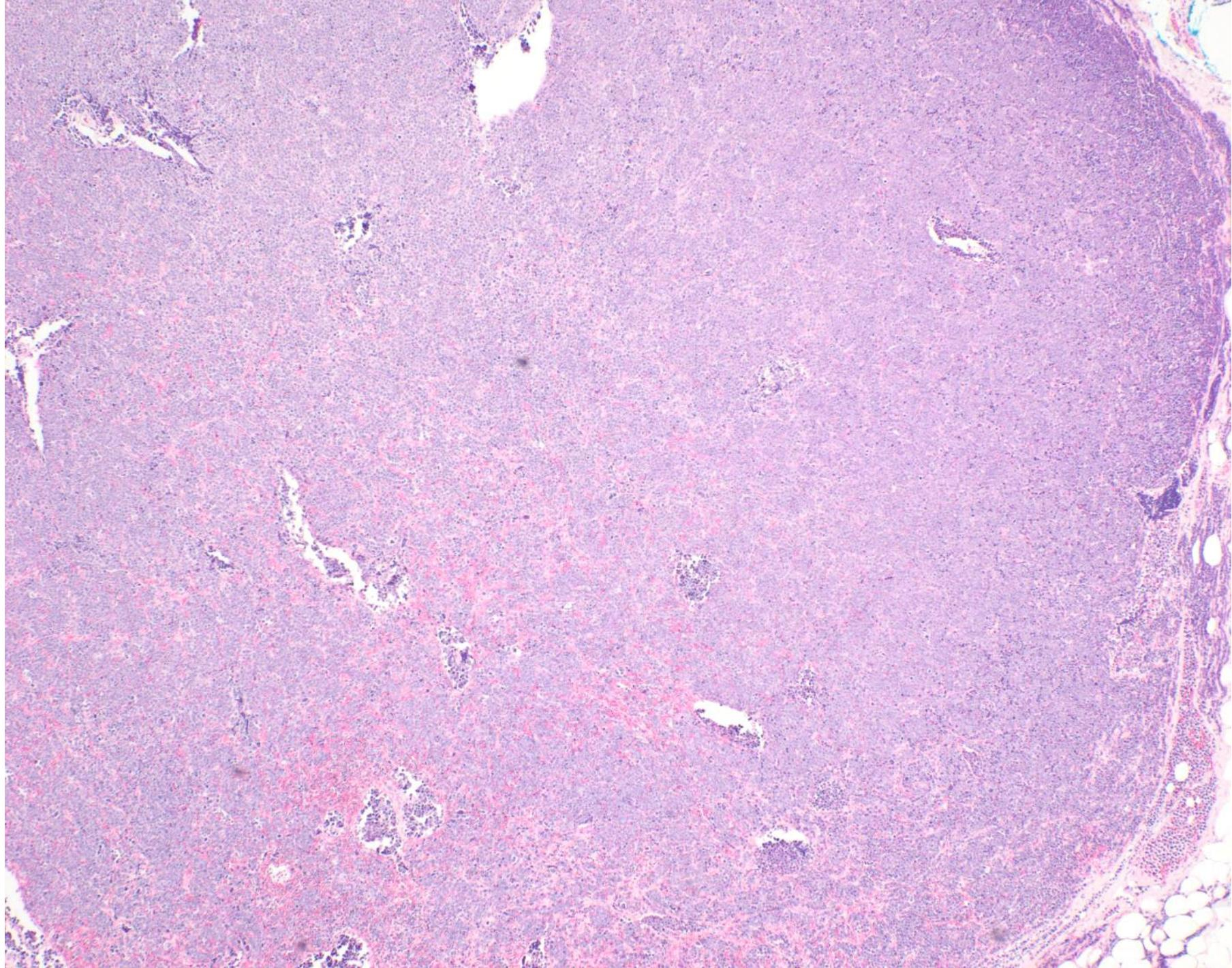

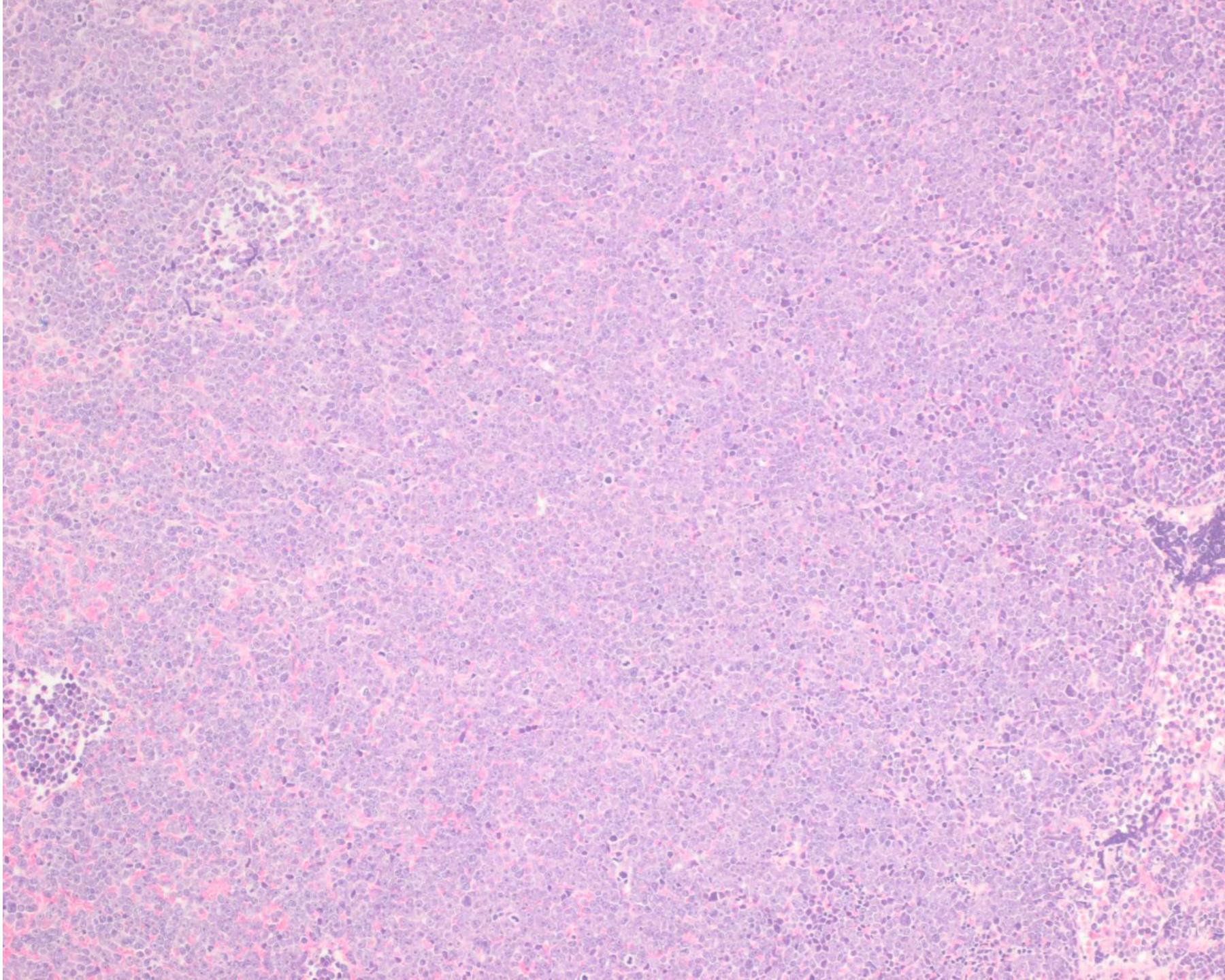

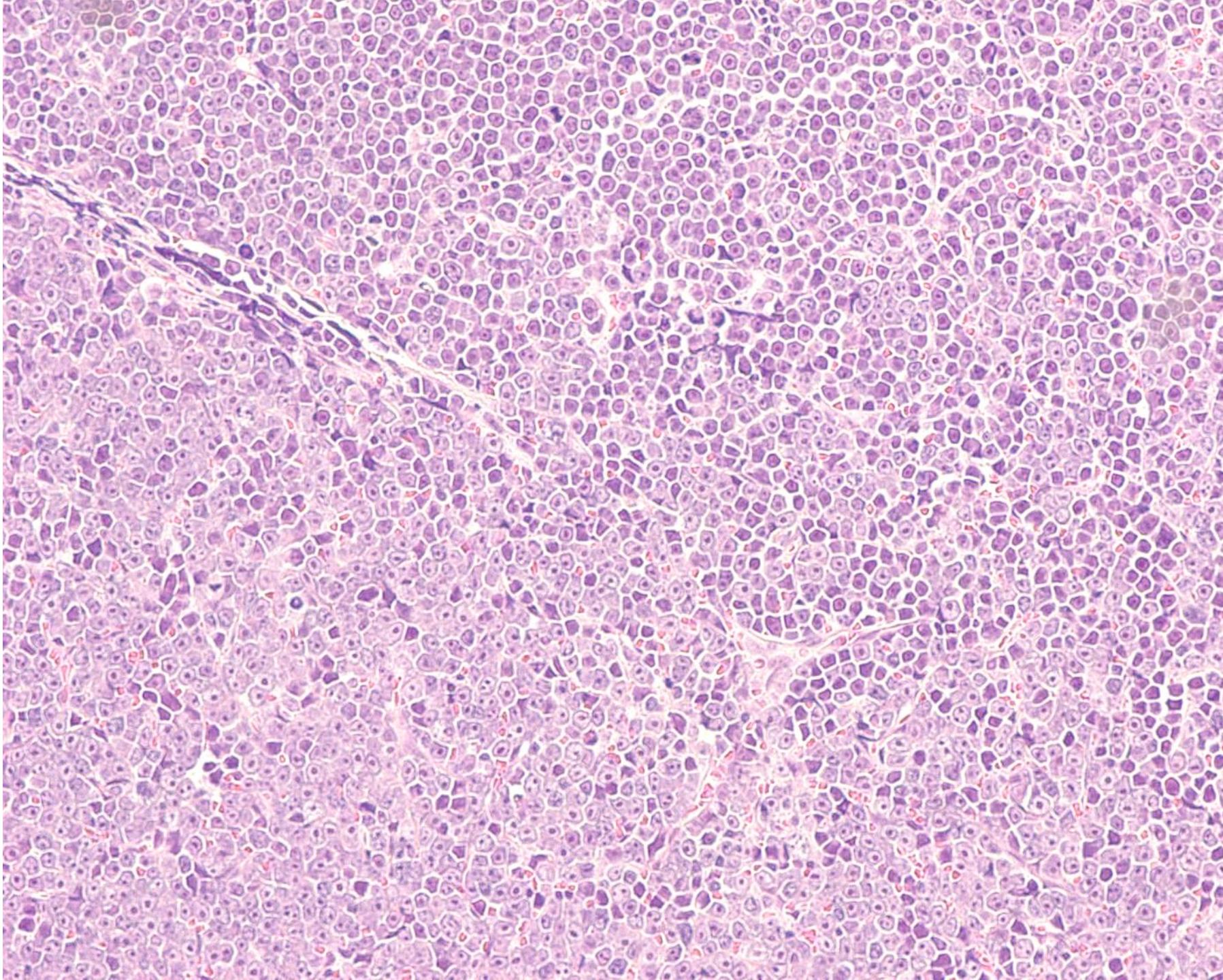

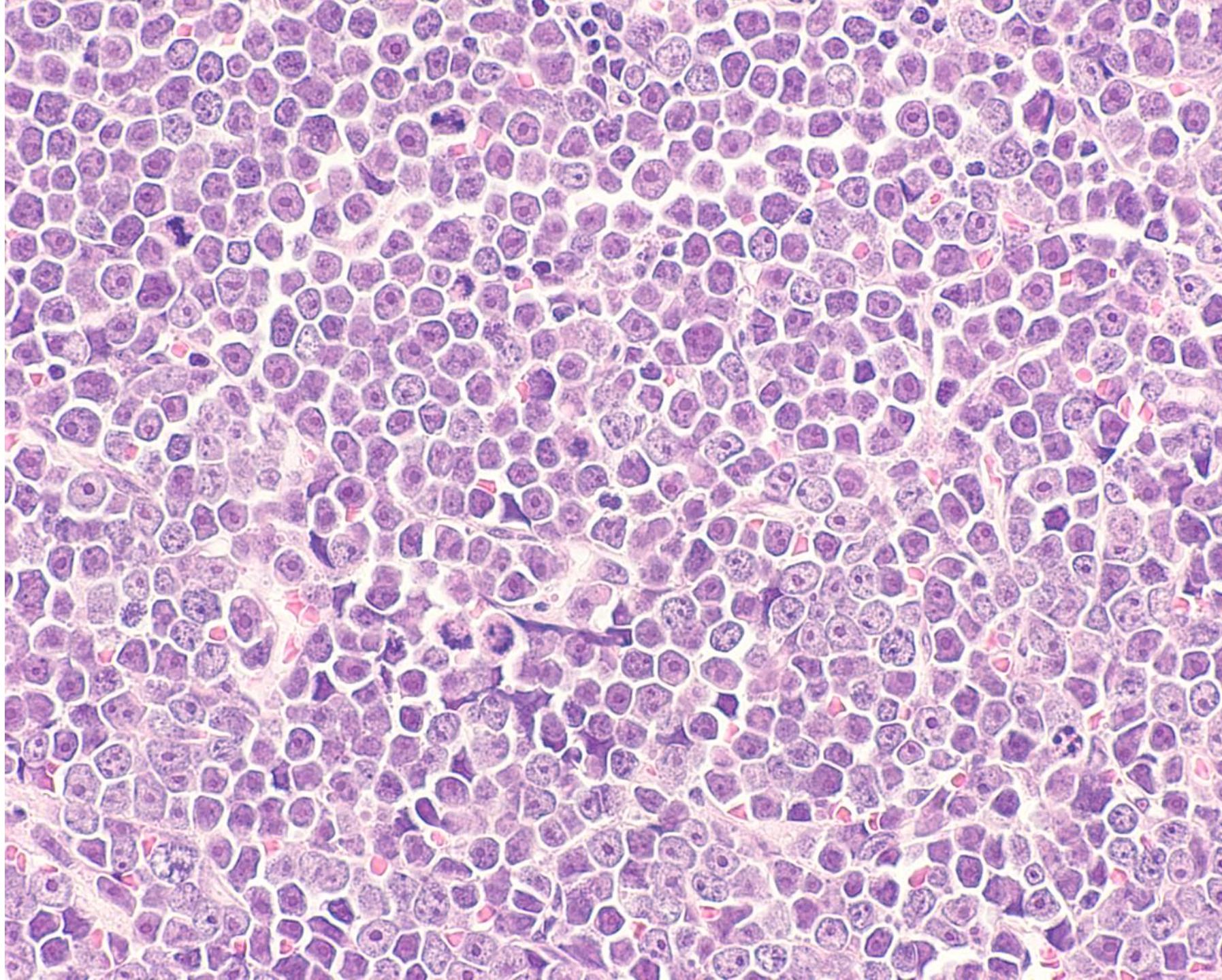

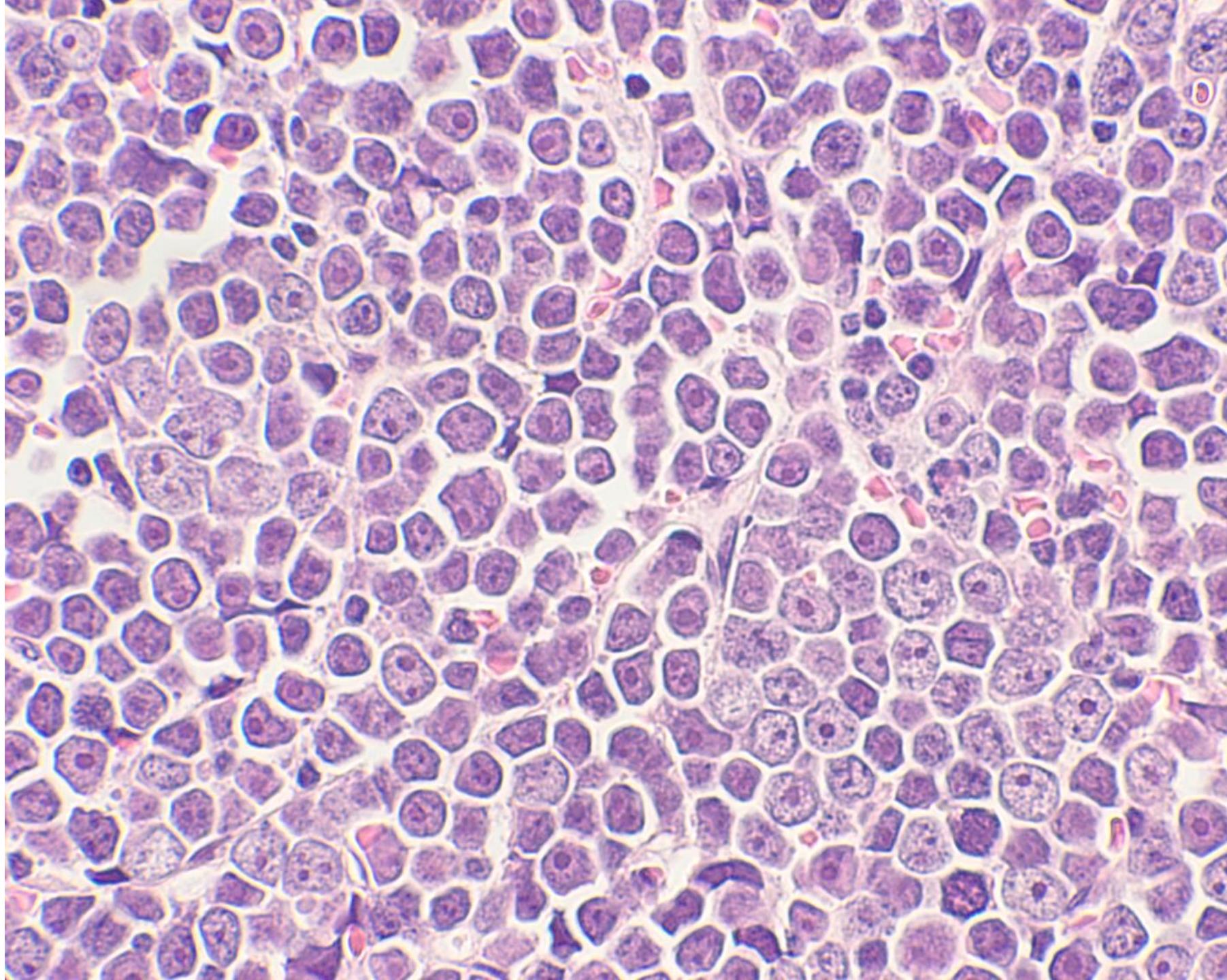

CD3



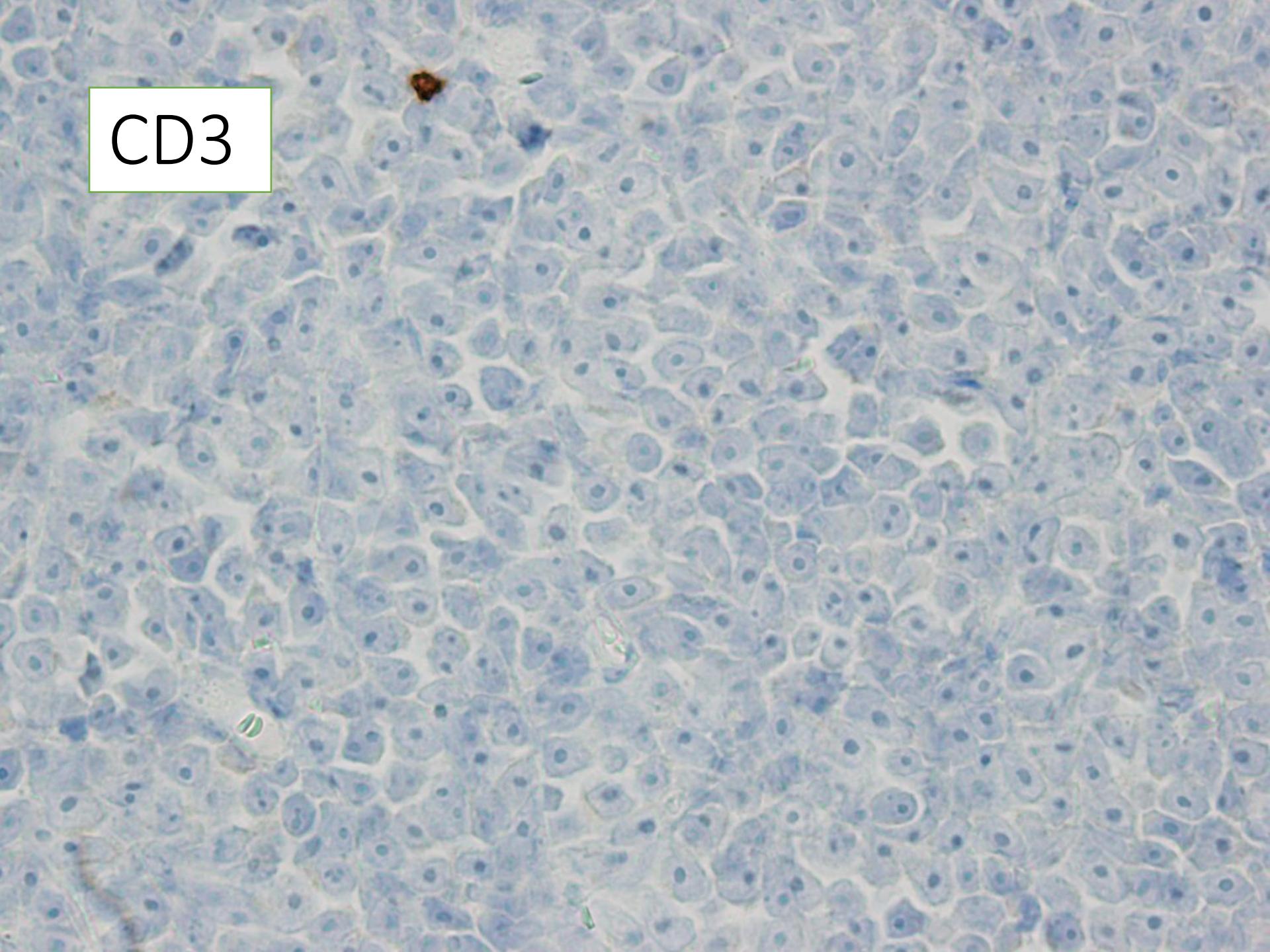

CD20



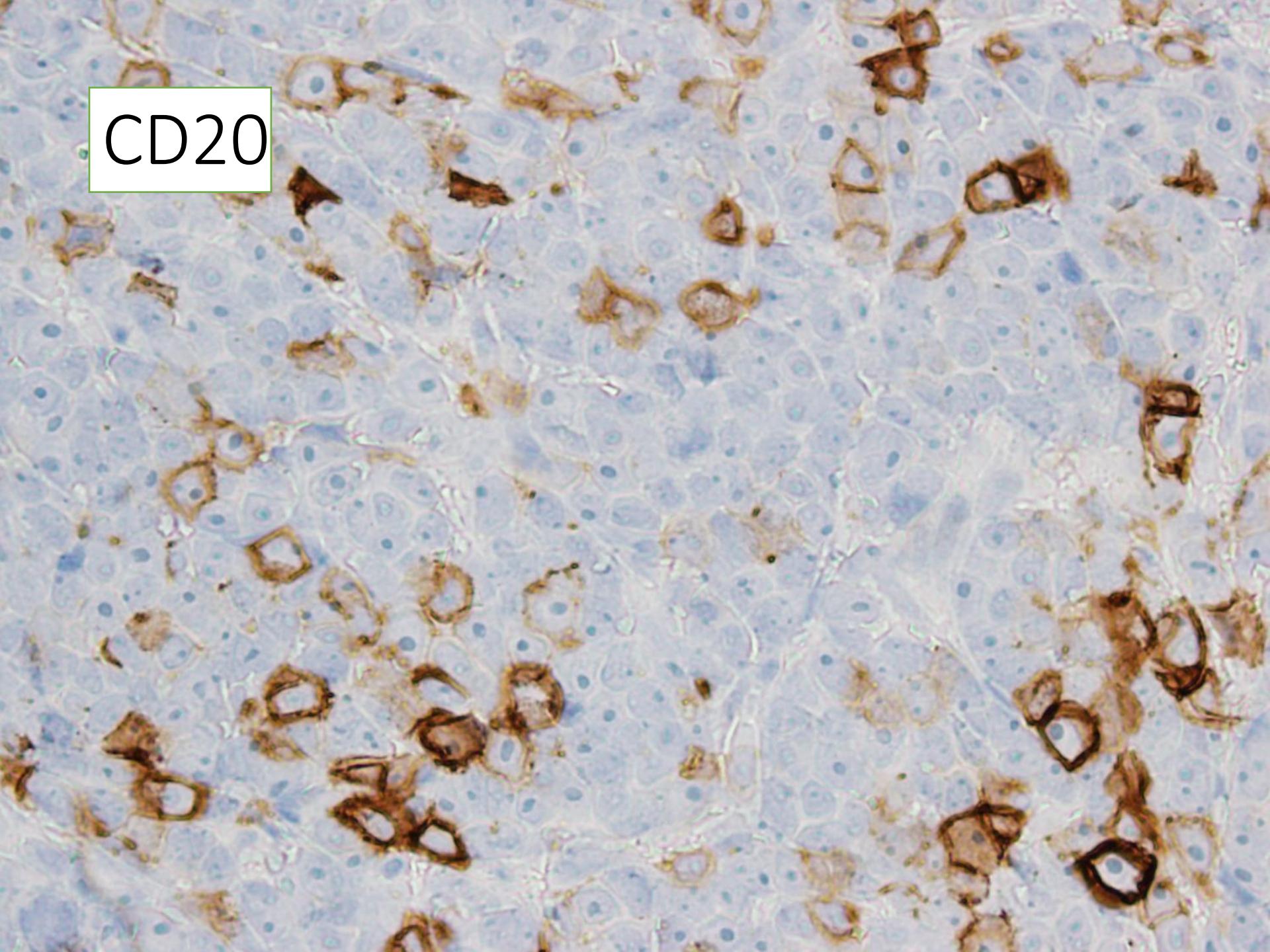

PAX5



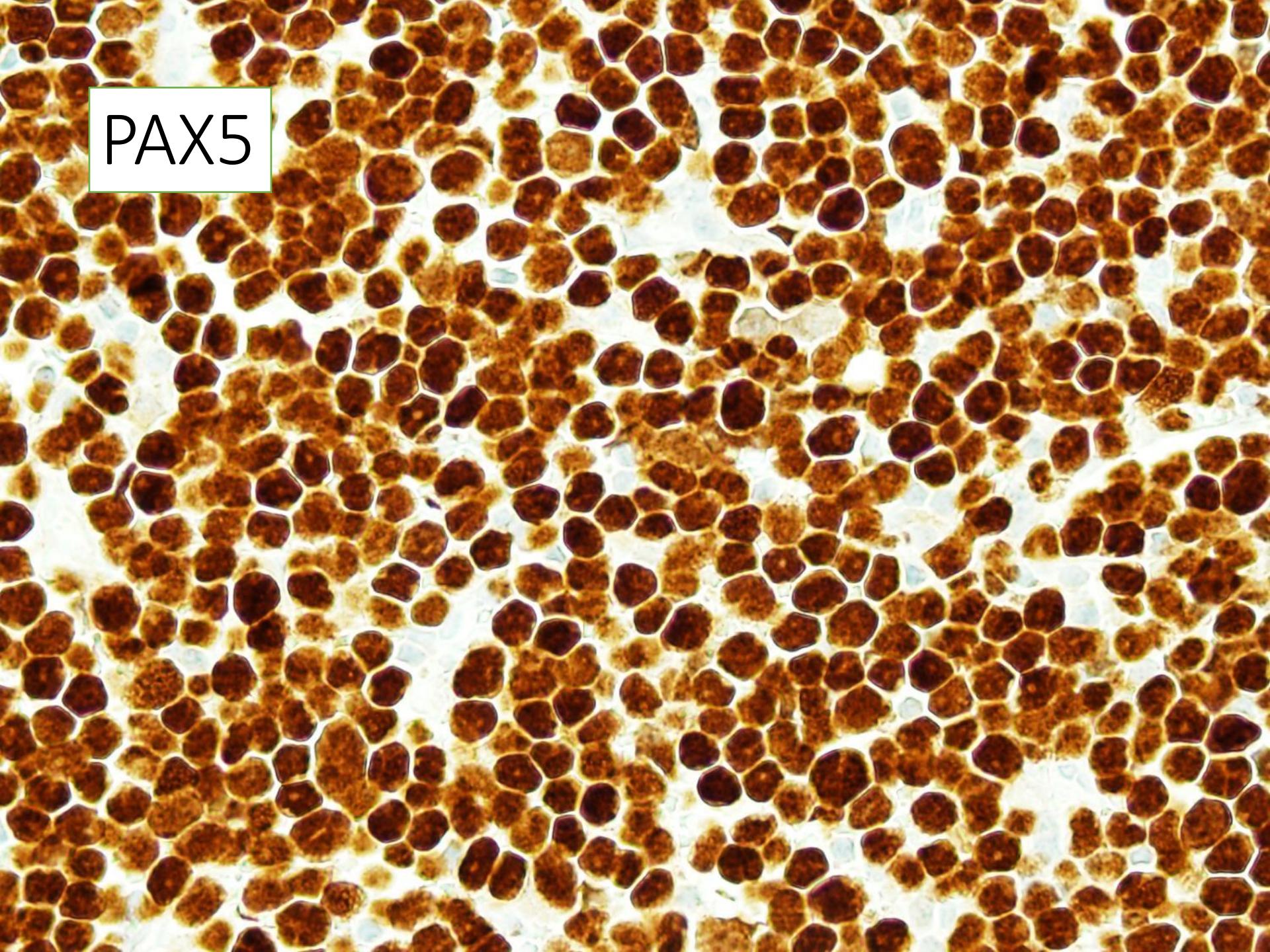

CD10



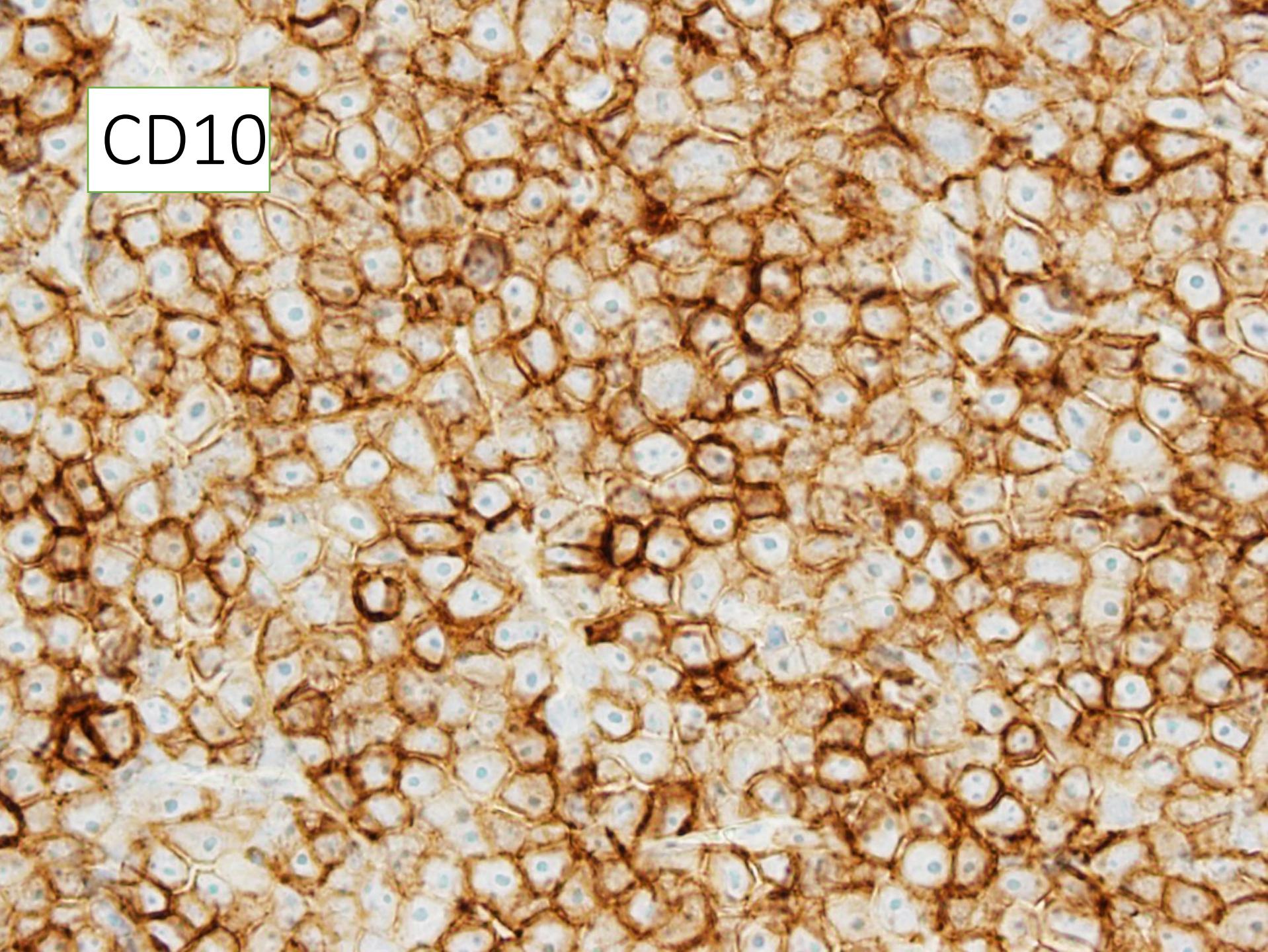

DIAGNOSIS?

23-1002

Armen Khararjian; Walnut Creek Kaiser Permanente

Middle aged woman with a 6 cm renal mass

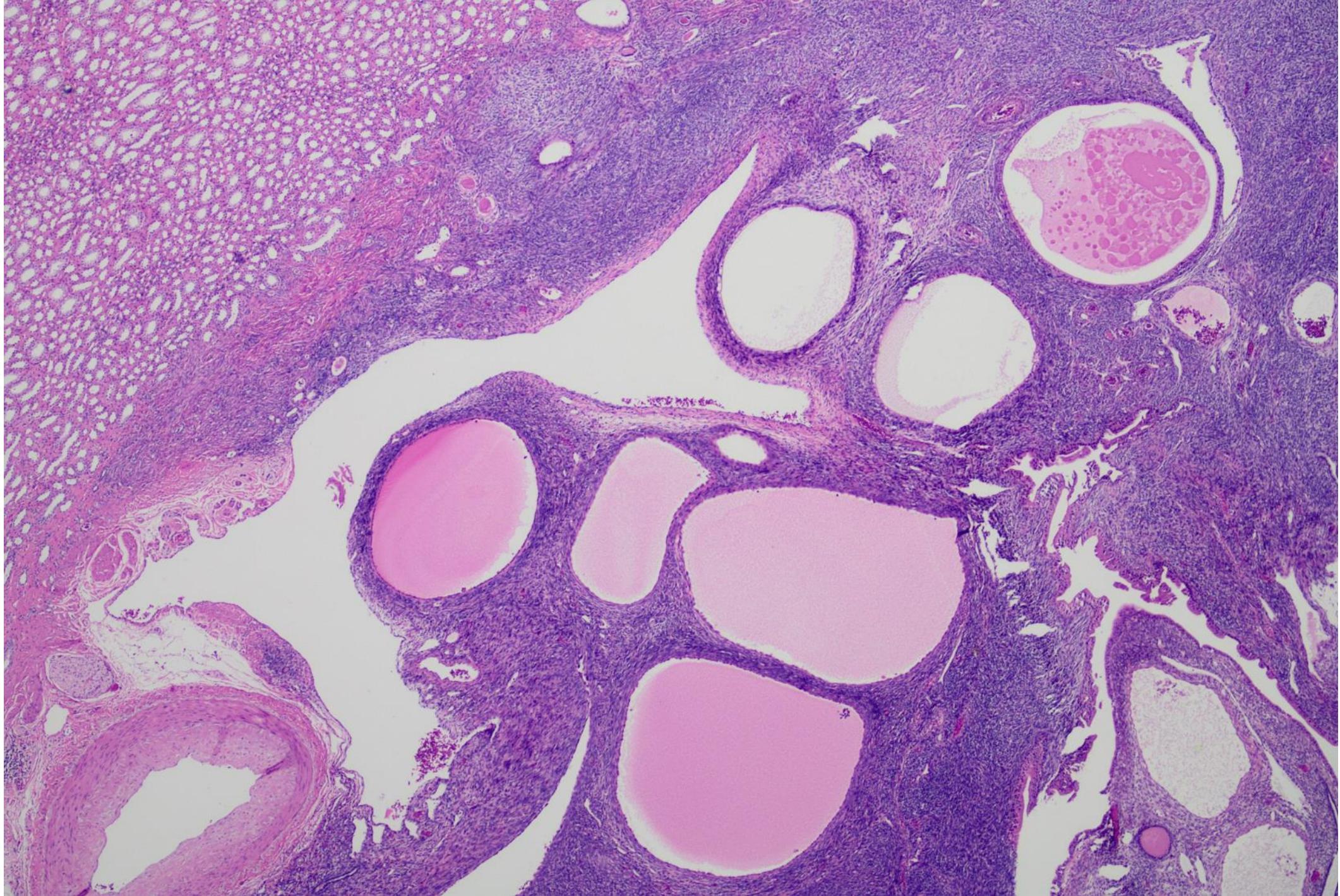

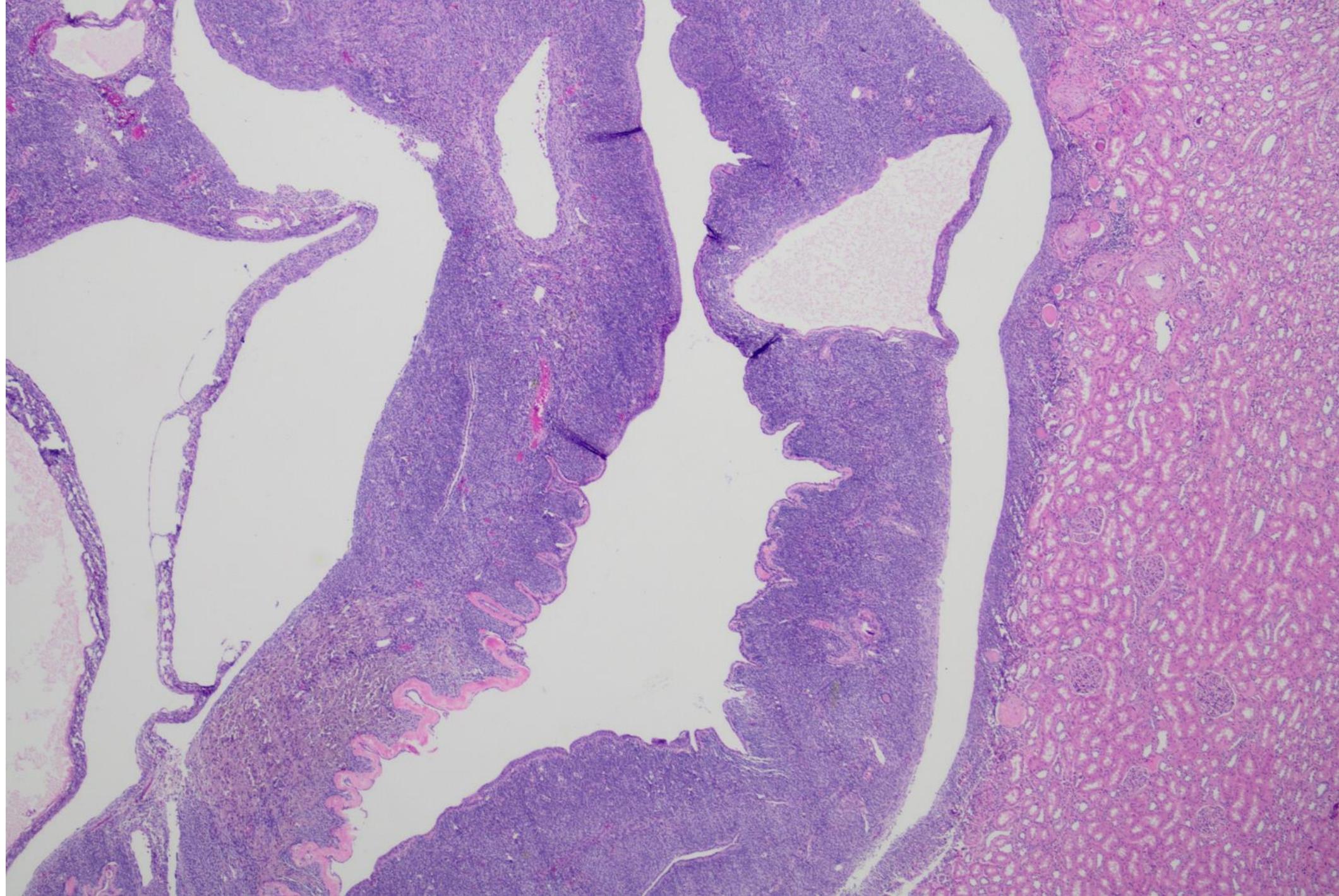

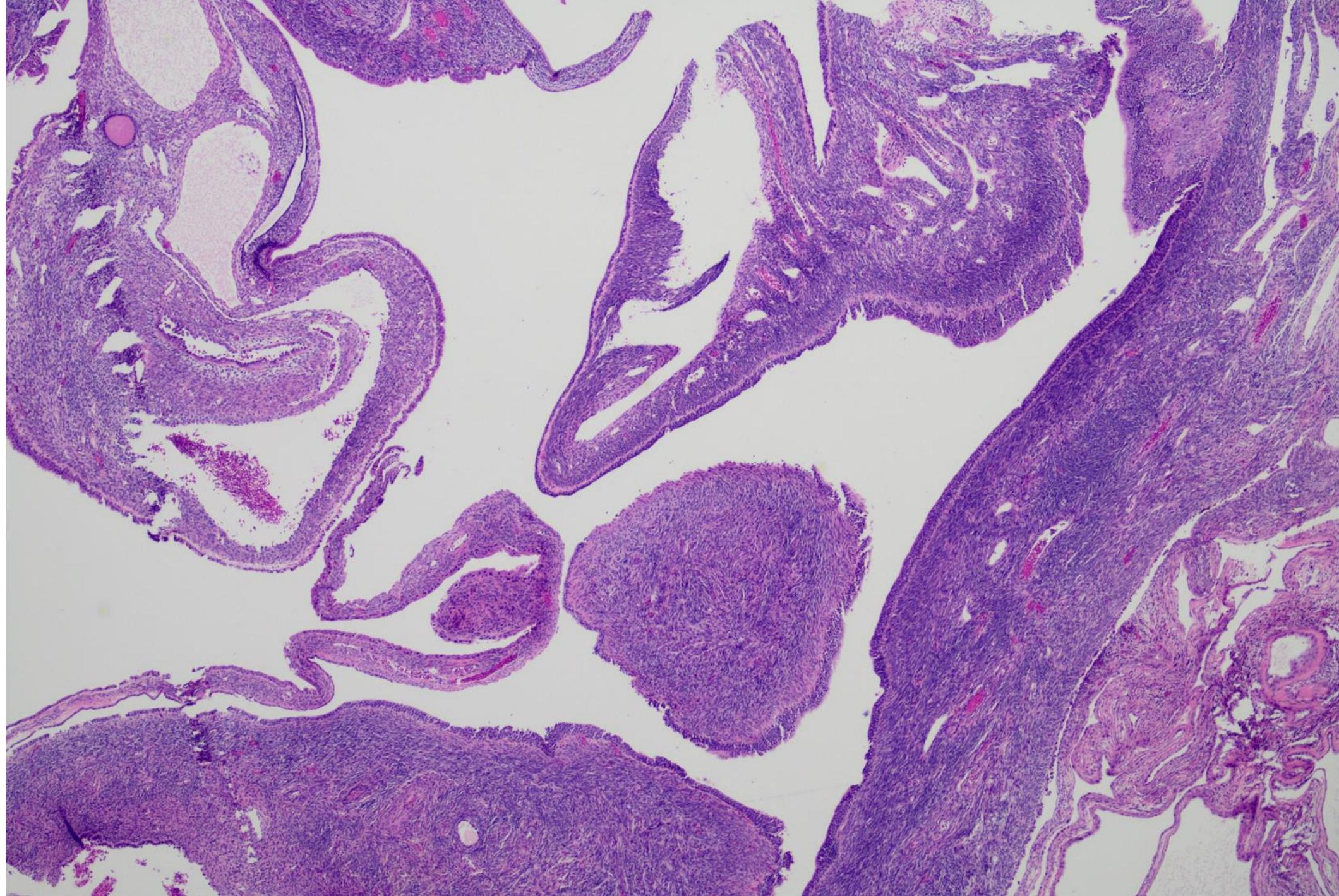

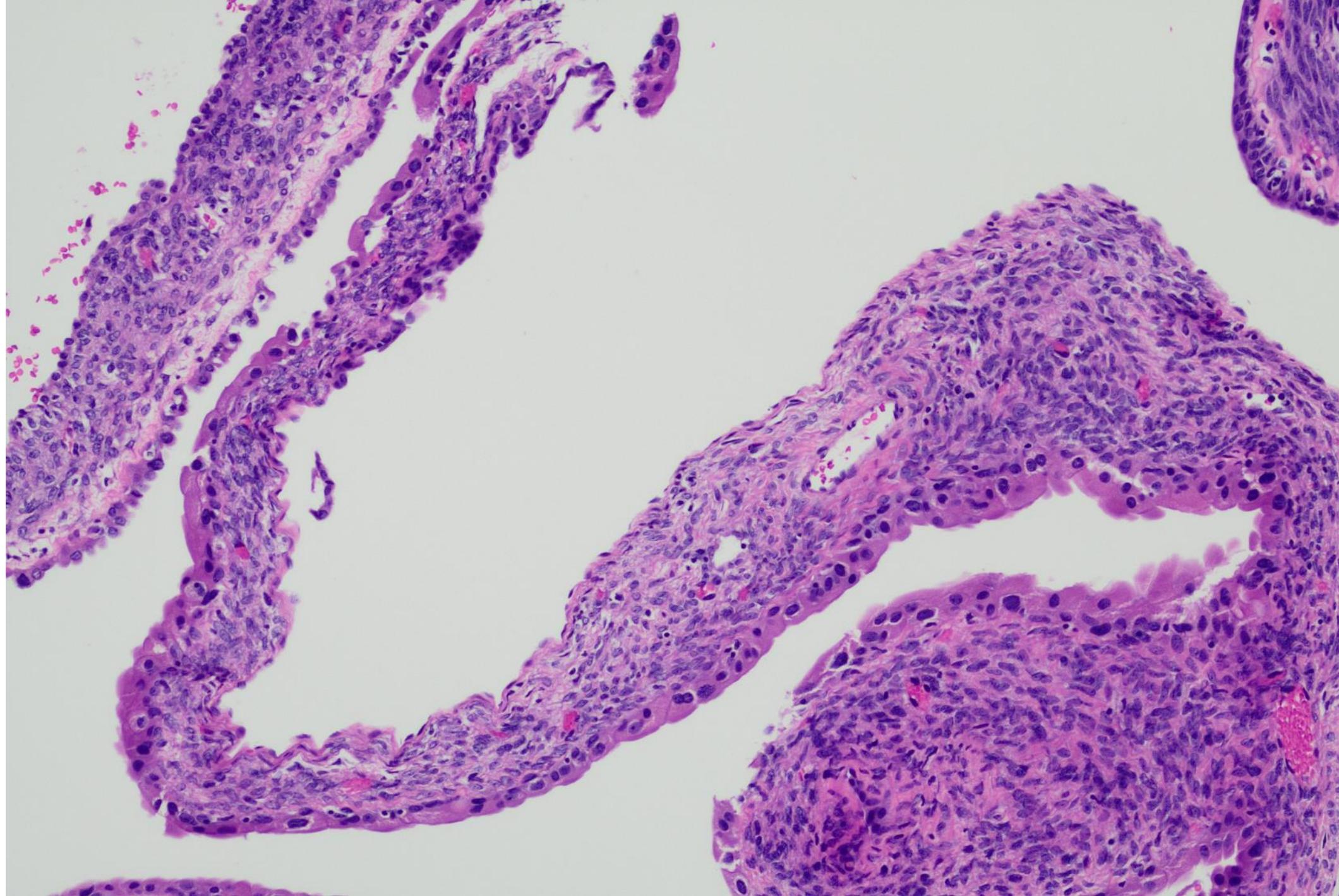

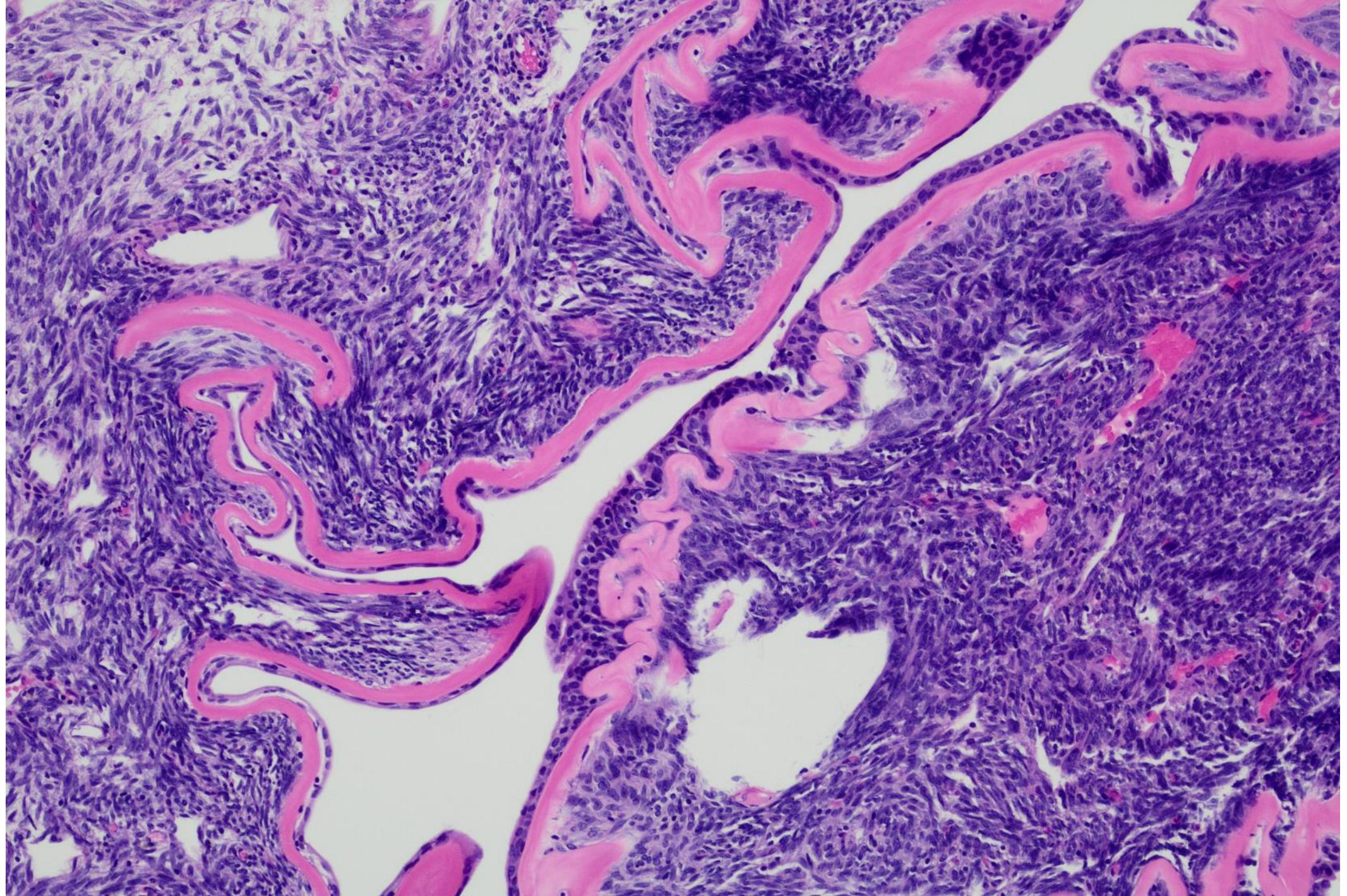

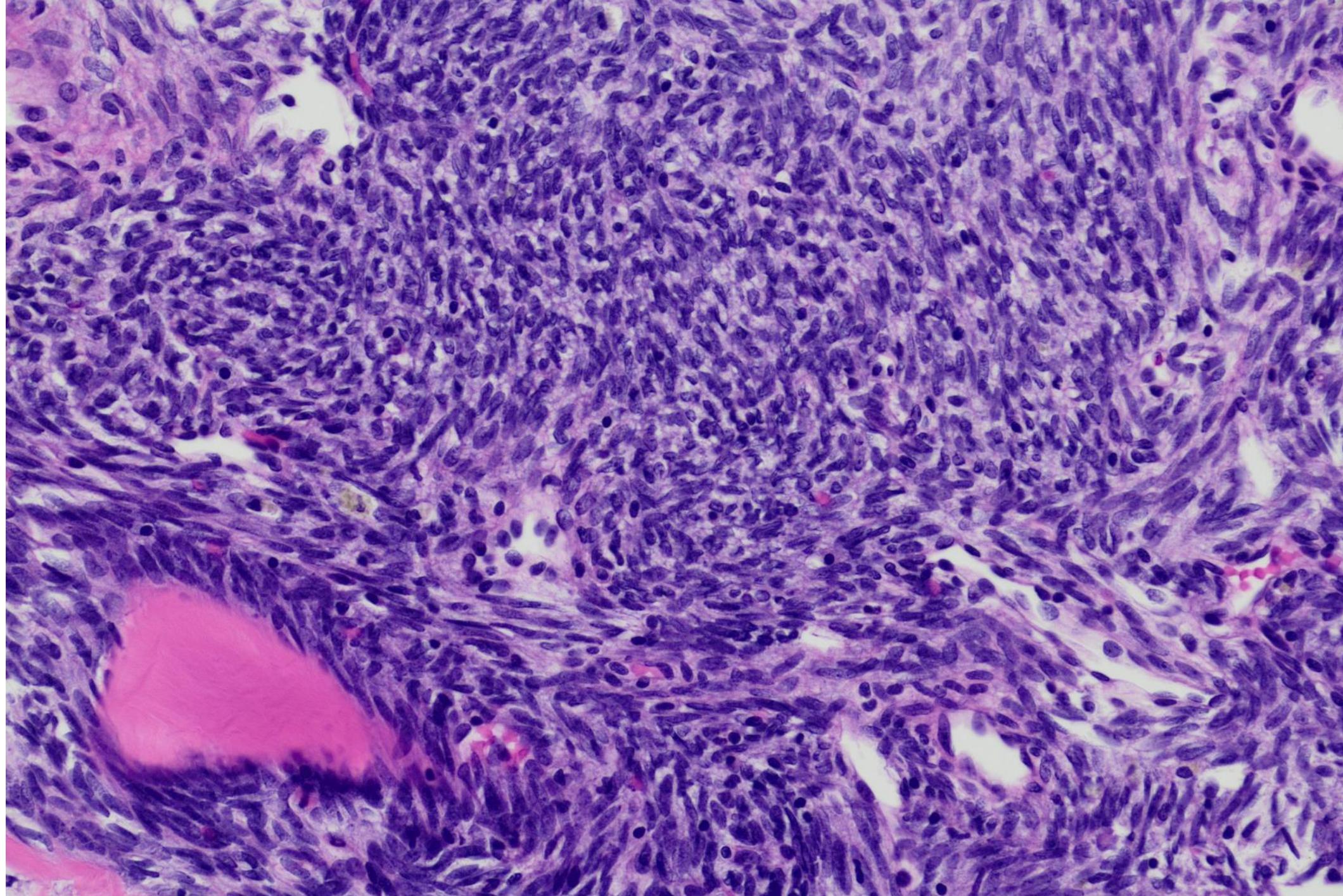

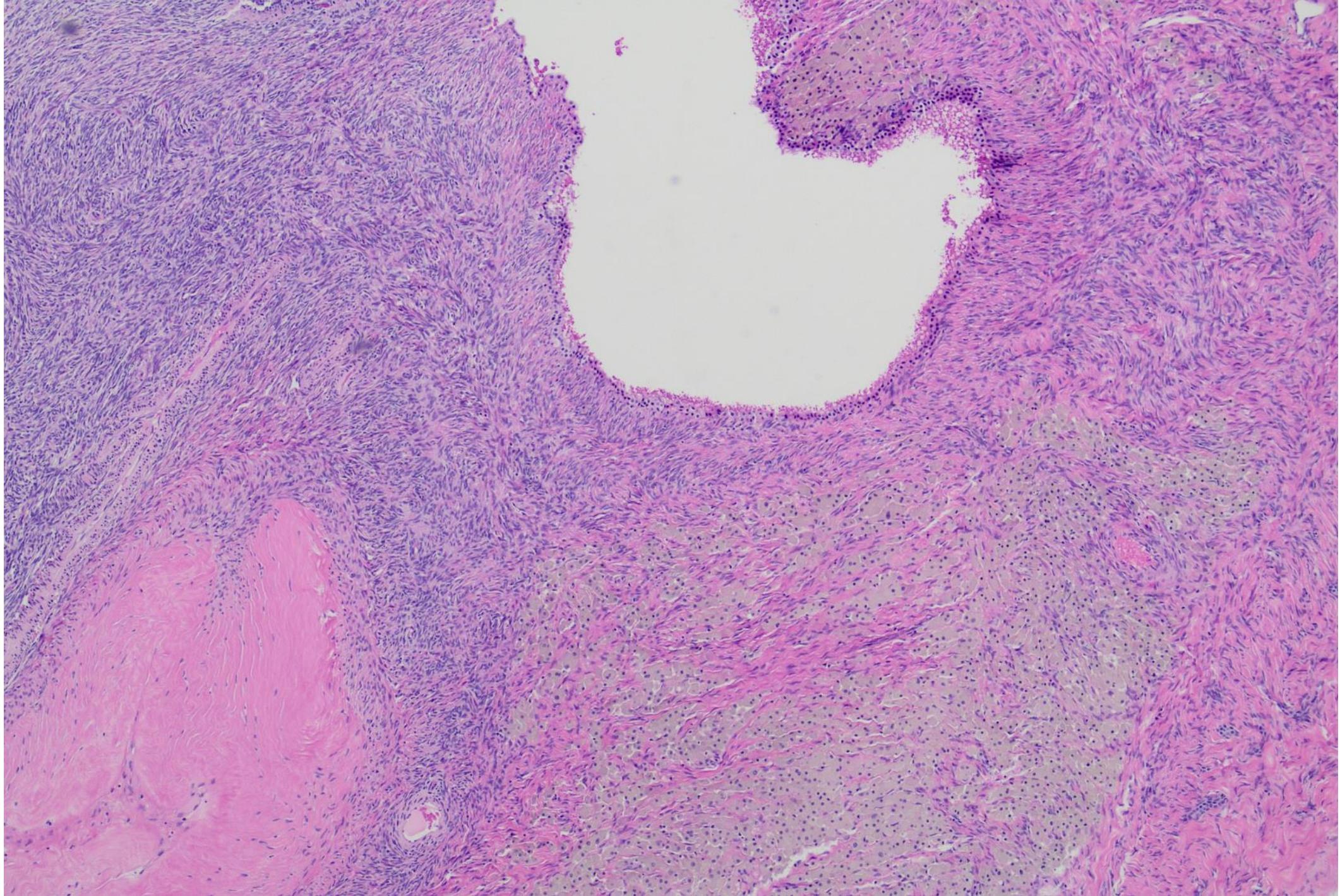

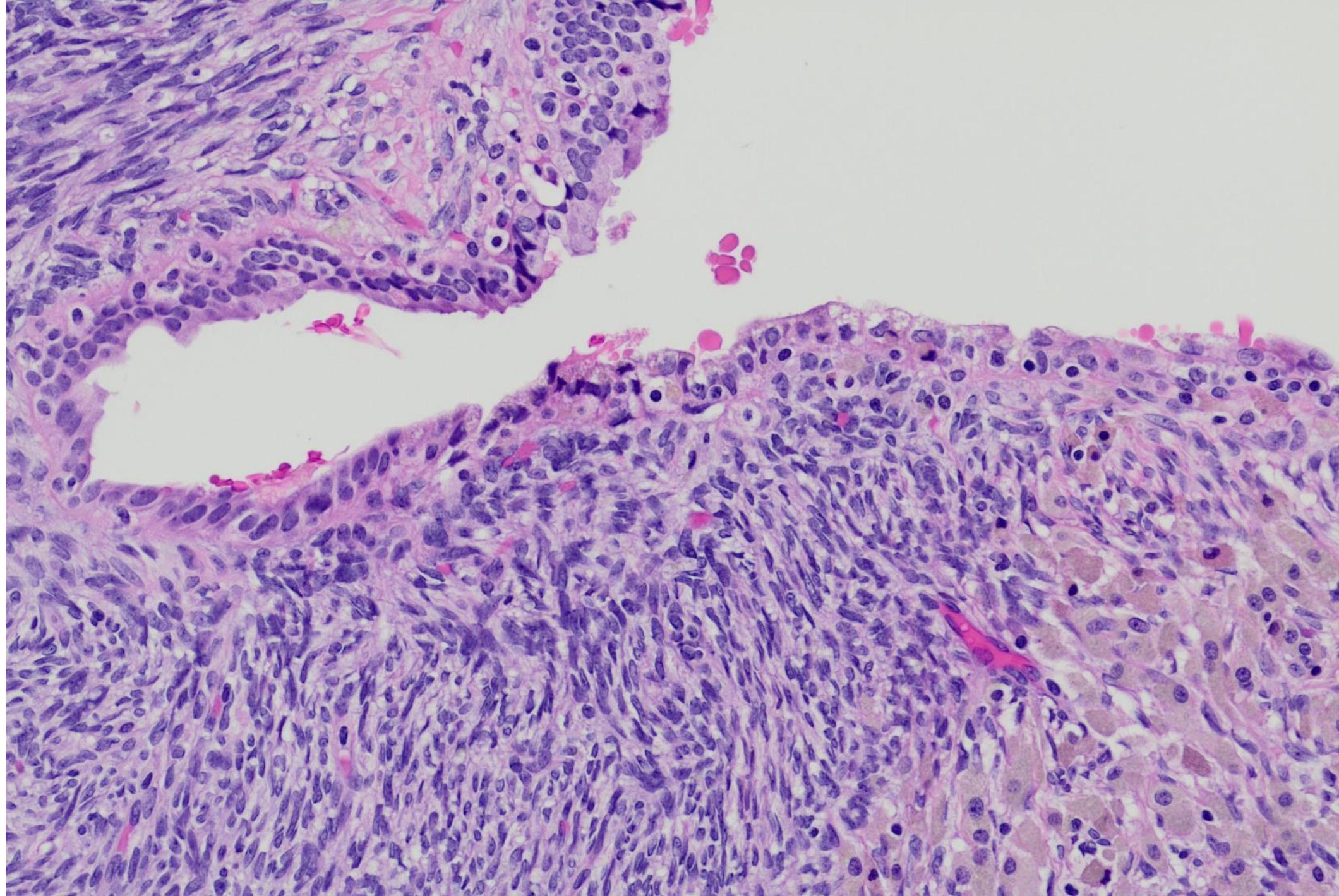

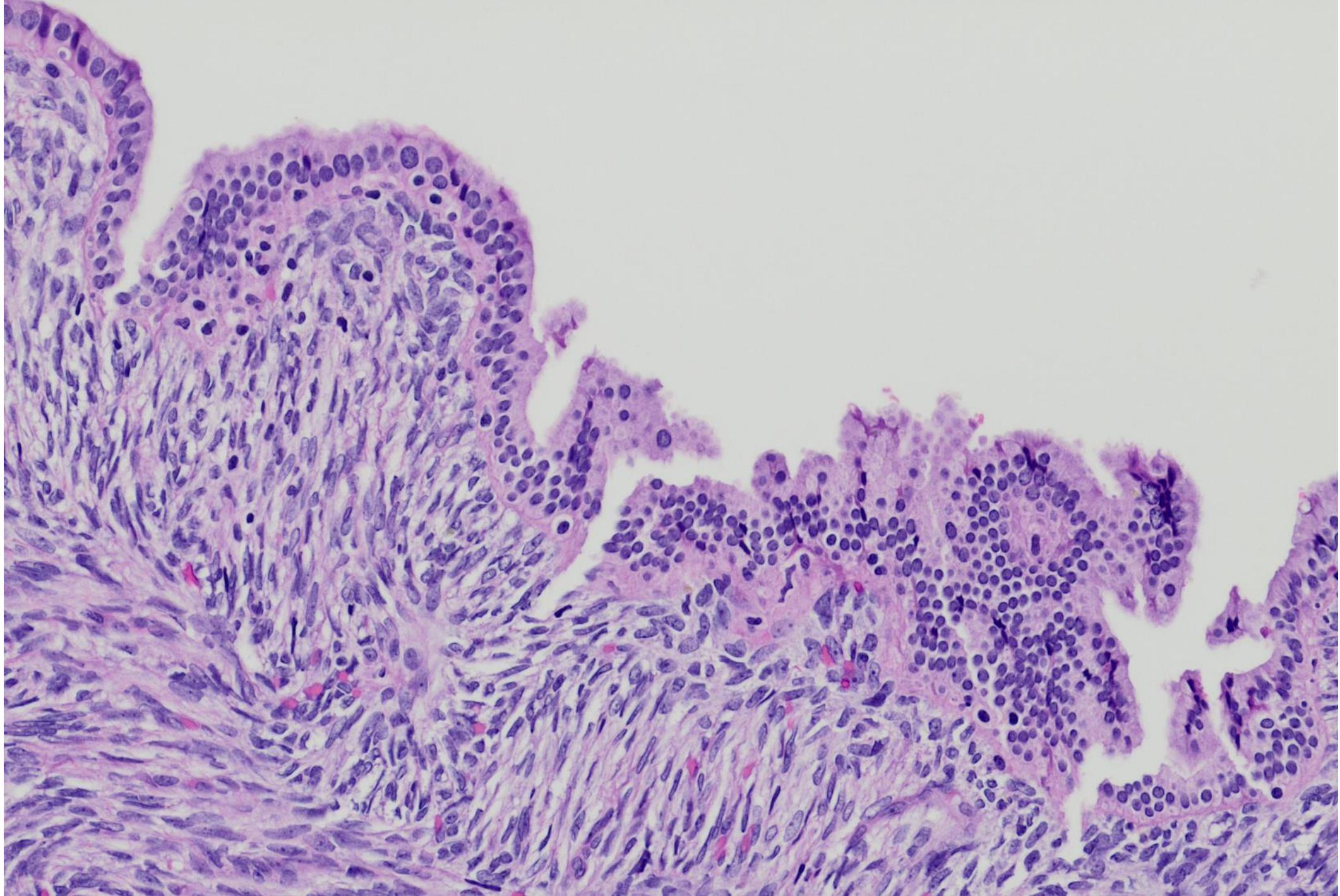

DIAGNOSIS?

23-1003

Armen Khararjian: Walnut Creek Kaiser Permanente

Young adult male with Evans Syndrome presented with N/V, abdominal pain, and diarrhea. Biopsy of duodenum is shown.









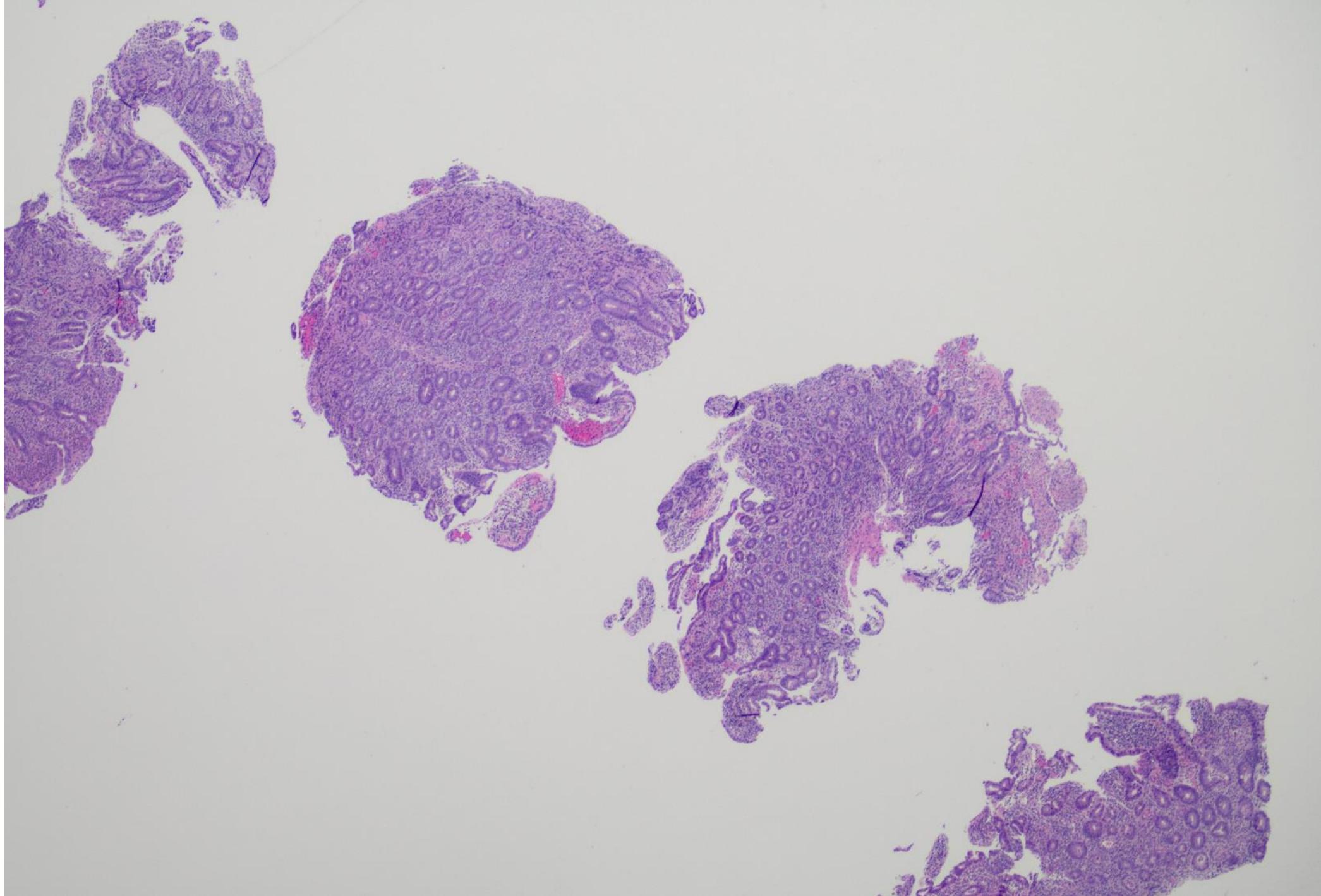

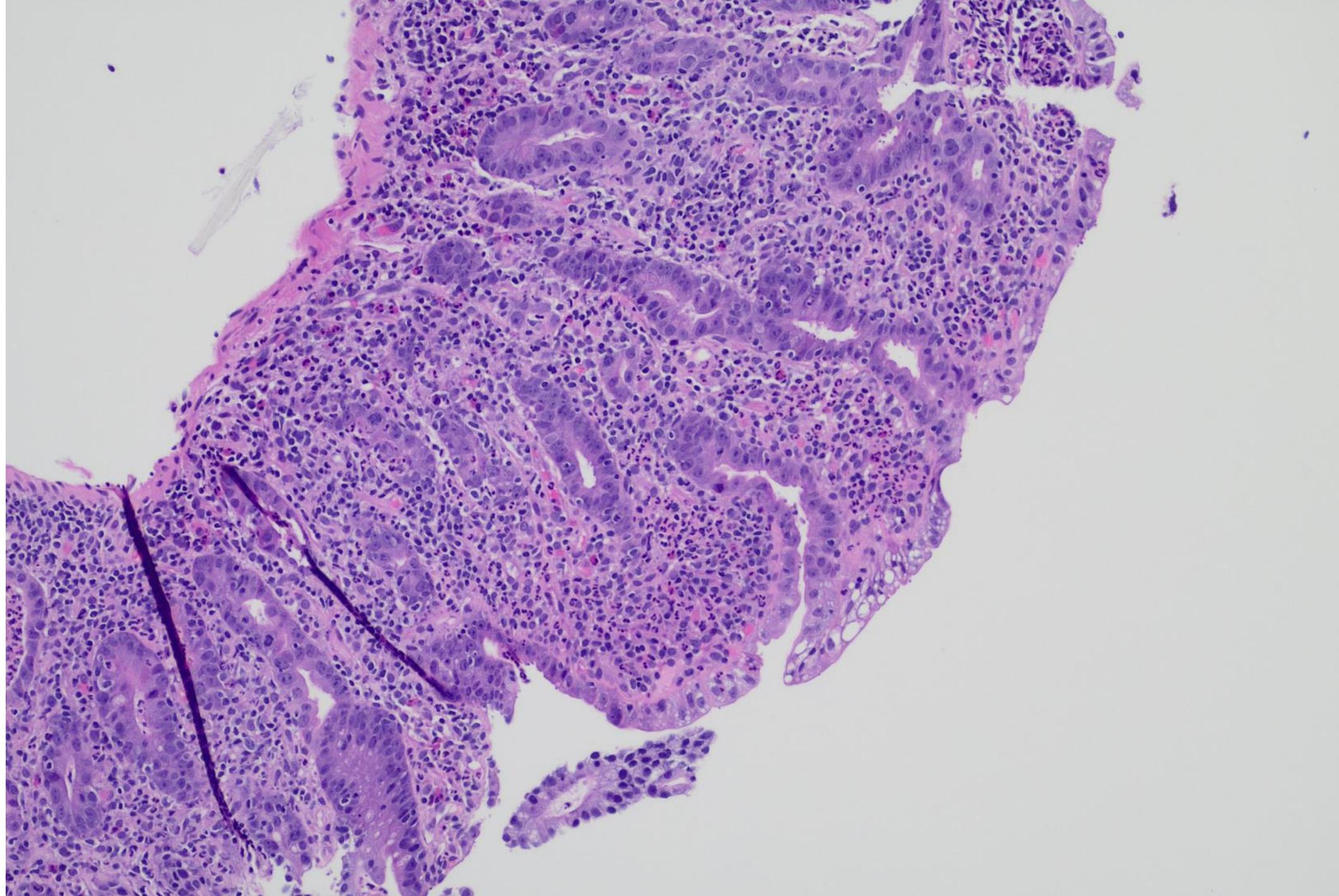

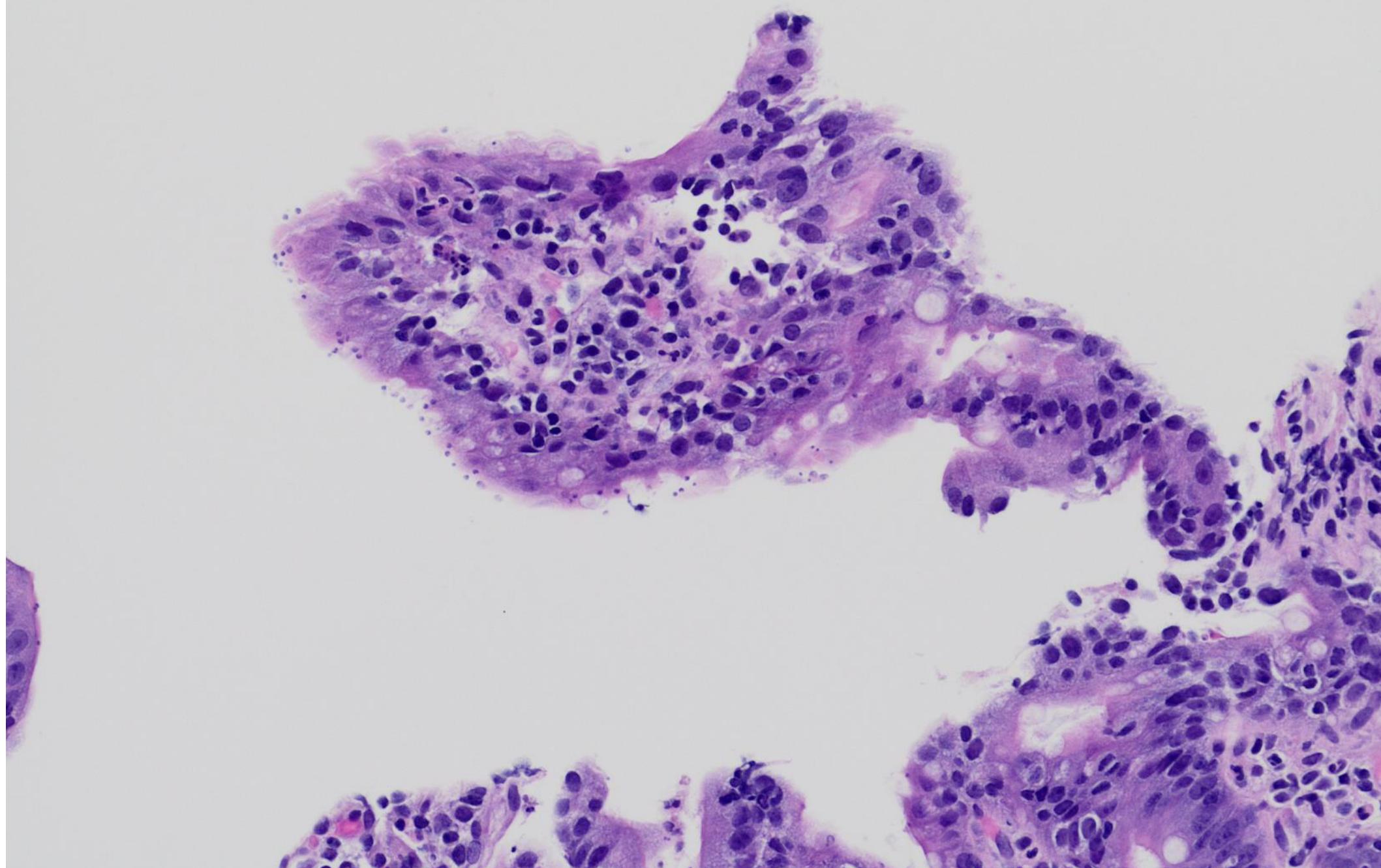

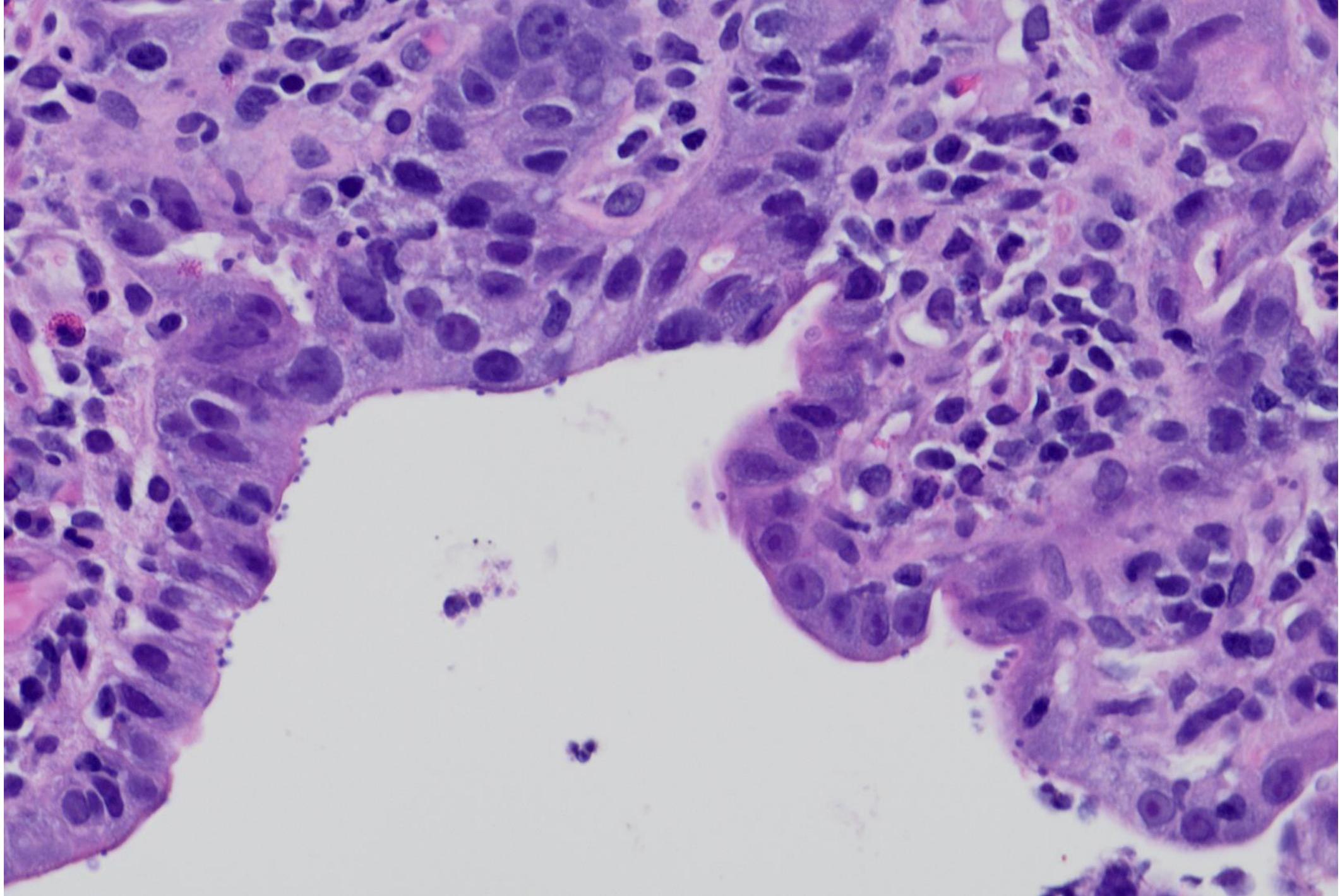

DIAGNOSIS?

23-1004

Austin McHenry/Brooke Howitt; Stanford

62F w/ abdominal pain, urinary retention/UTI, constipation. CT Ab/Pel: 11.8 cm peripherally enhancing, centrally hypoattenuating/necrotic appearing mass within pelvis, posteriorly displacing/indistinguishable from the proximal-mid rectum; CA125 51, CEA 3.9, CA19-9 43.

Endomyometrium

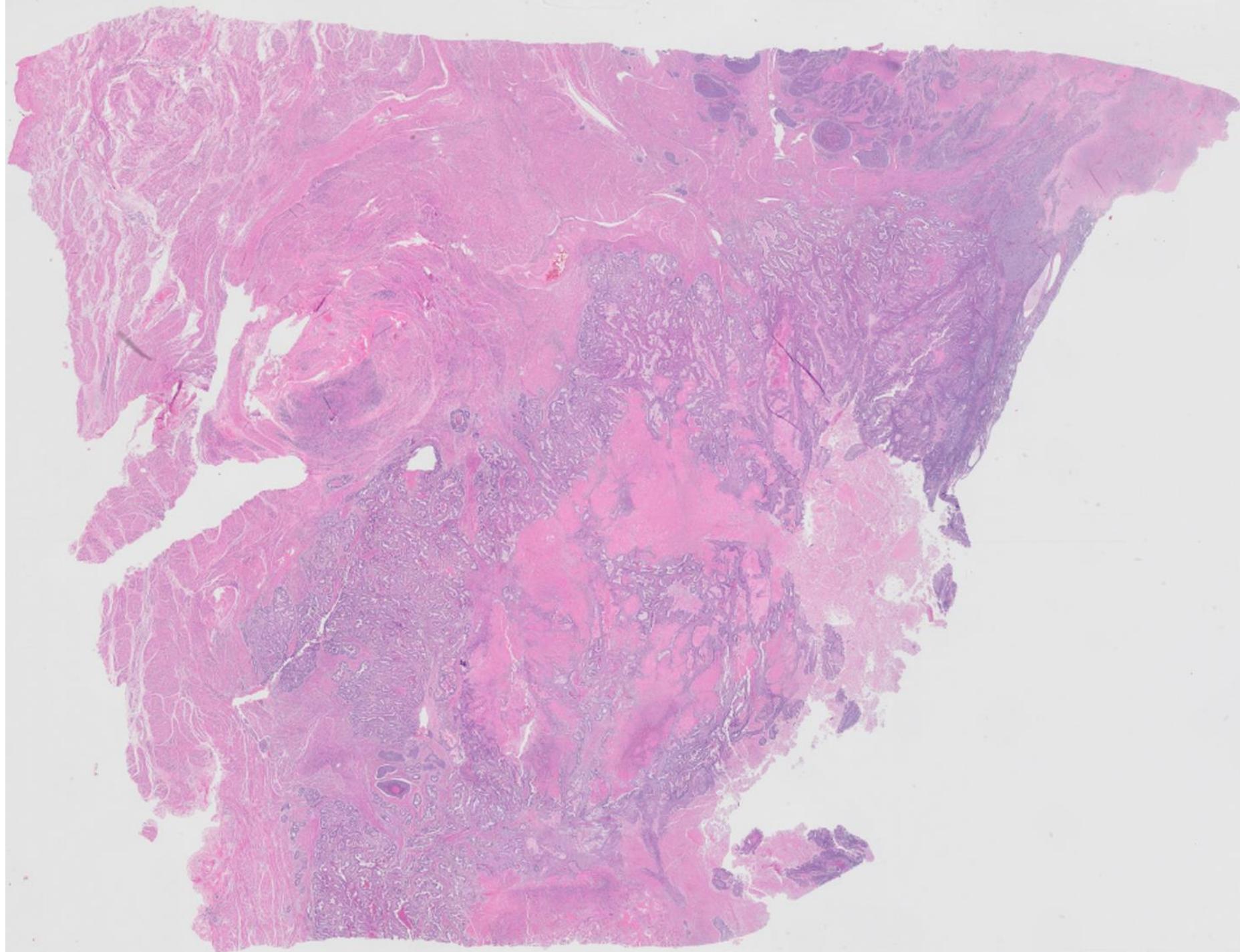

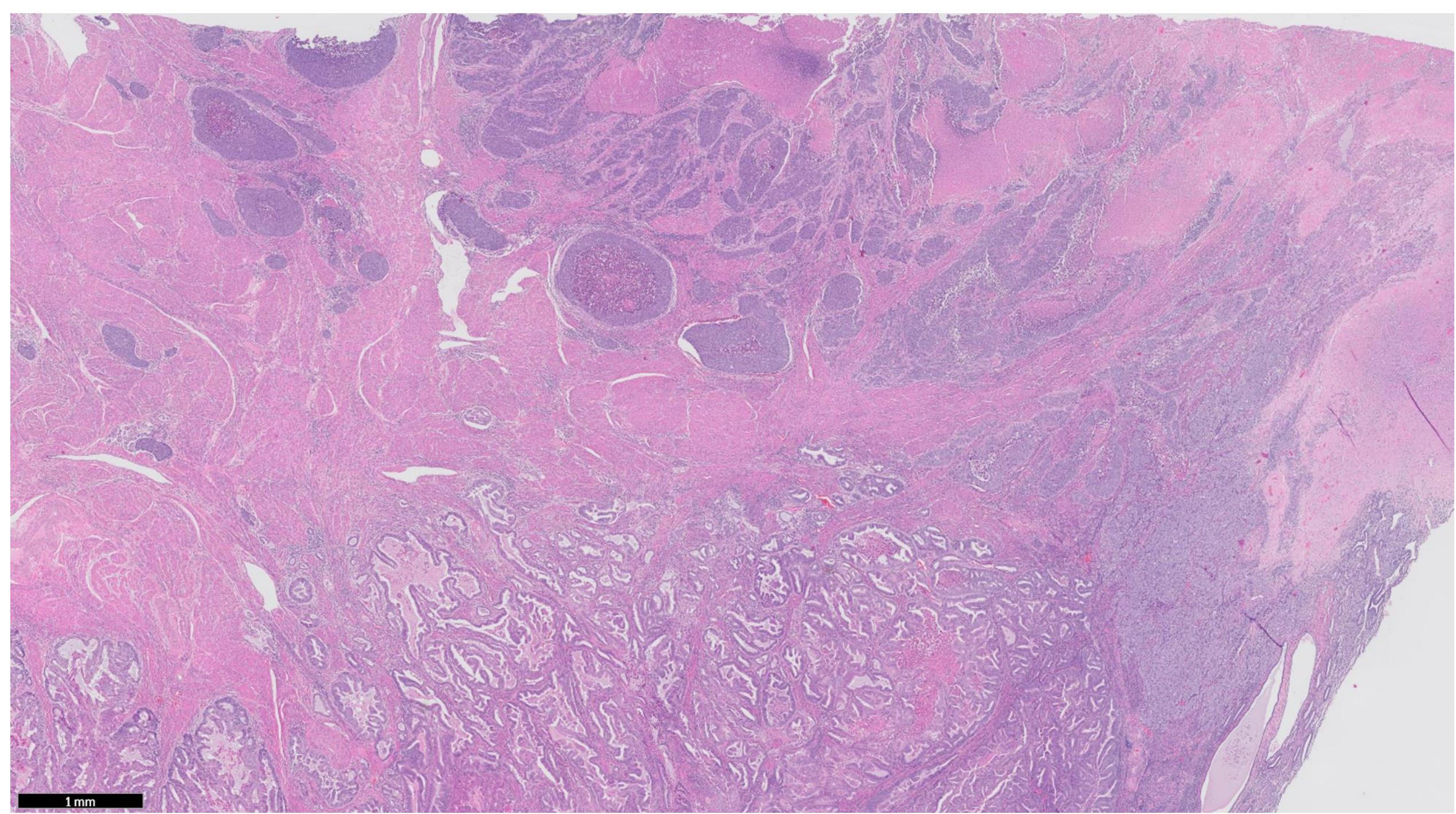

1 mm

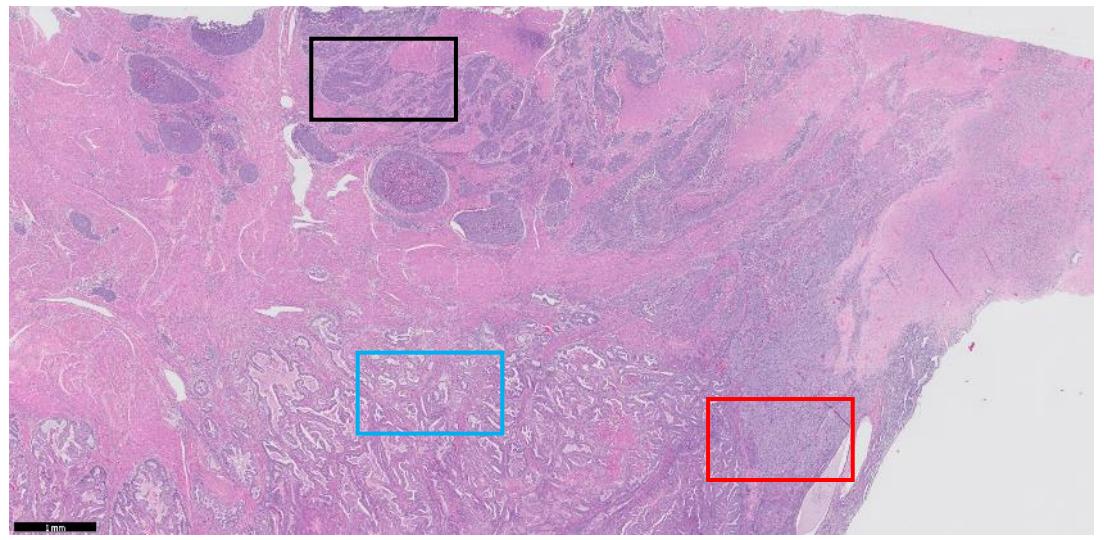

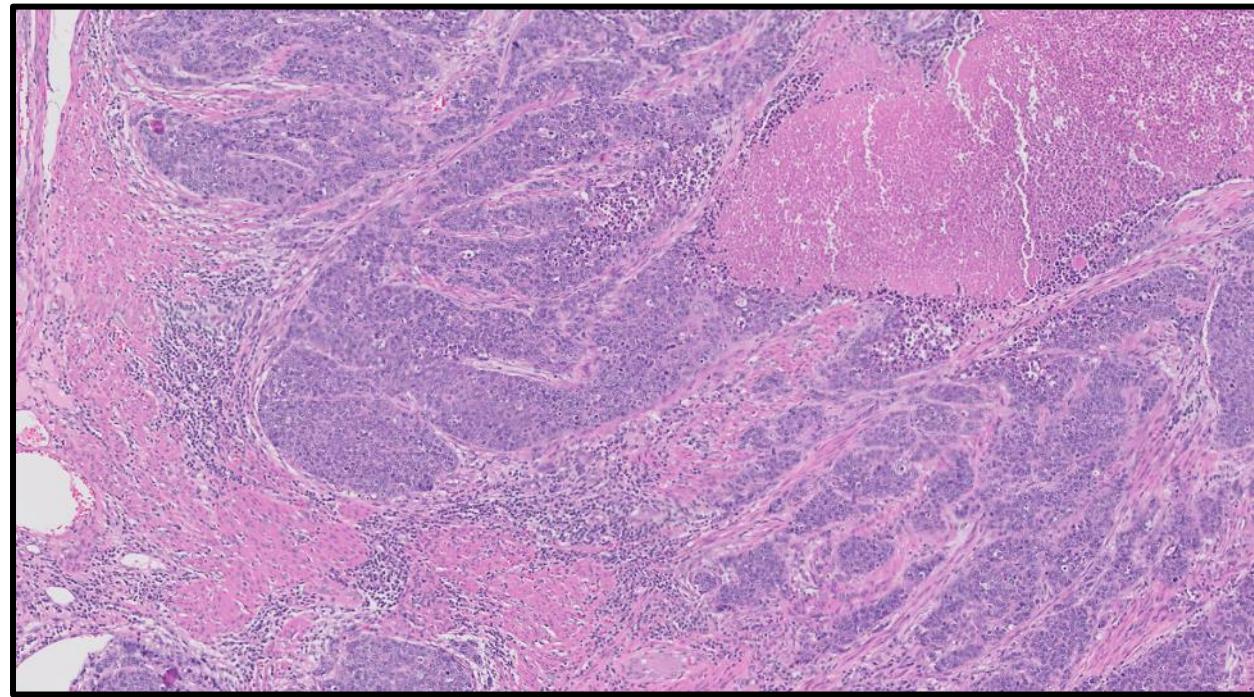

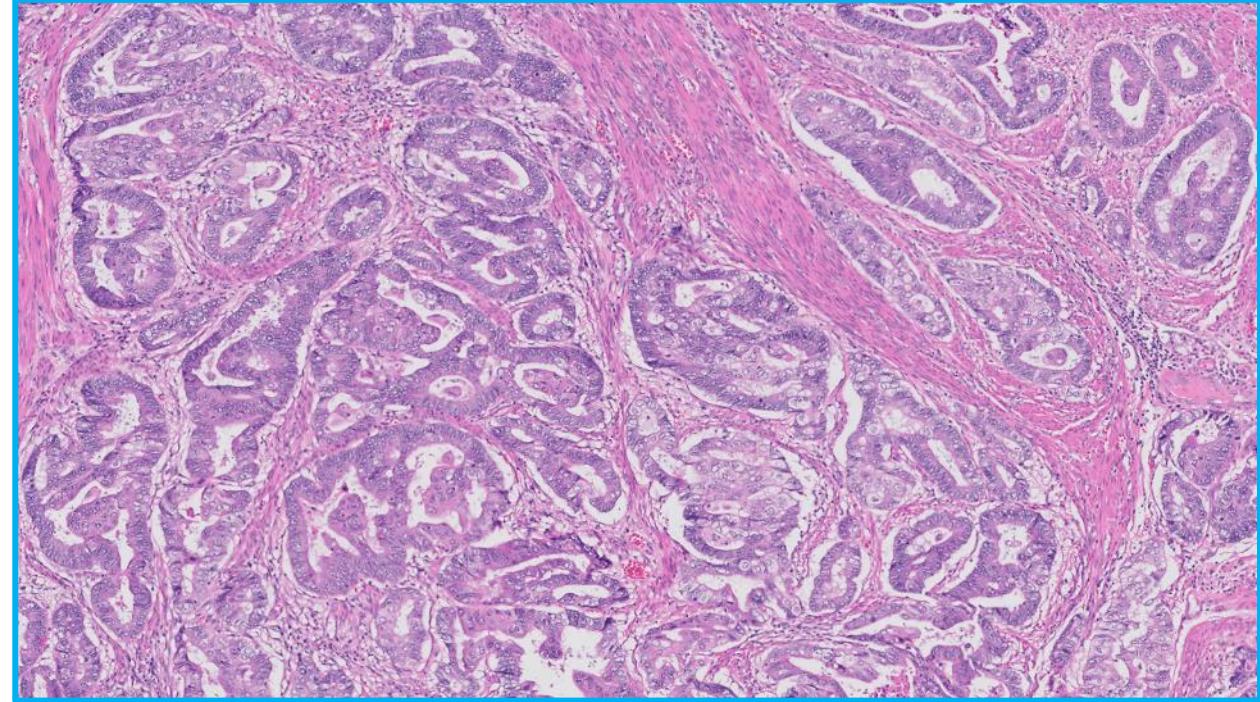

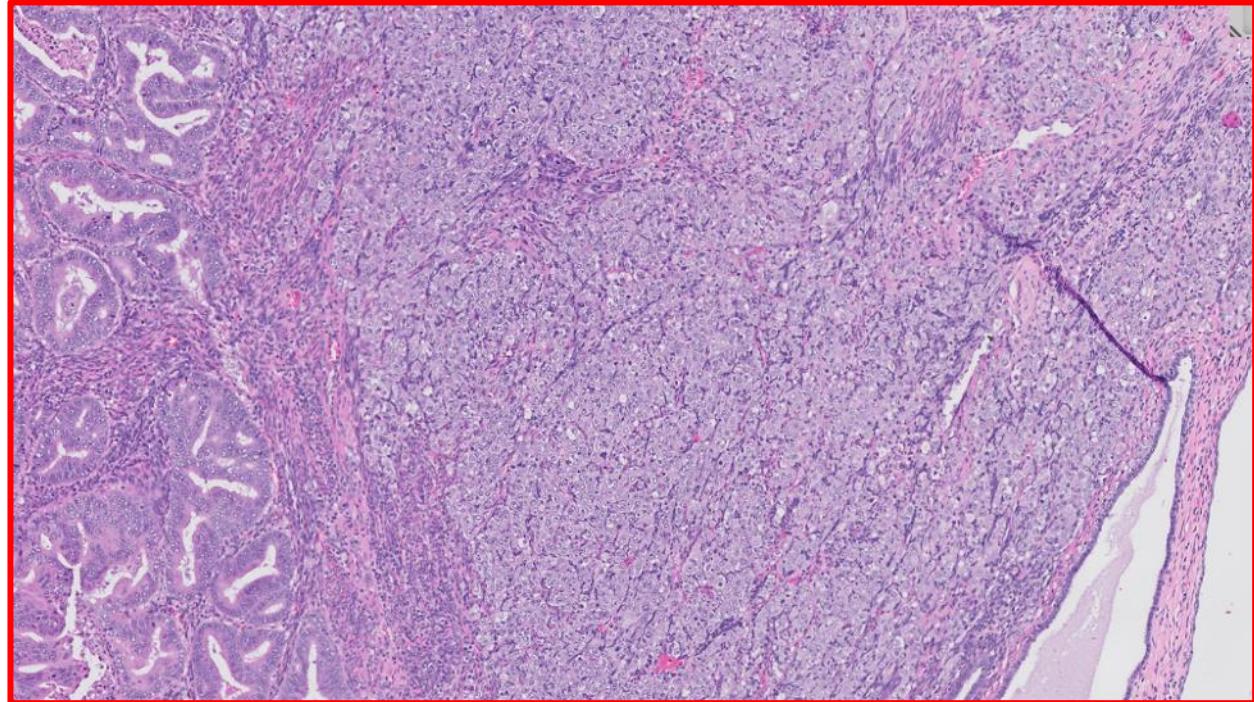

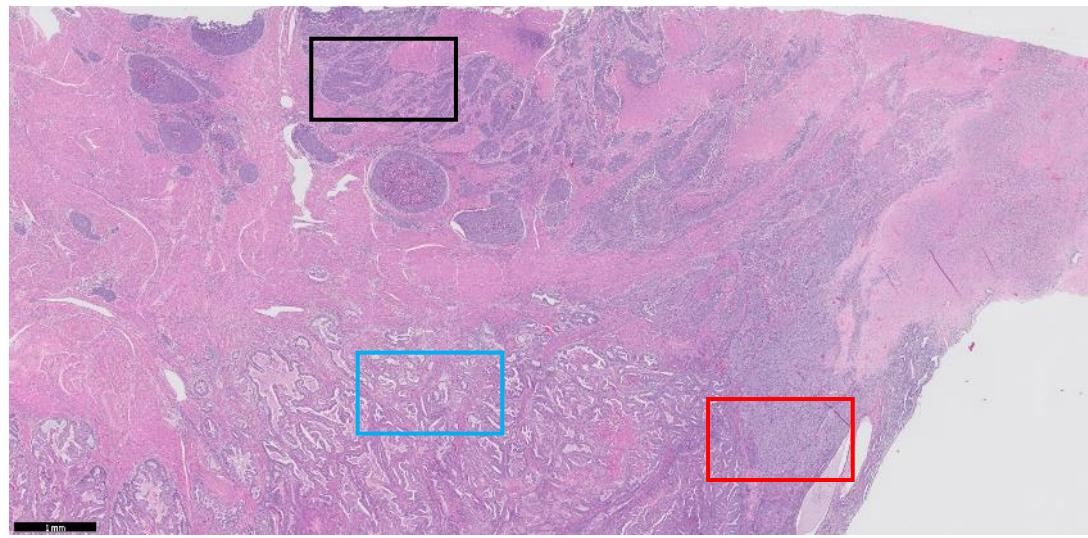

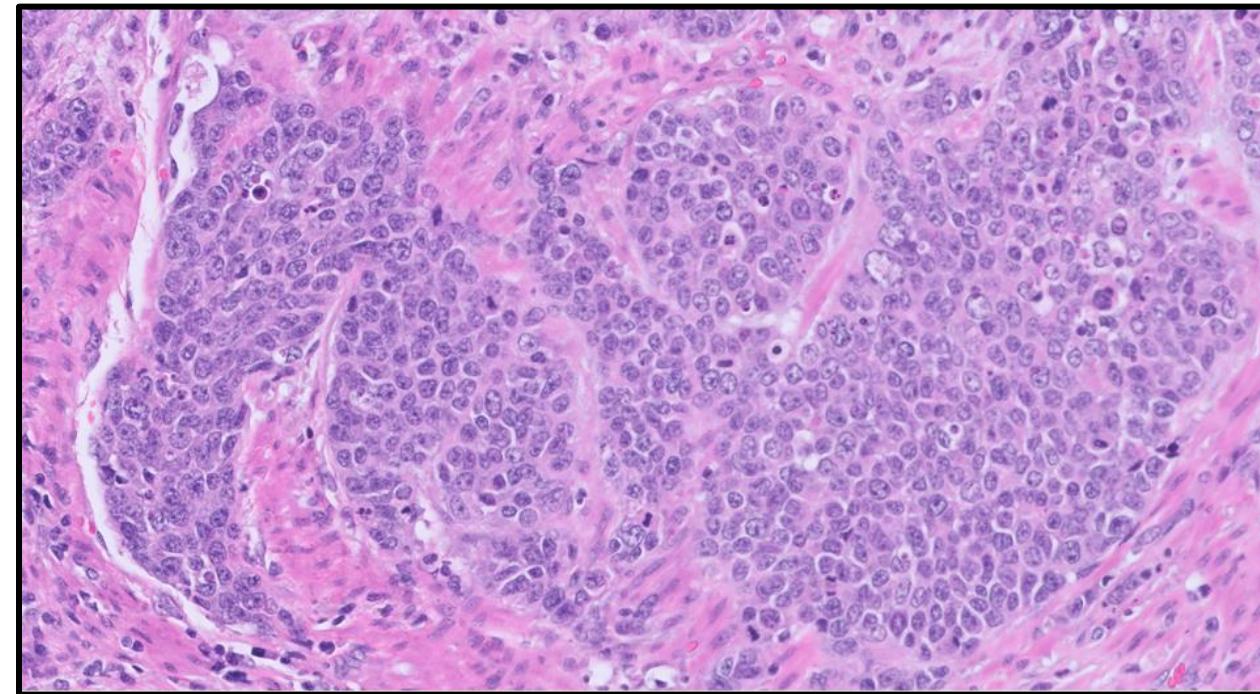

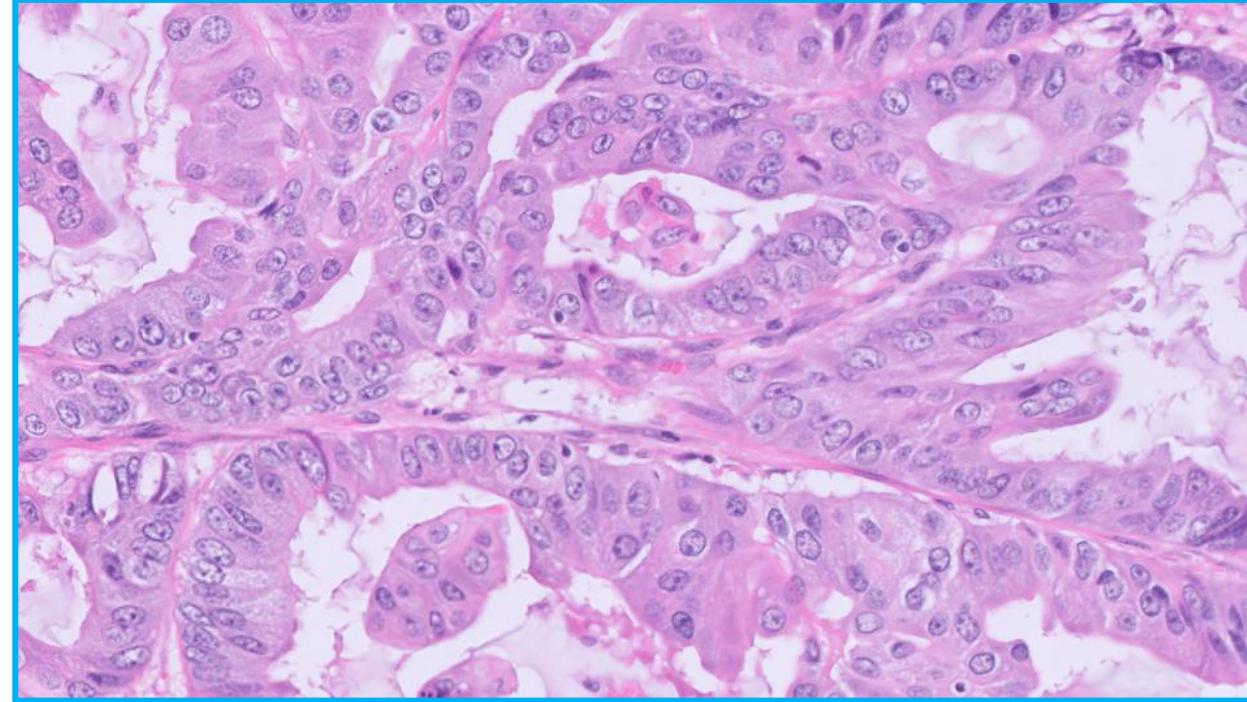

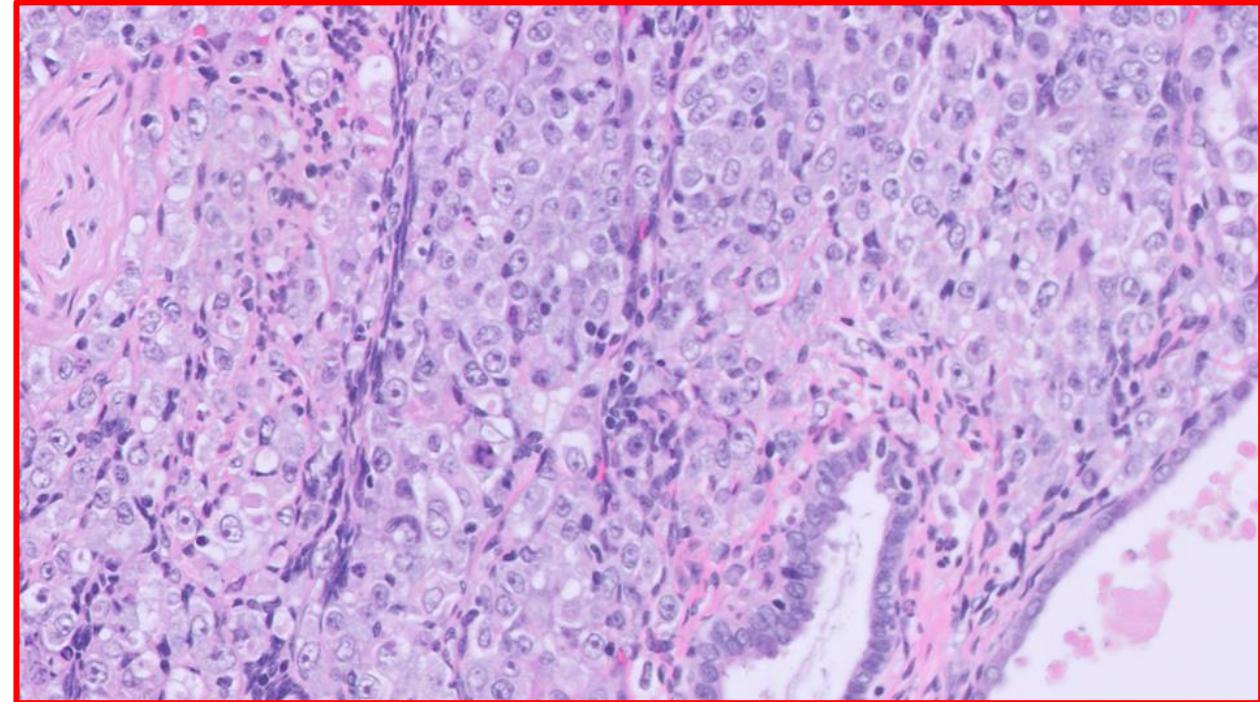

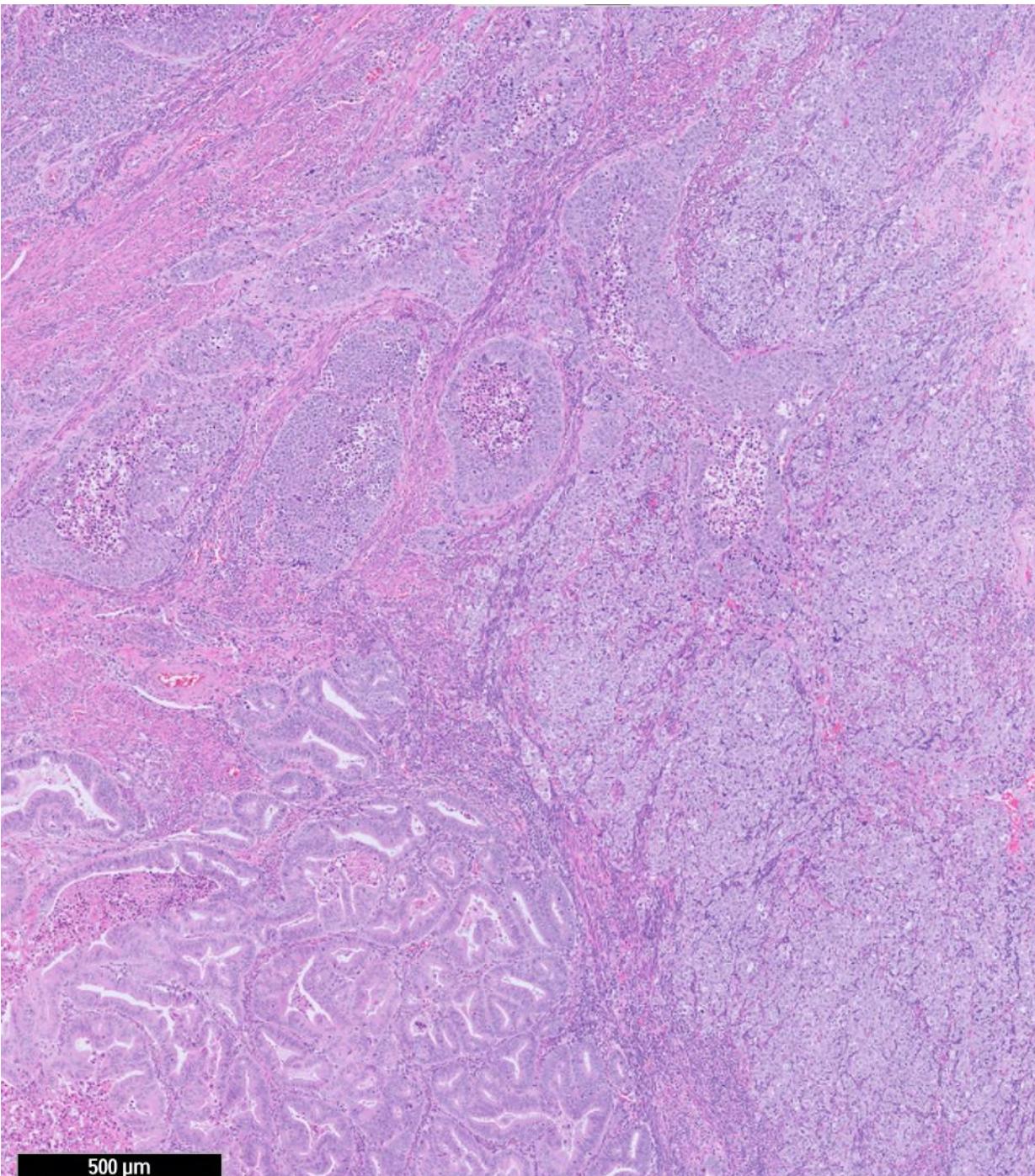

H&E

500 µm

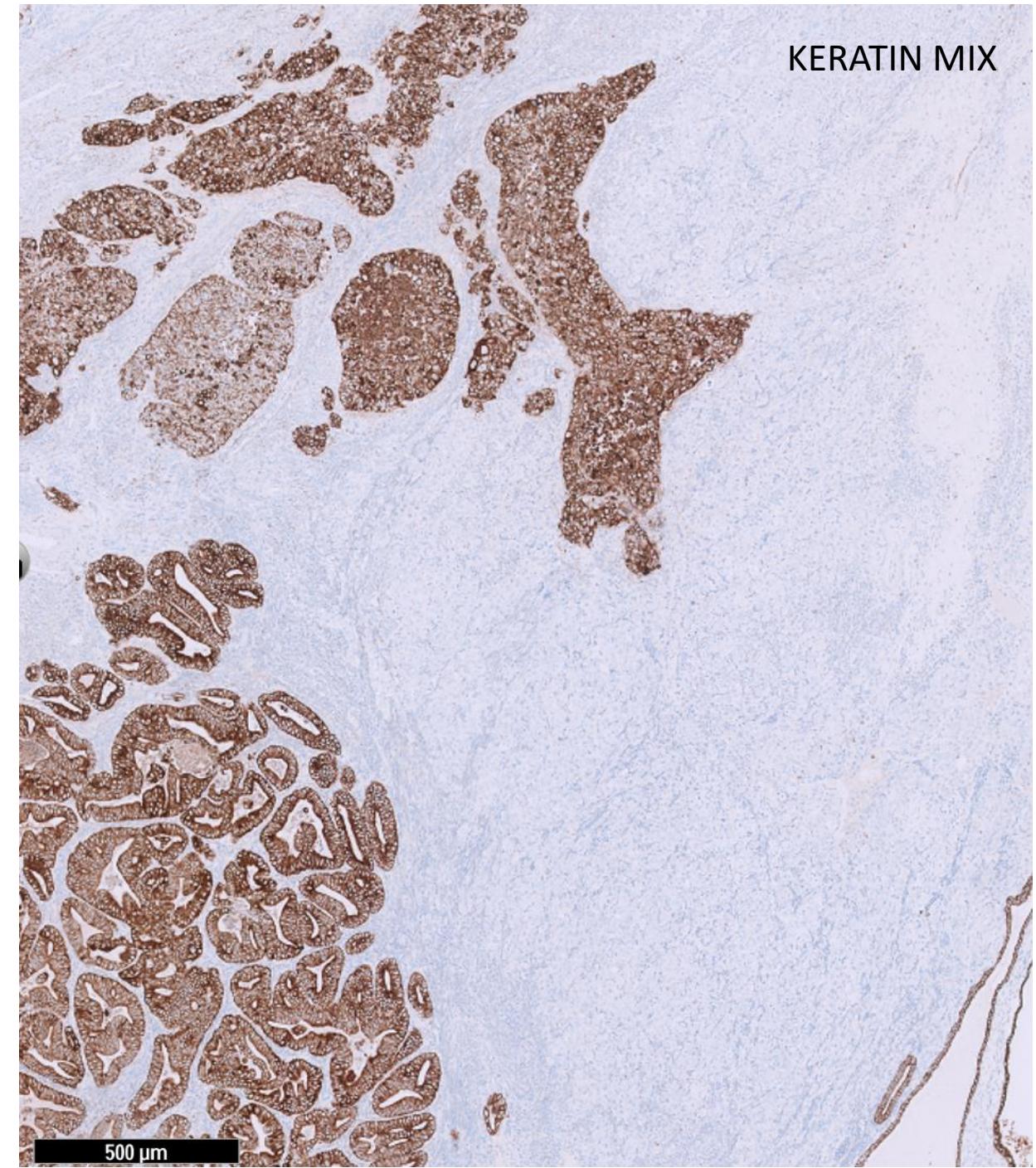

500 µm

PAX8



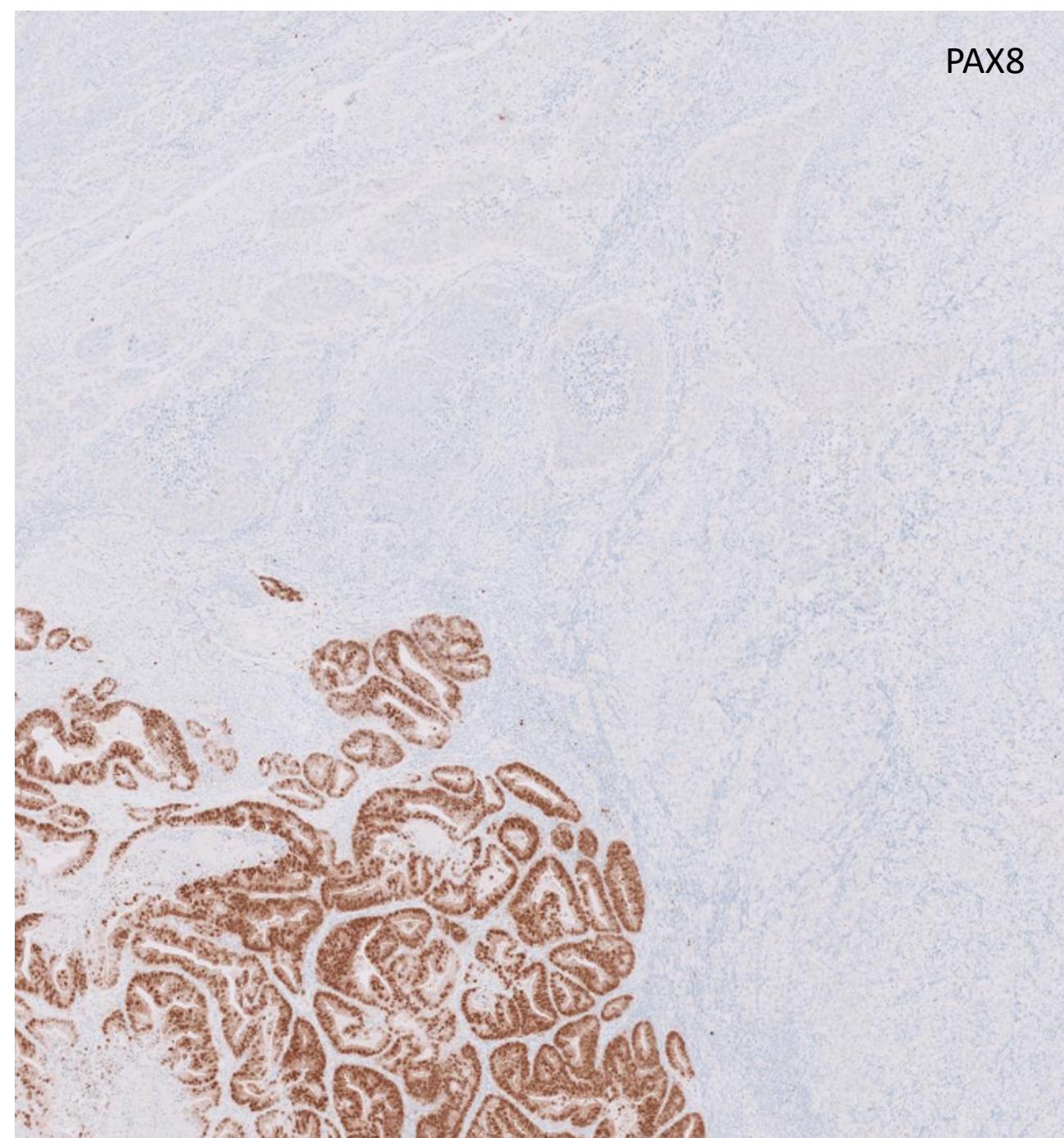

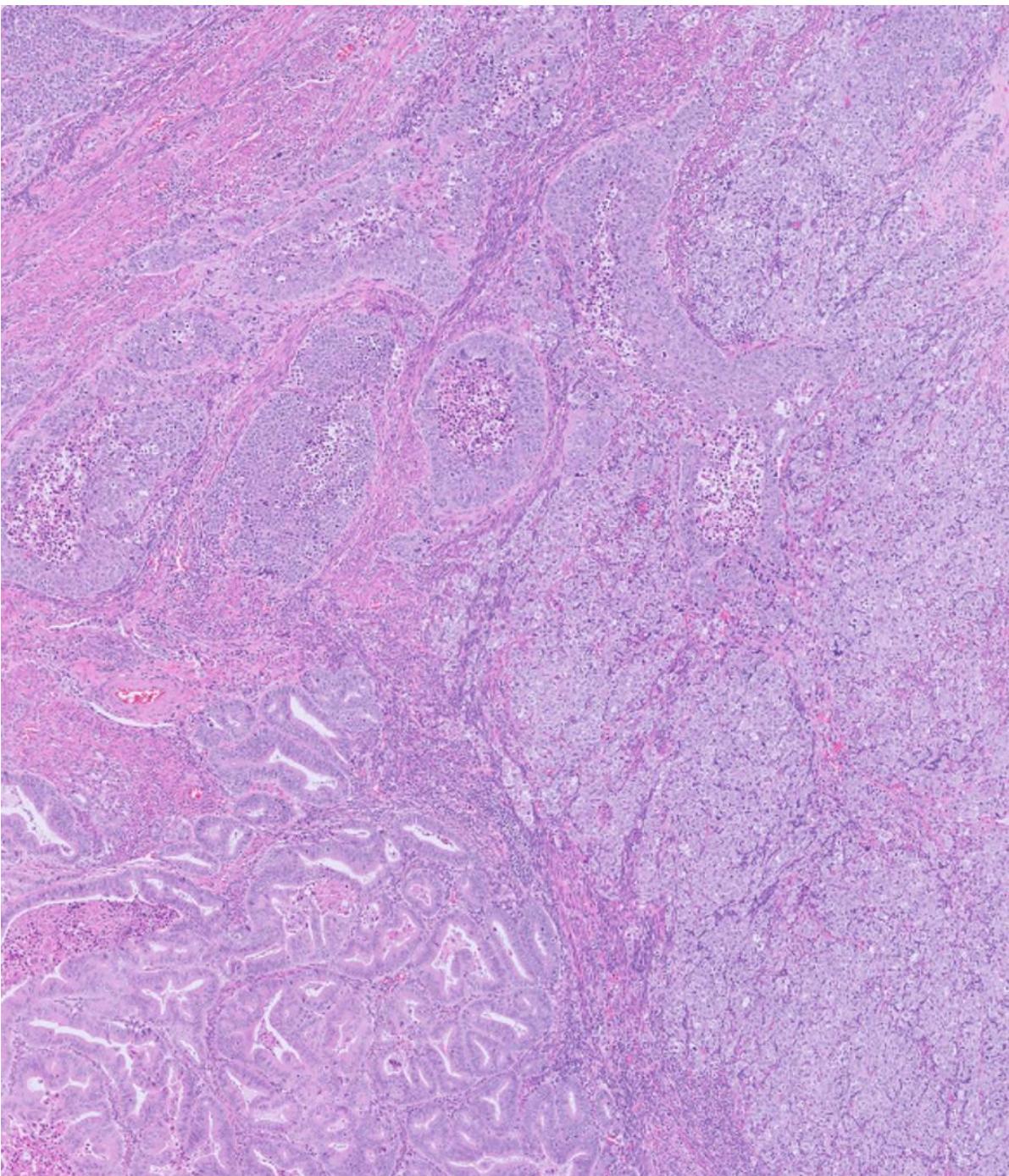

MLH1



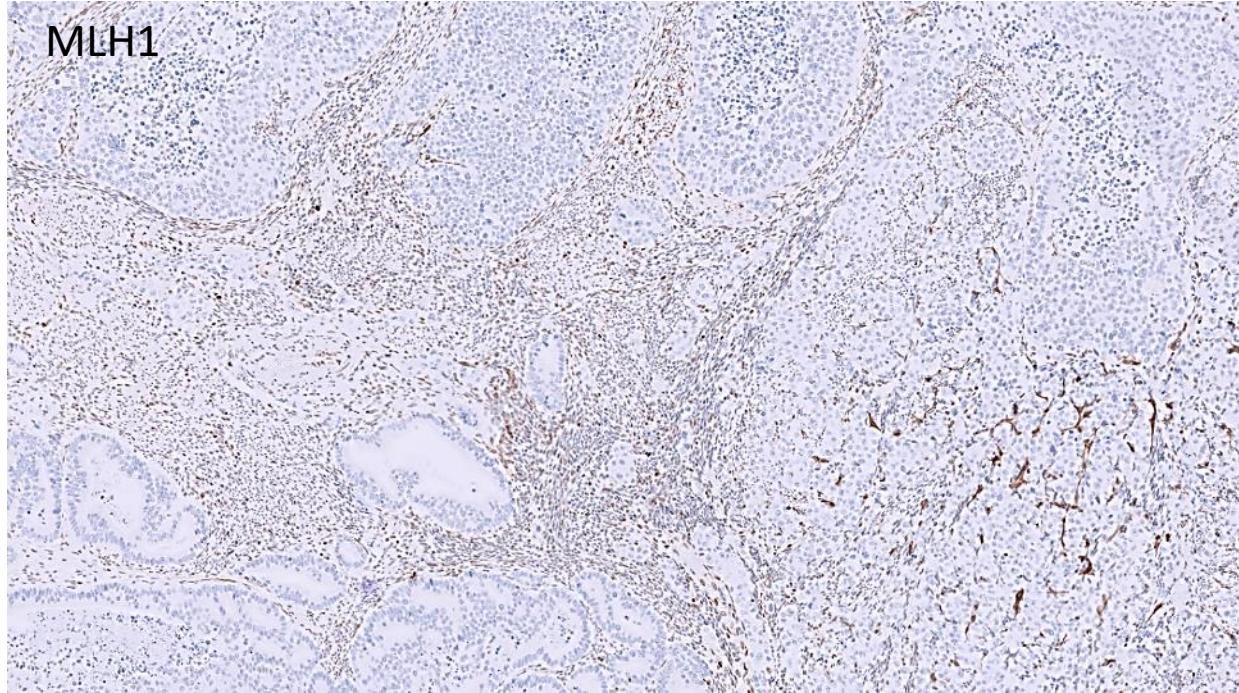

PMS2

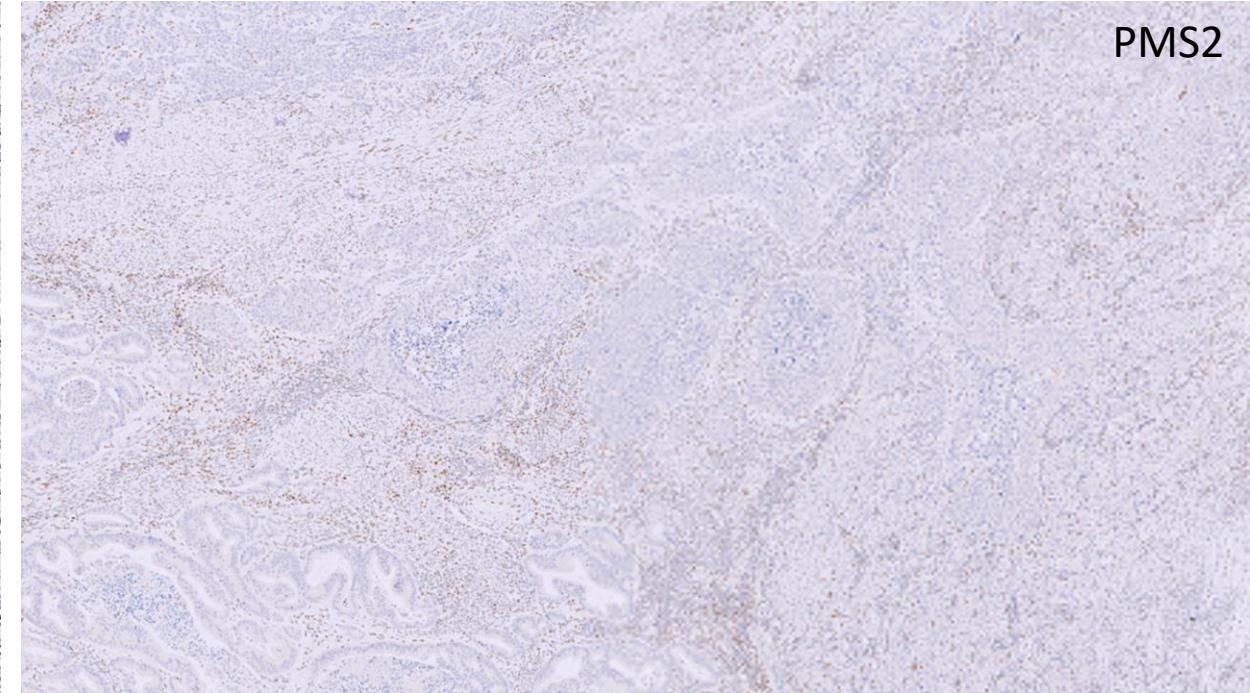

MSH2



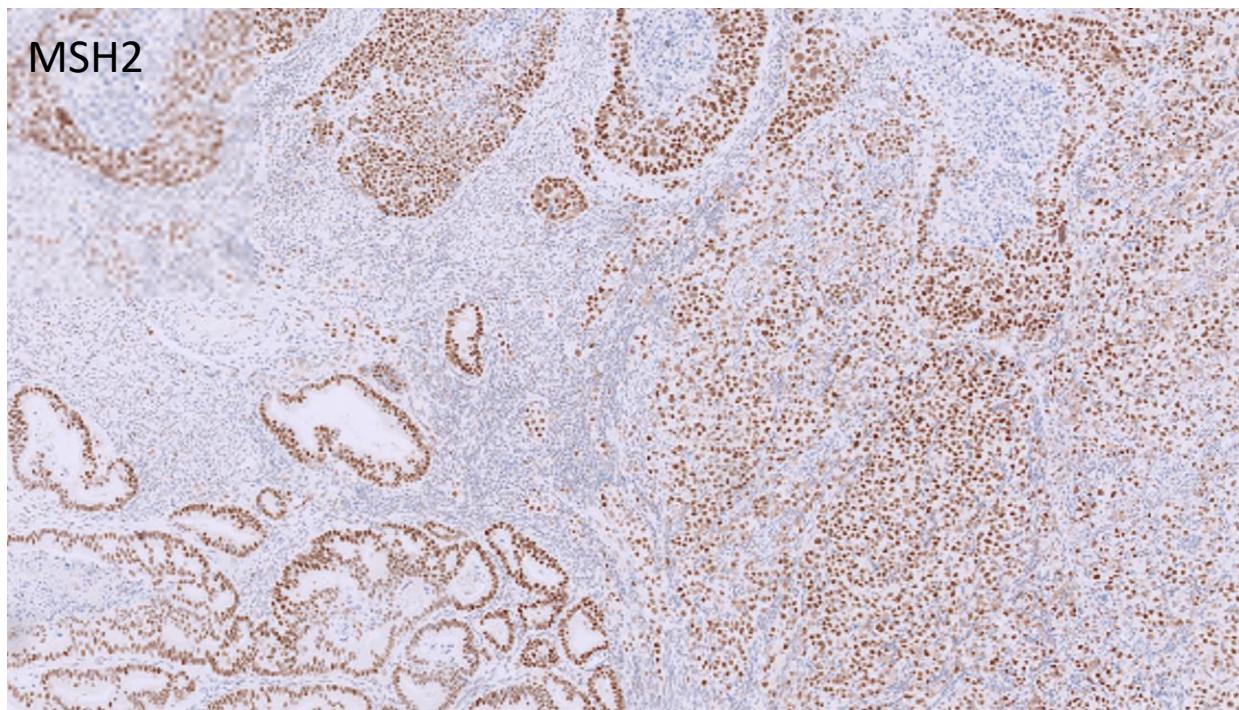

MSH6





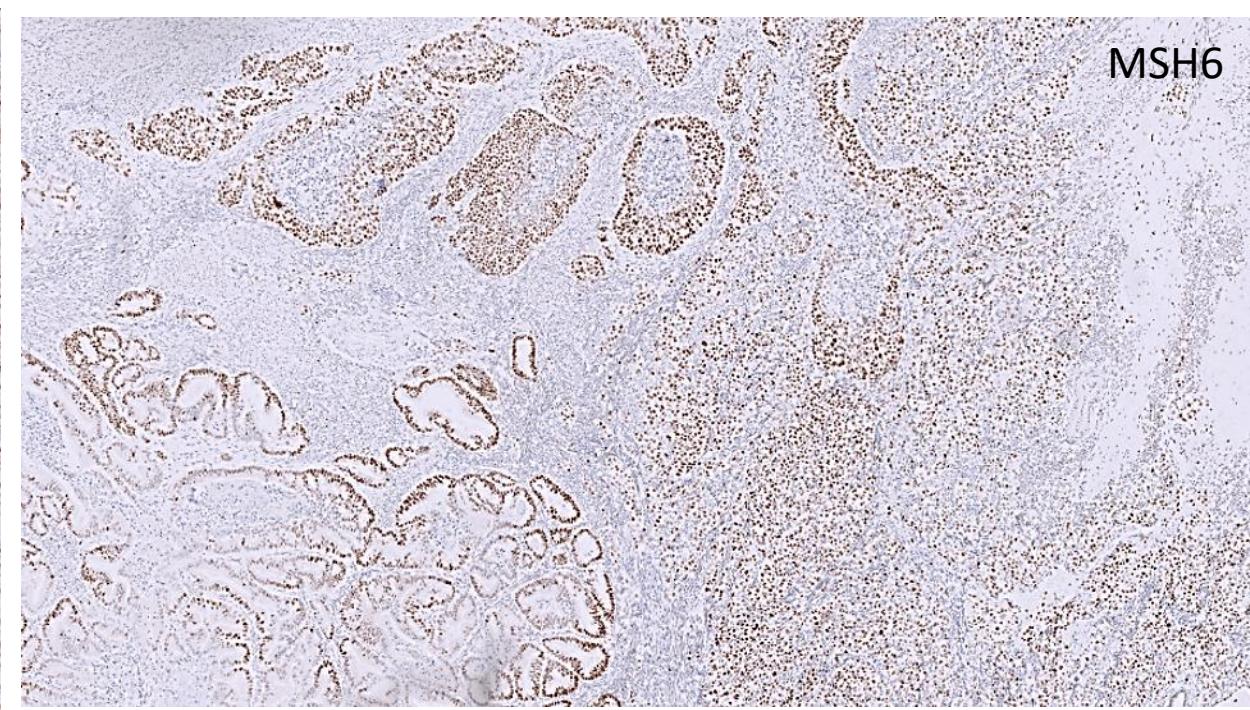

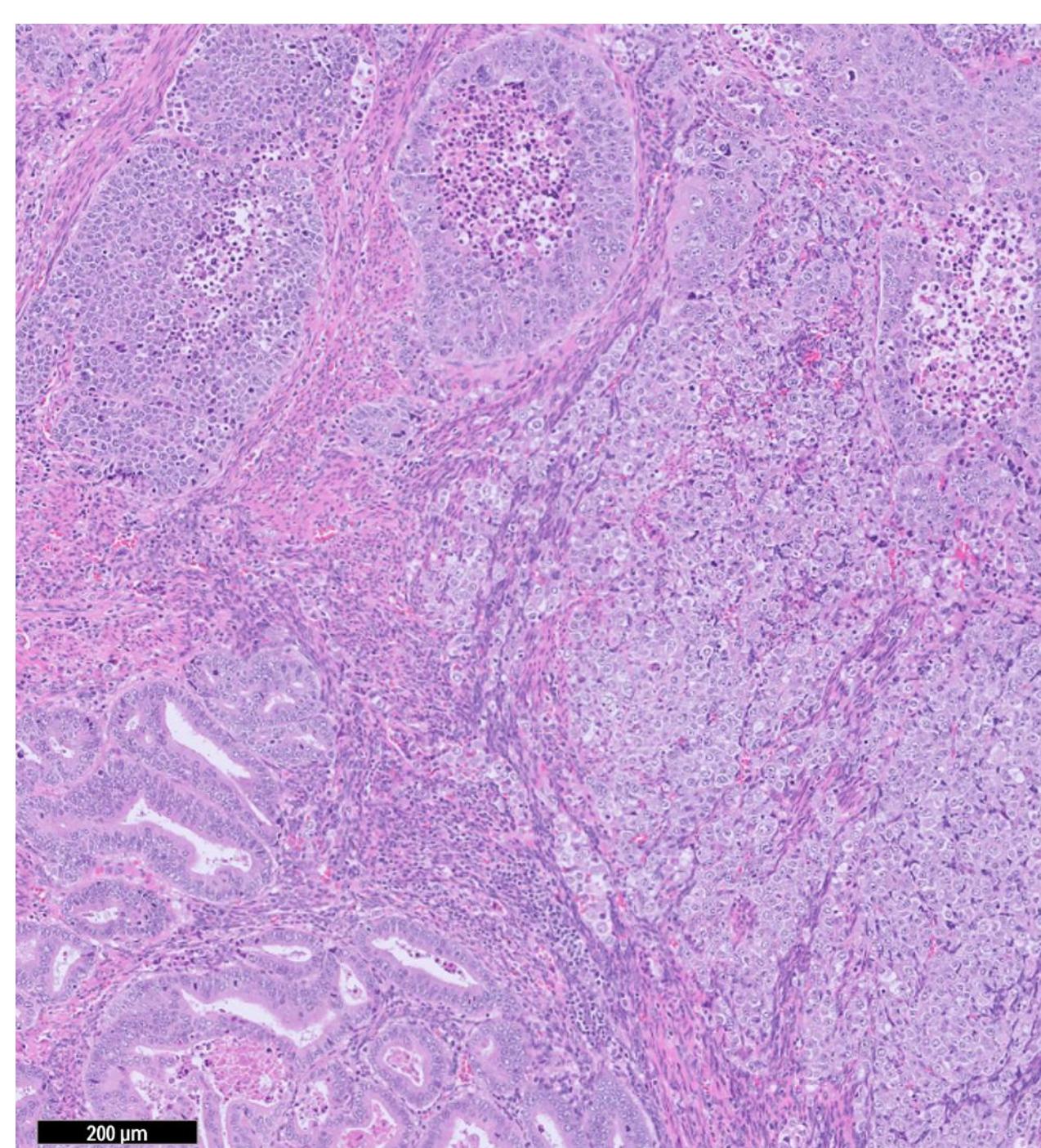

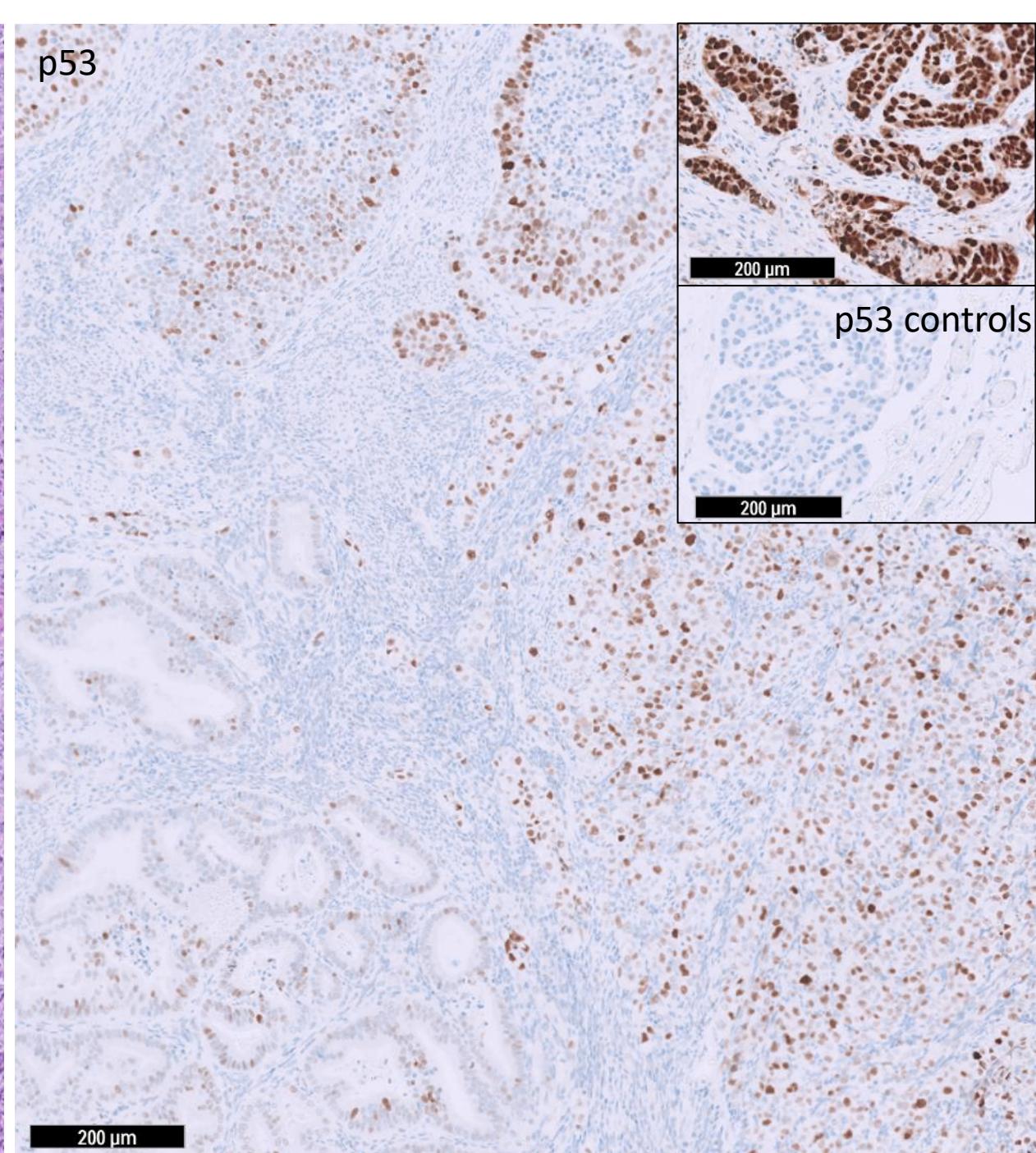

DIAGNOSIS?

23-1005

Cindy Wang; Stanford

50 yo M with small bowel mass

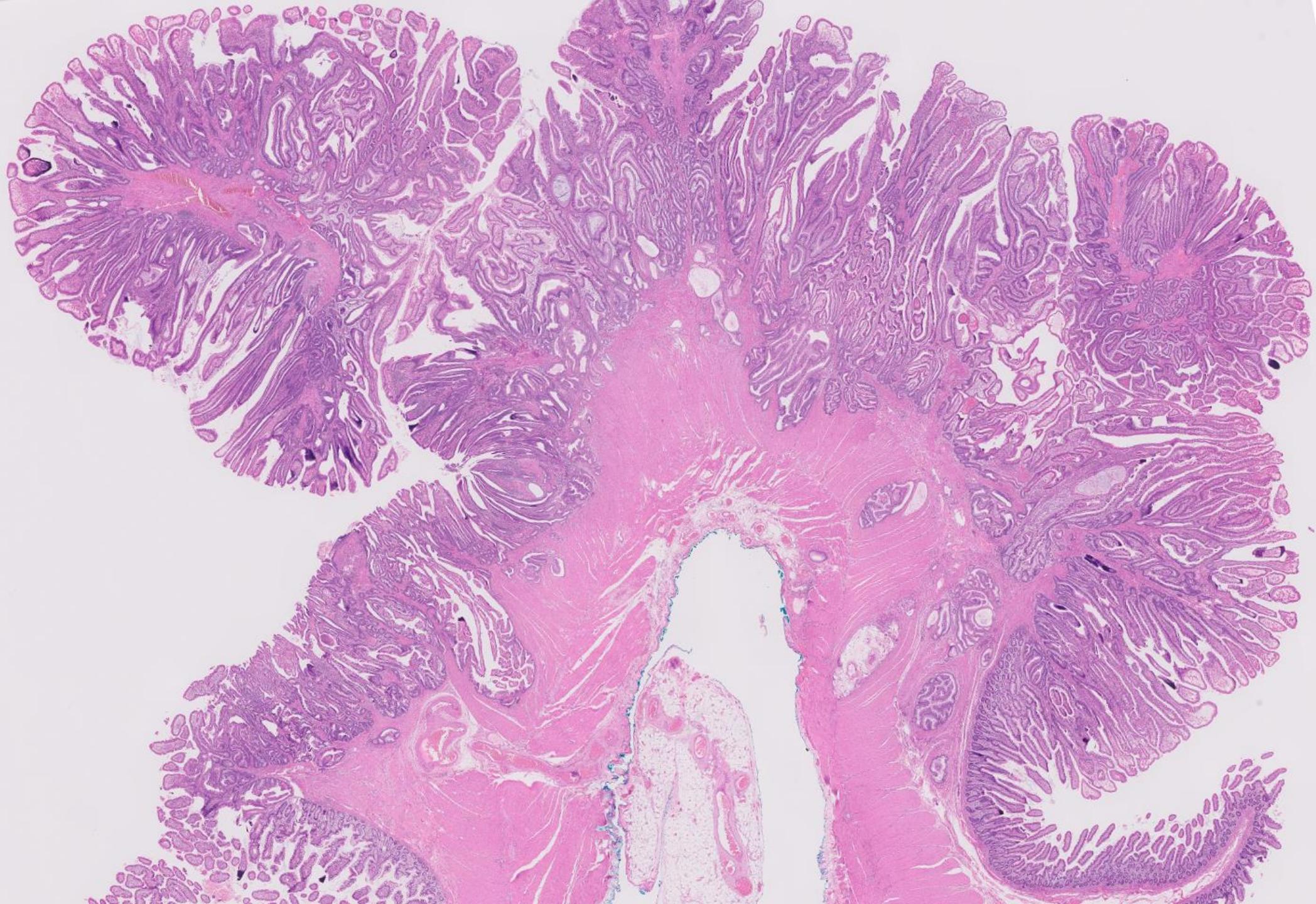

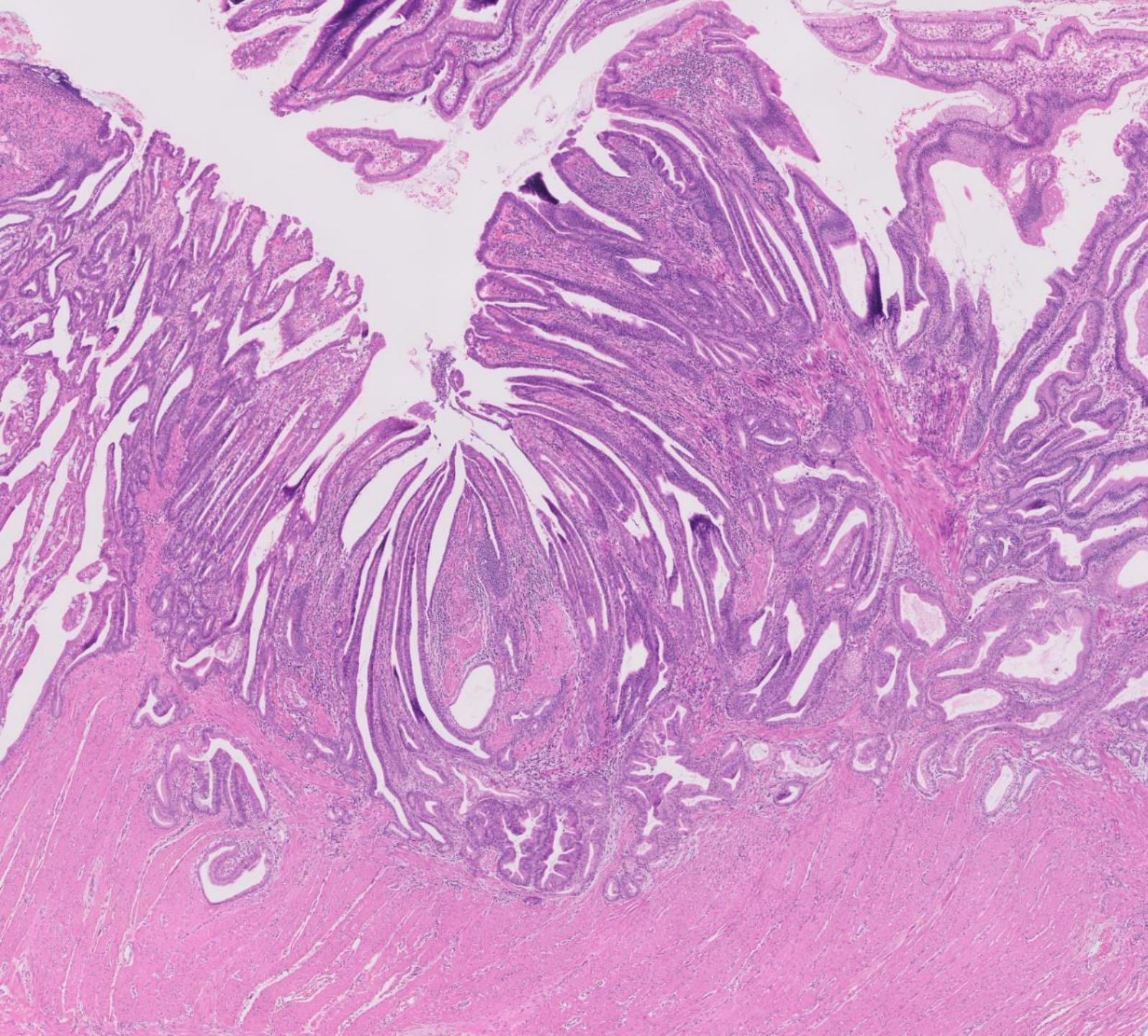

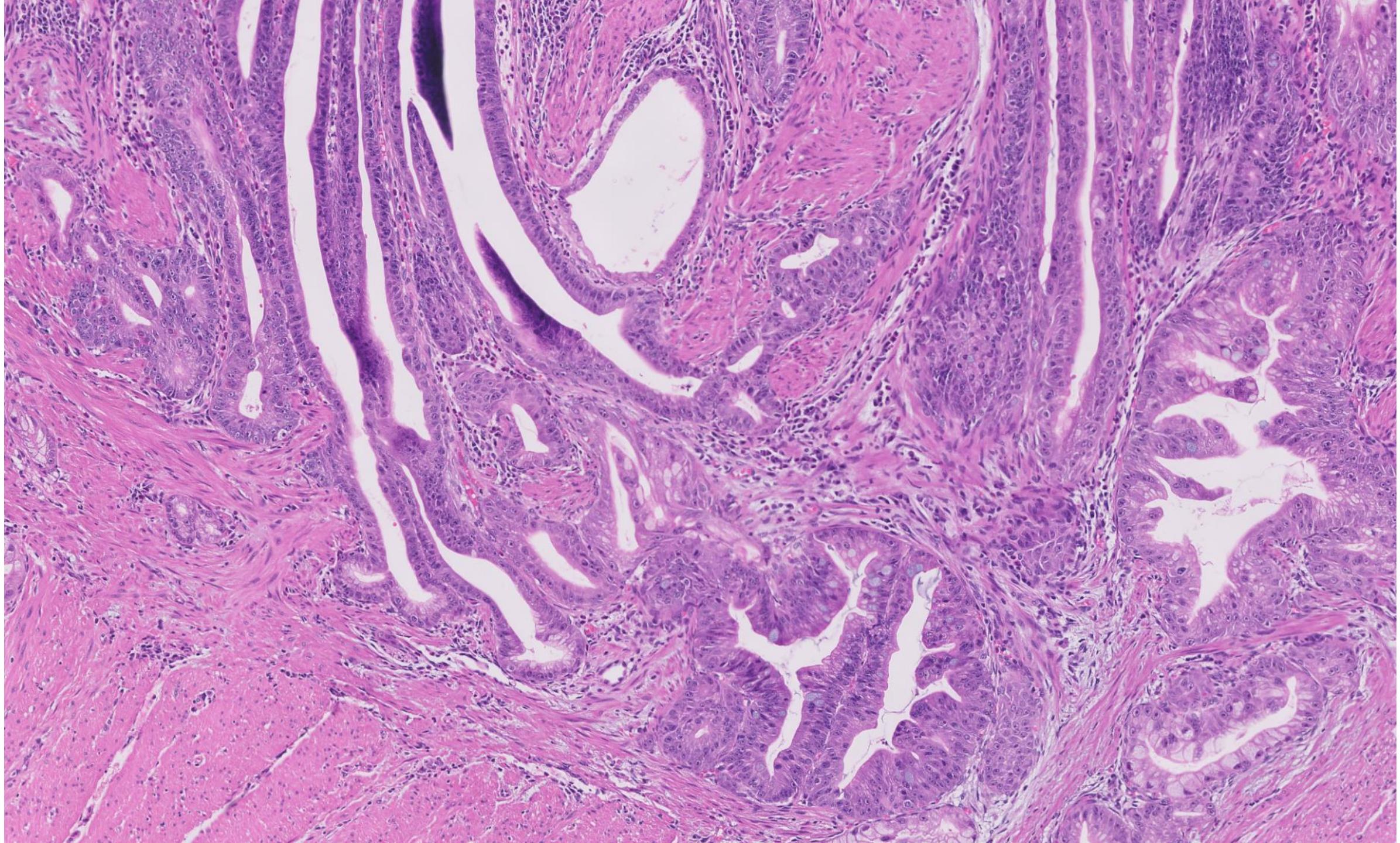

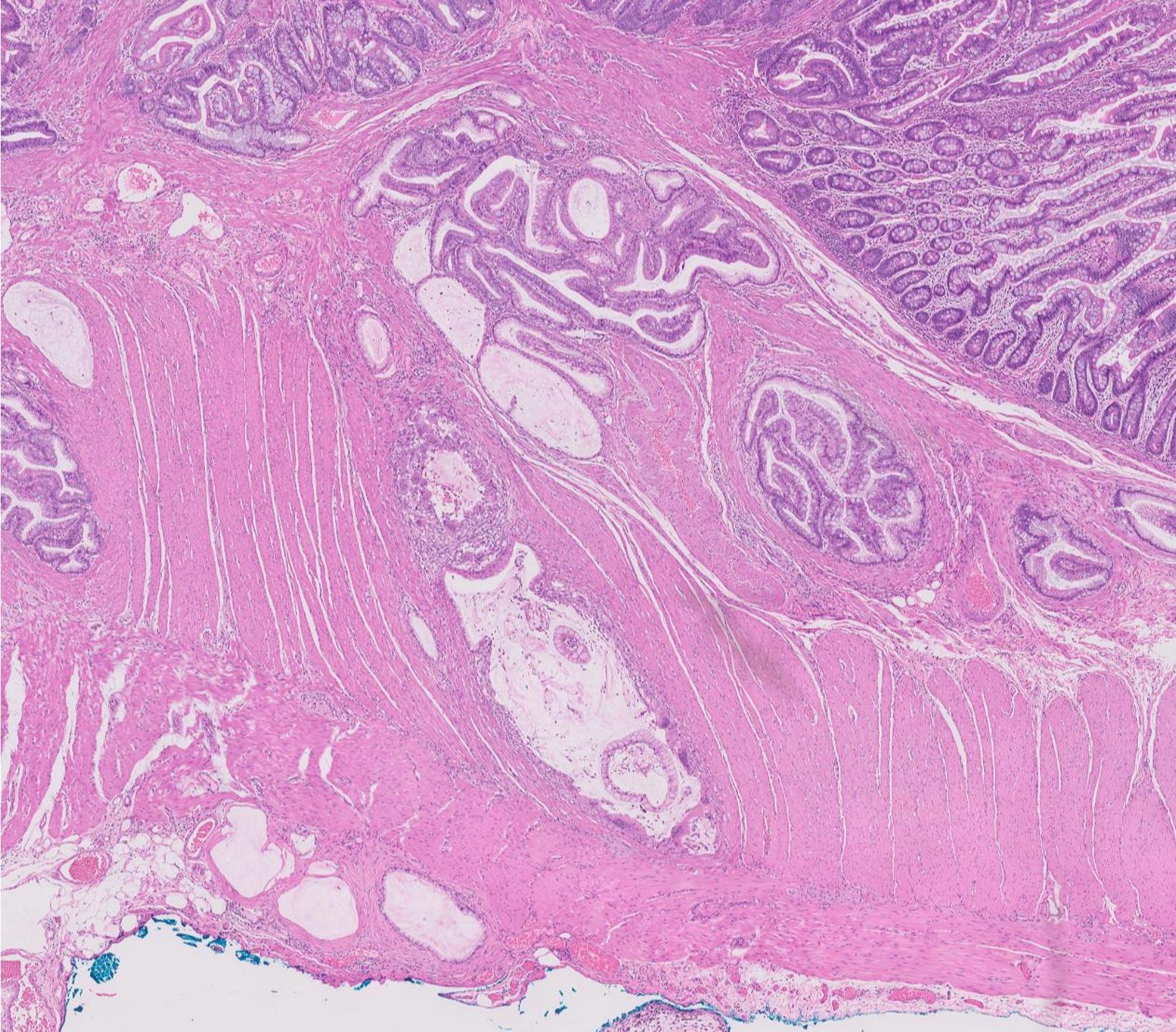

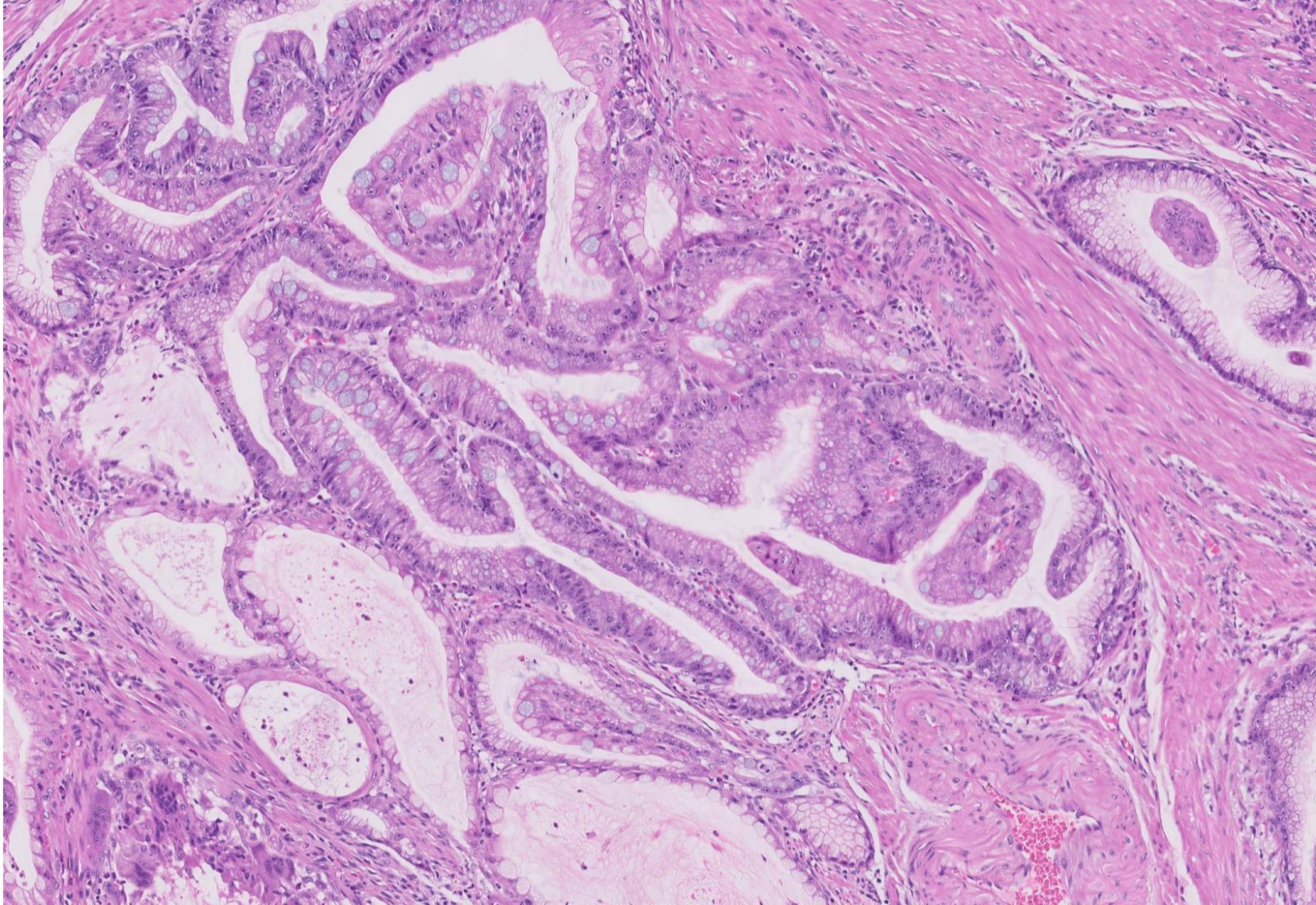

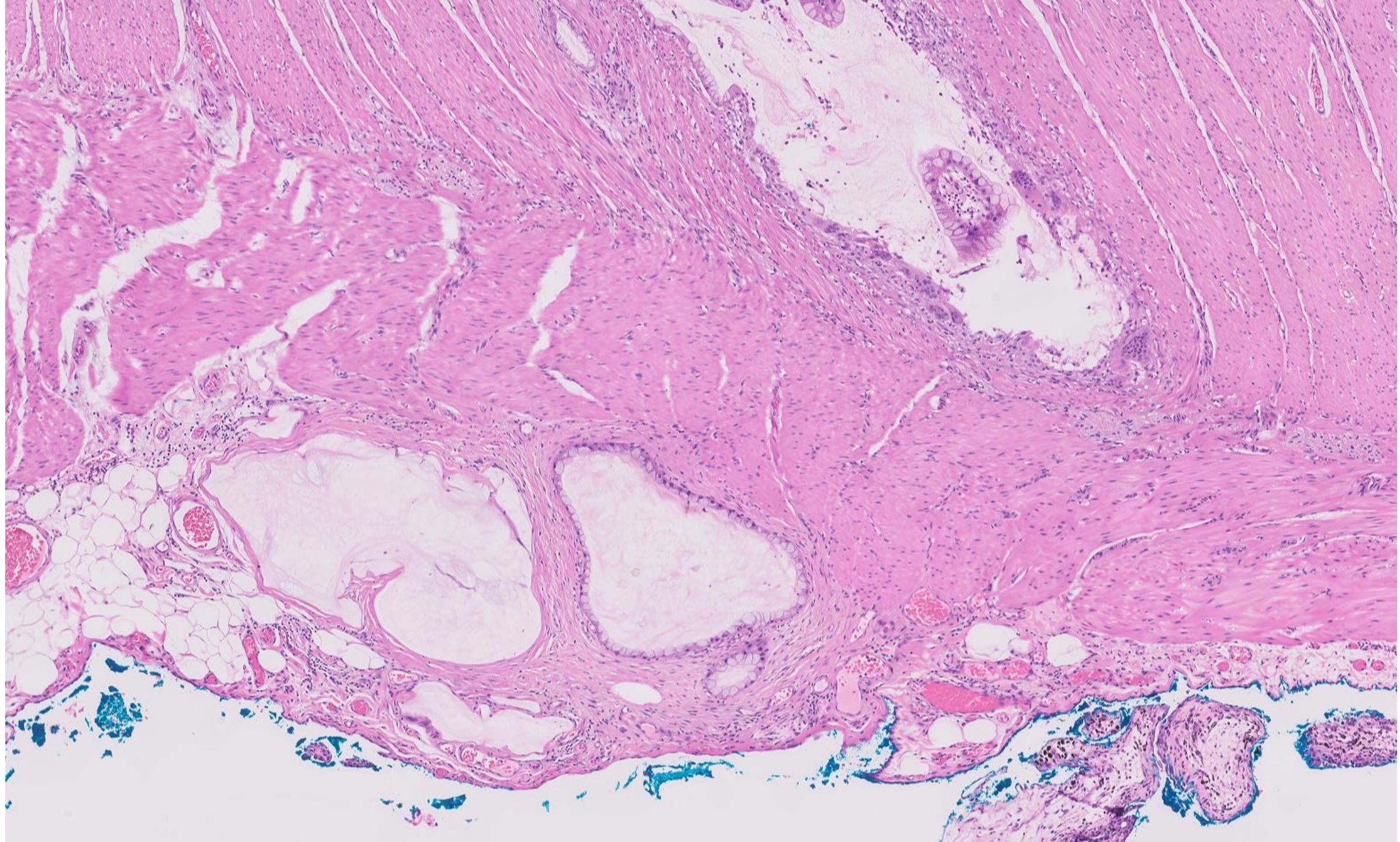

DIAGNOSIS?

23-1006

Gregory Rumore; Kaiser Permanente

Late 50's female with rectal CA. Omental nodules discovered during surgery.

Rectum

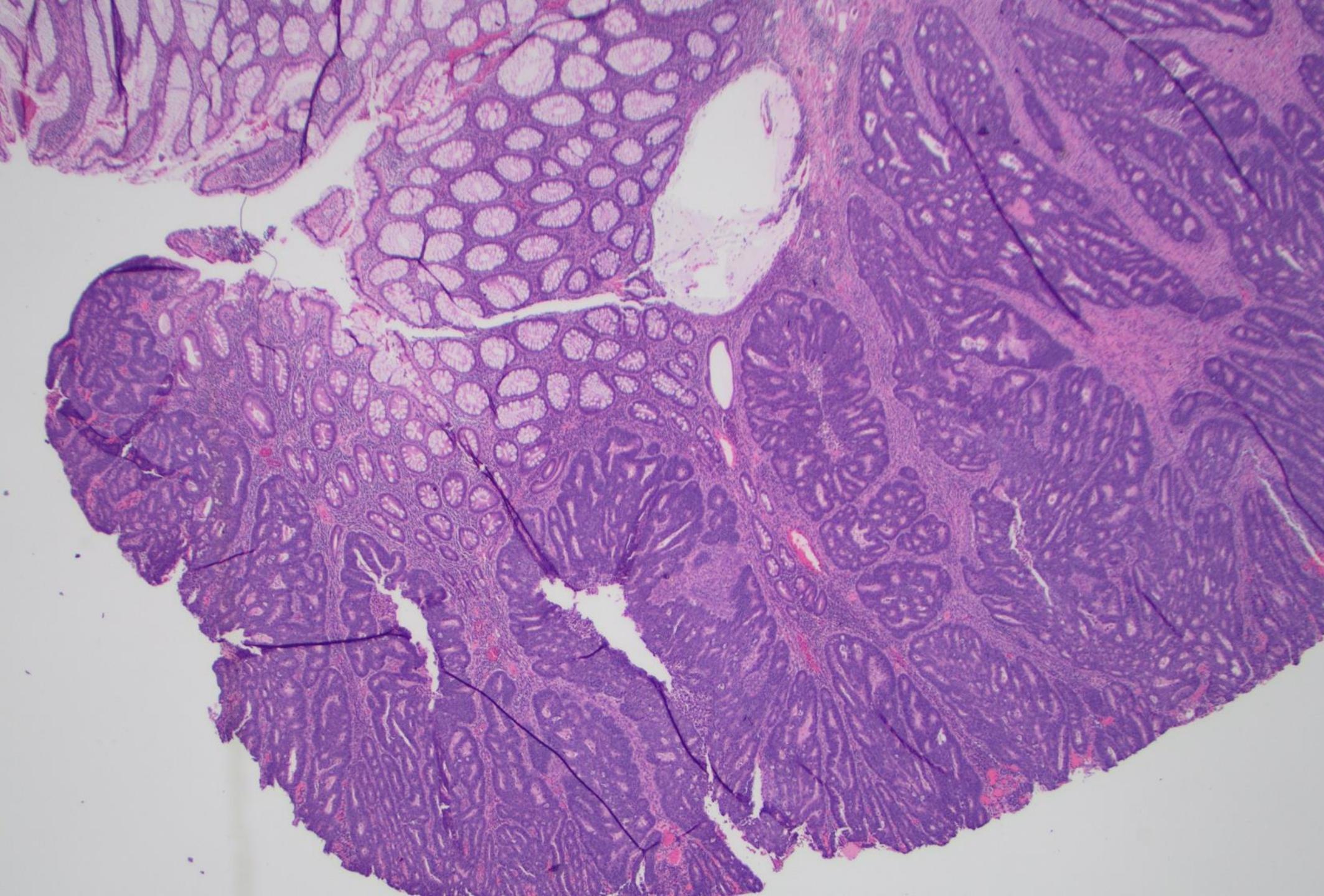

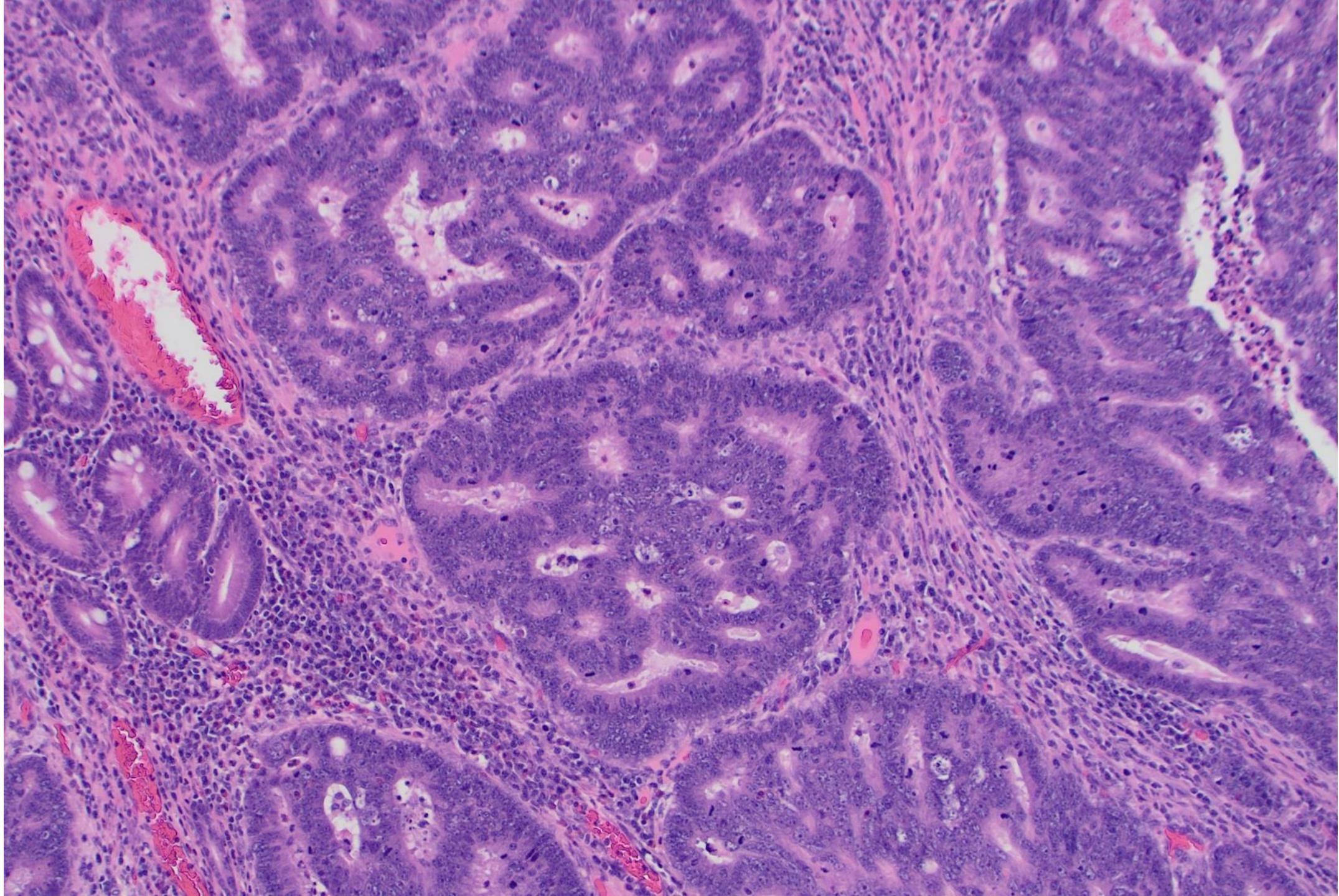

Omentum









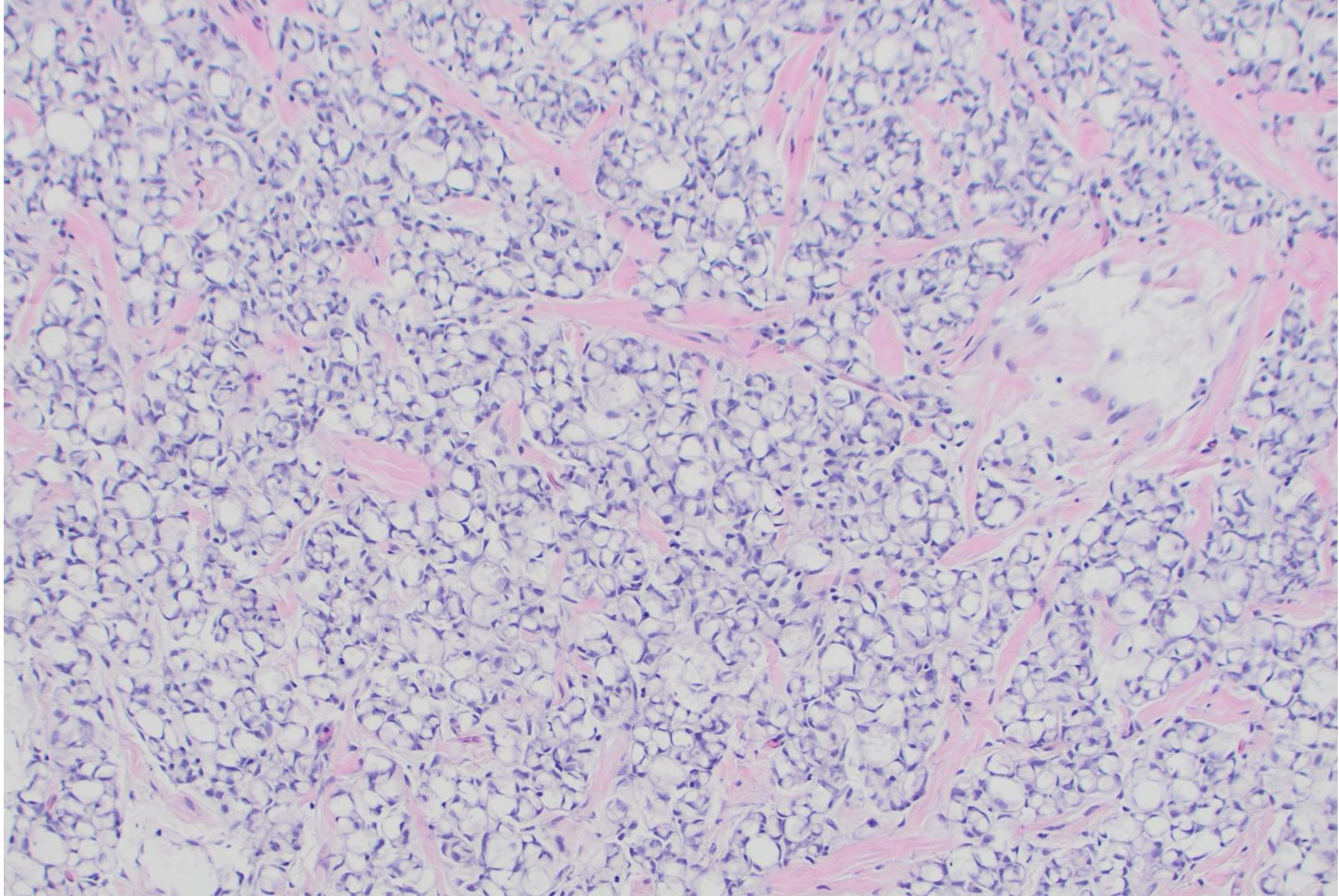

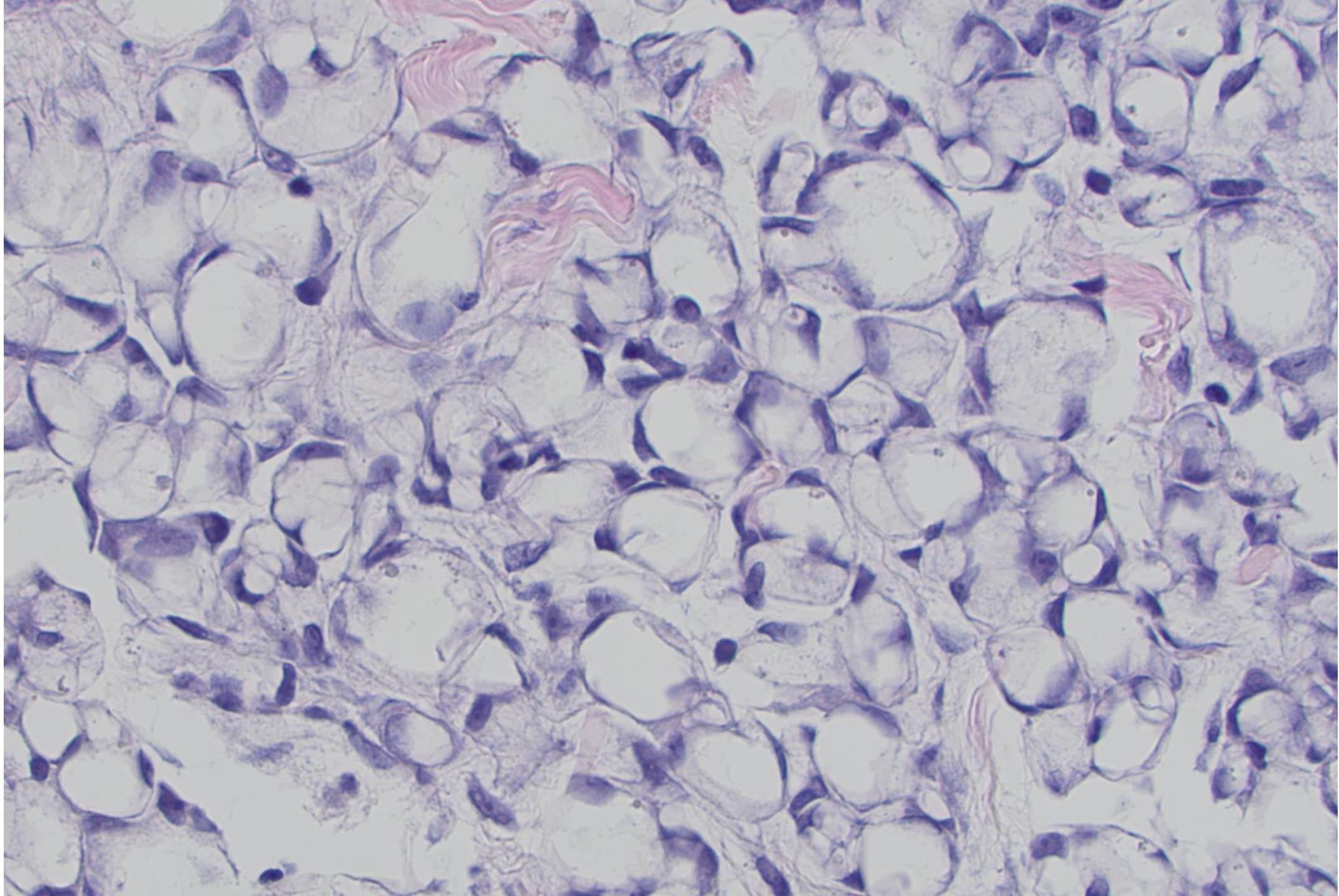

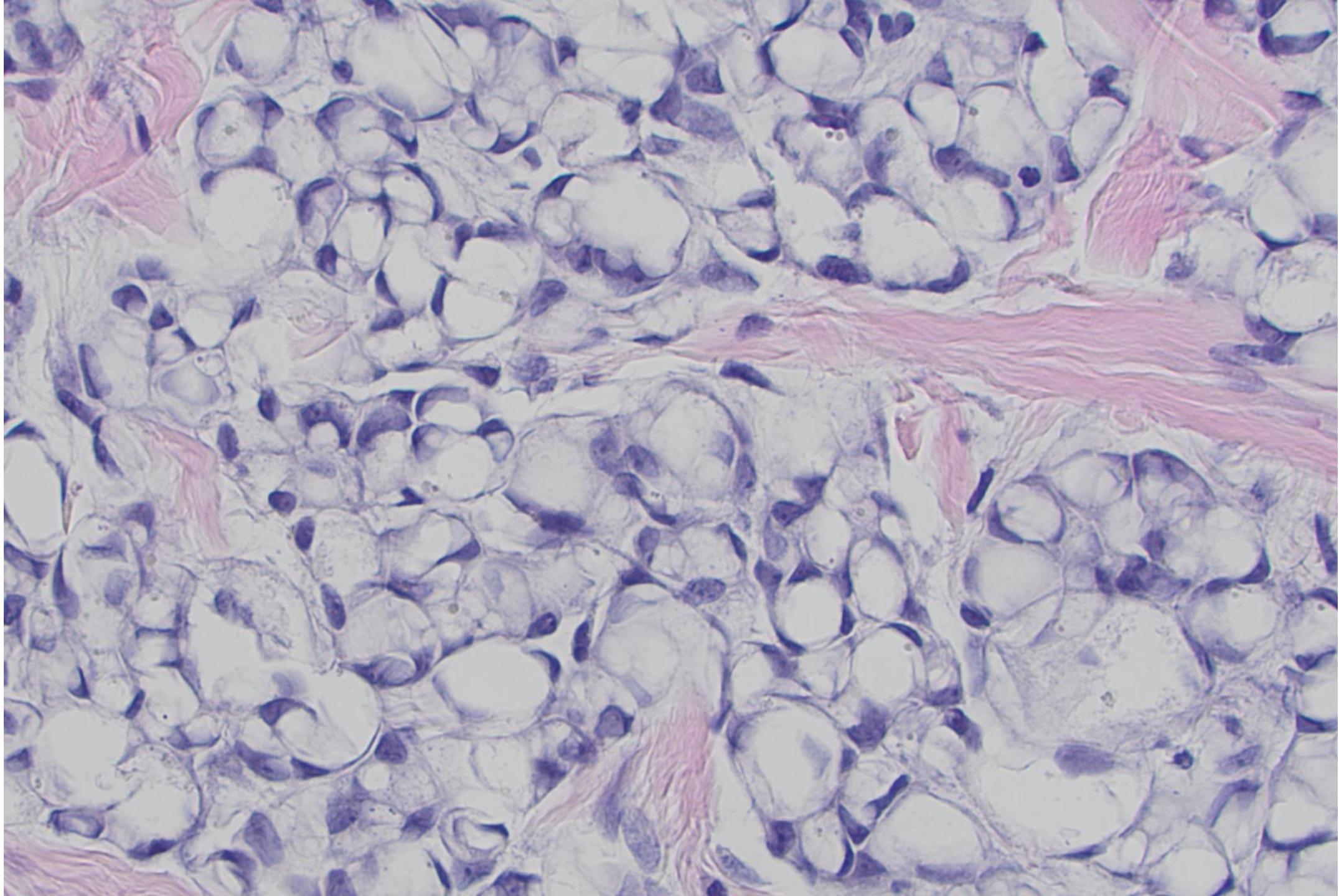

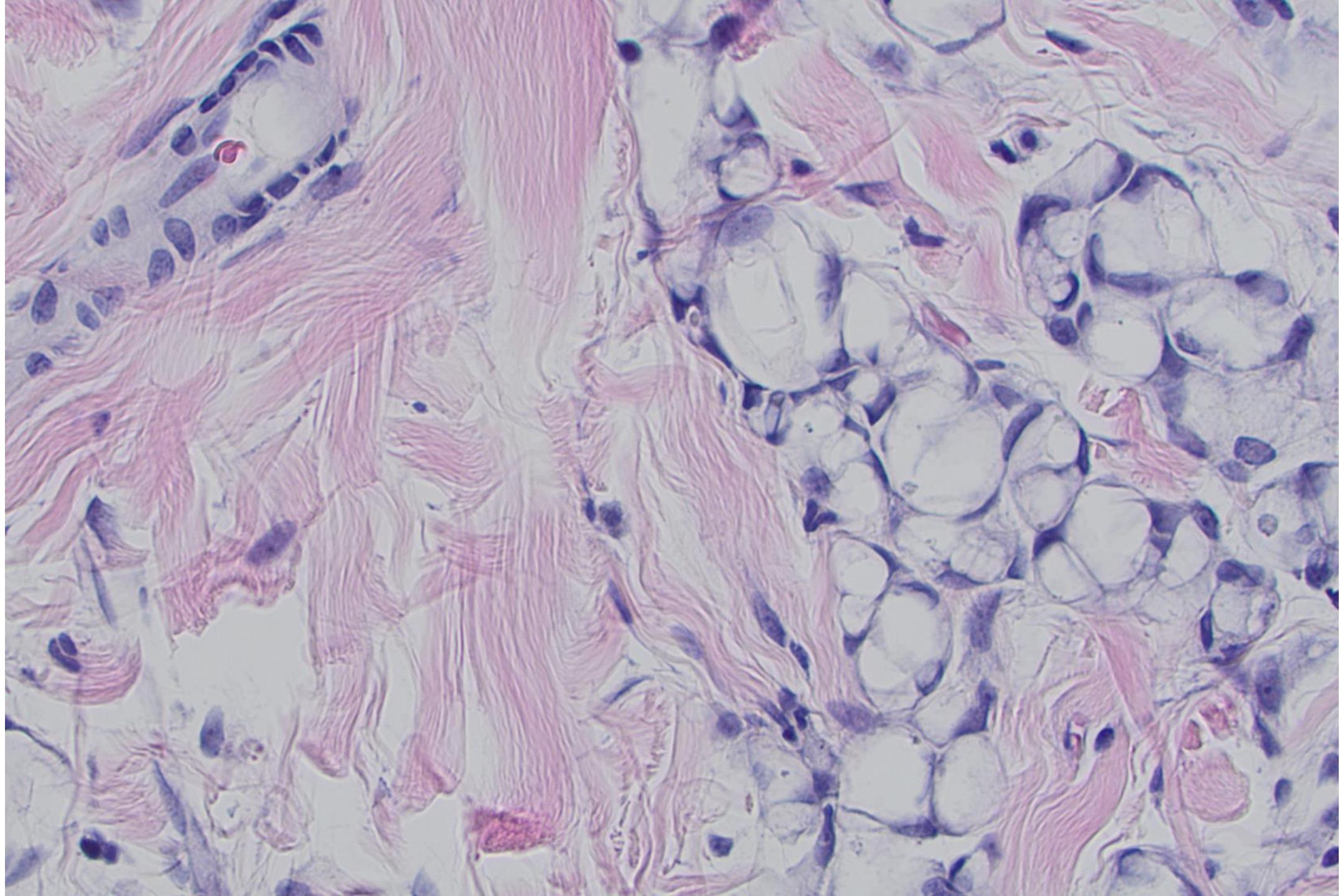

DIAGNOSIS?

23-1007

Gregory Rumore; Kaiser Permanente

Early 40's female with R Ovarian mass submitted for frozen section

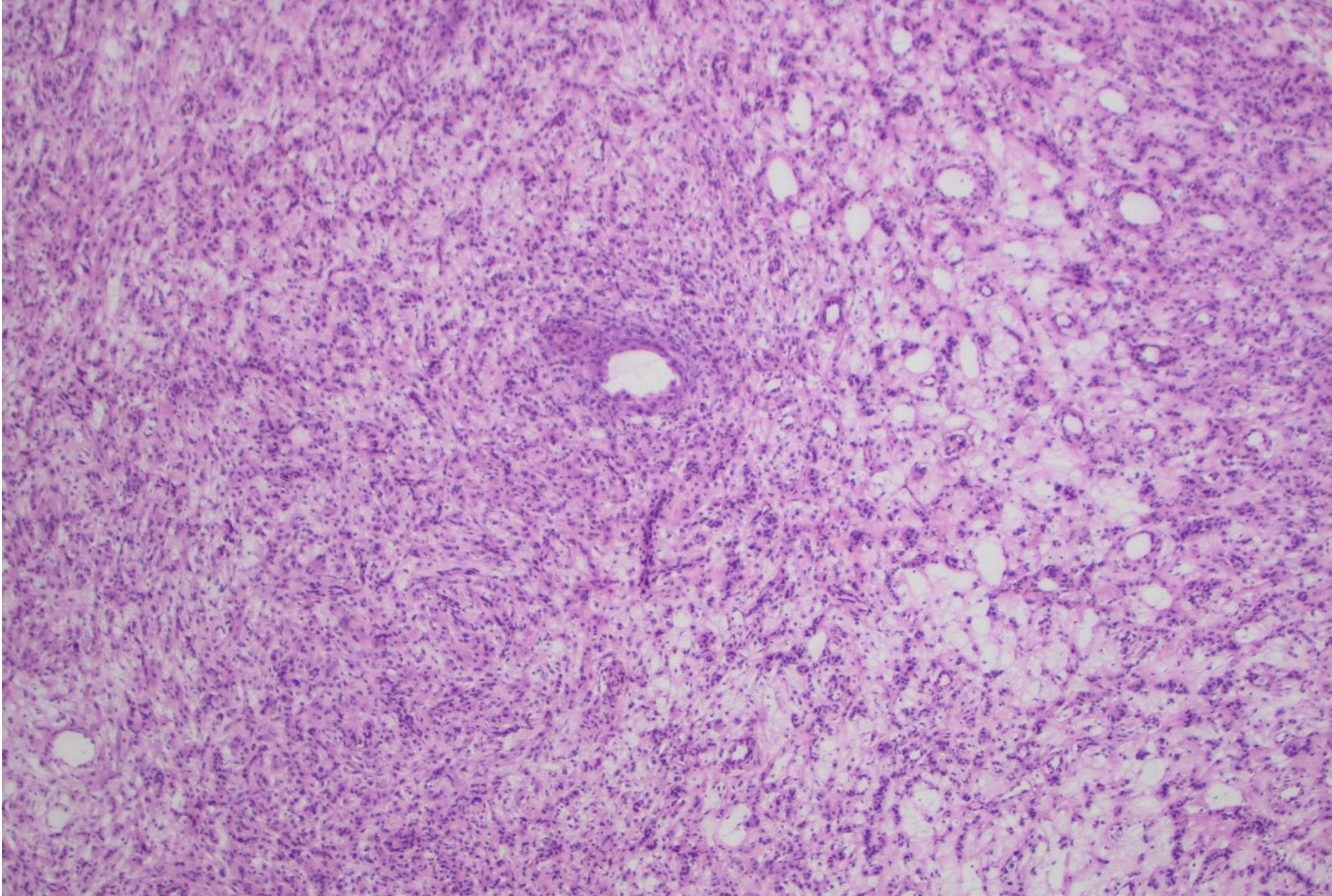

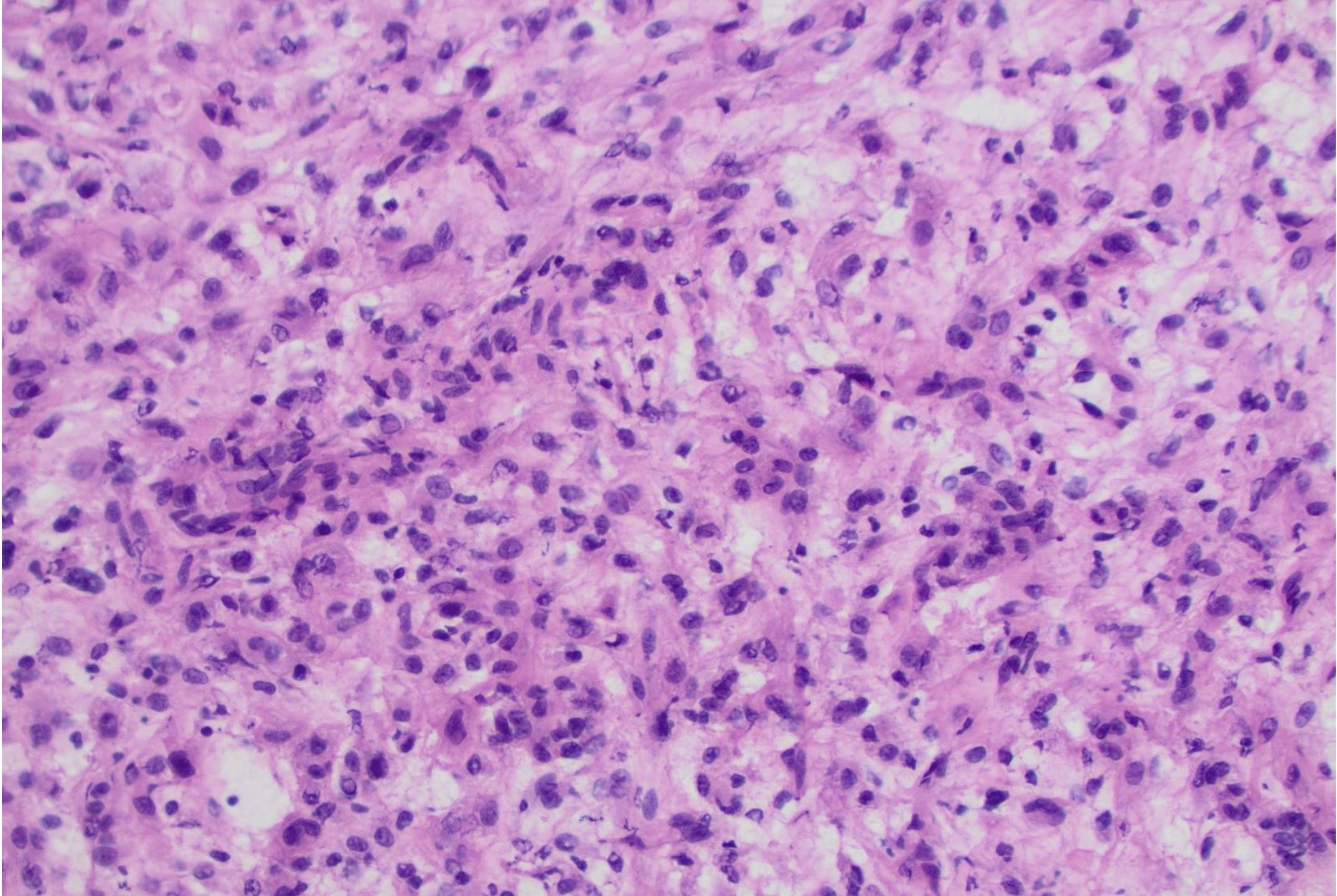

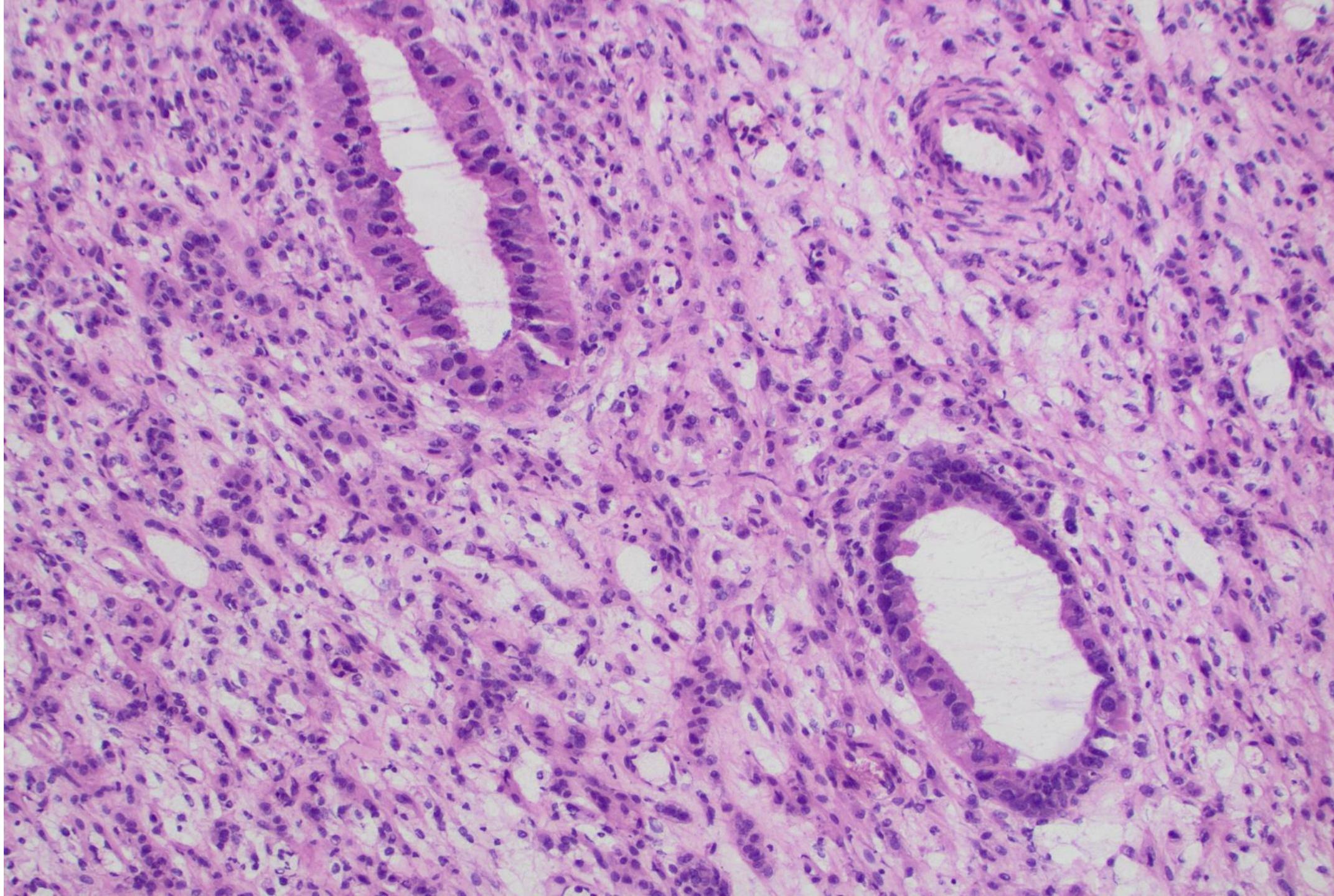

Diagnosis?

Uterus

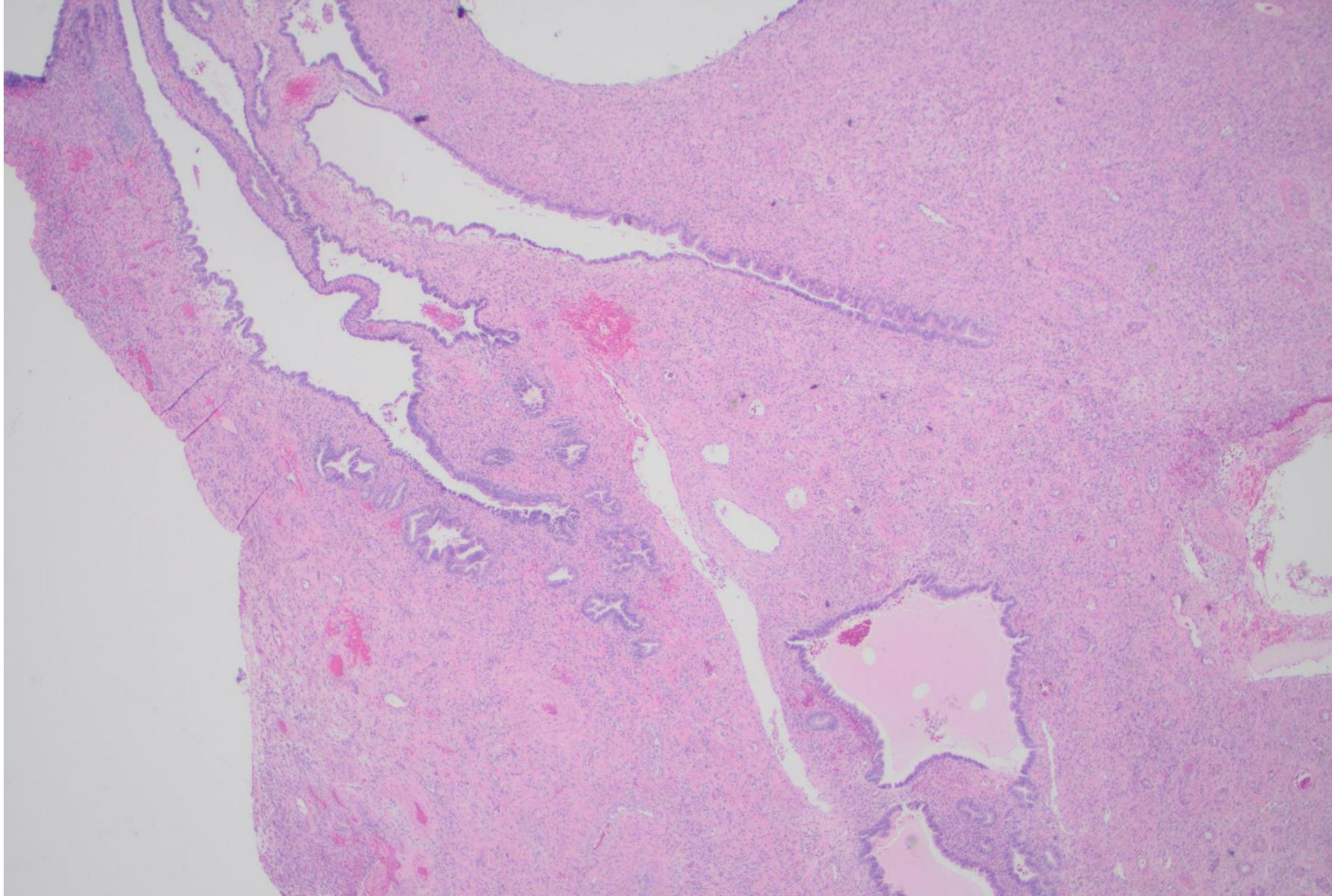

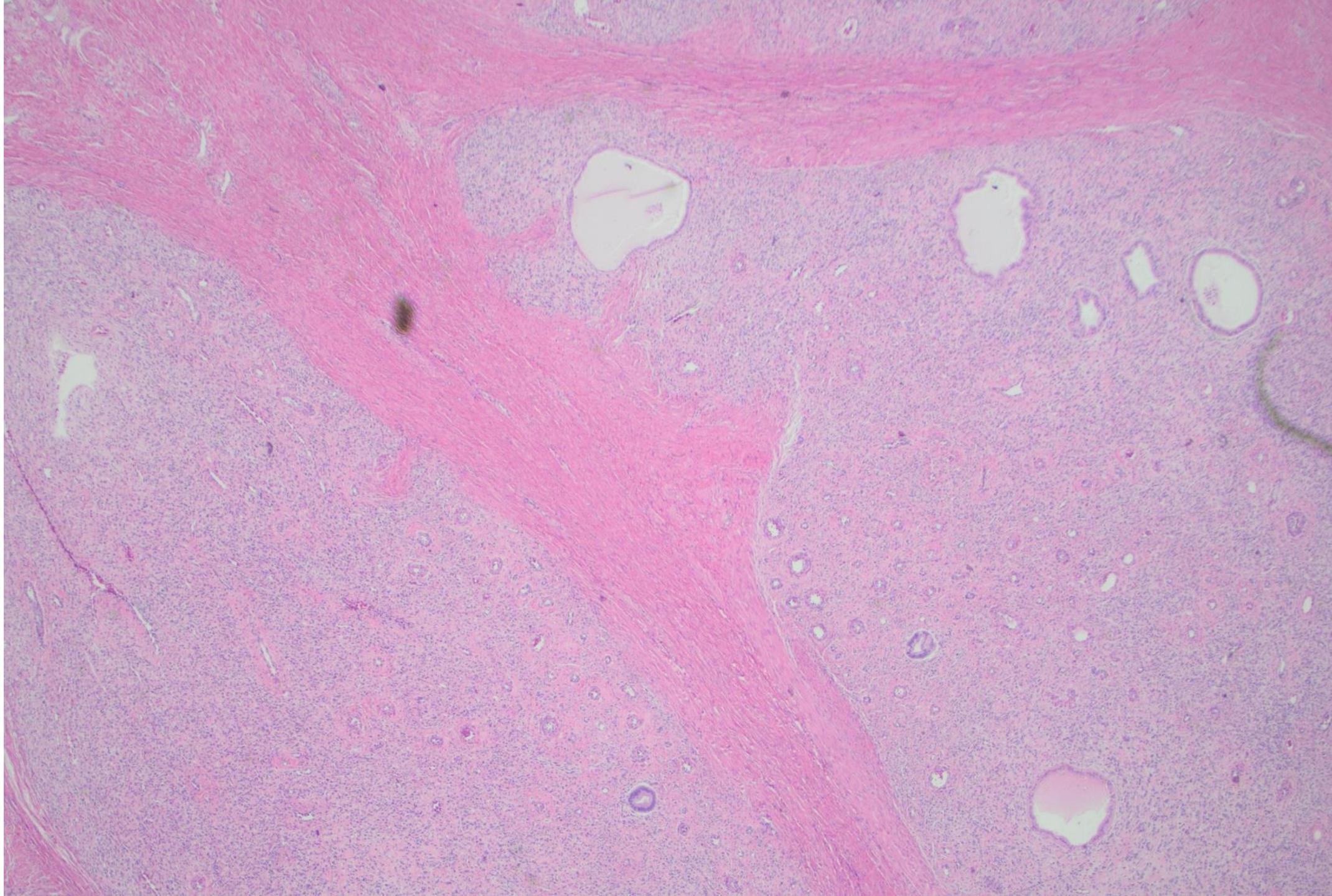

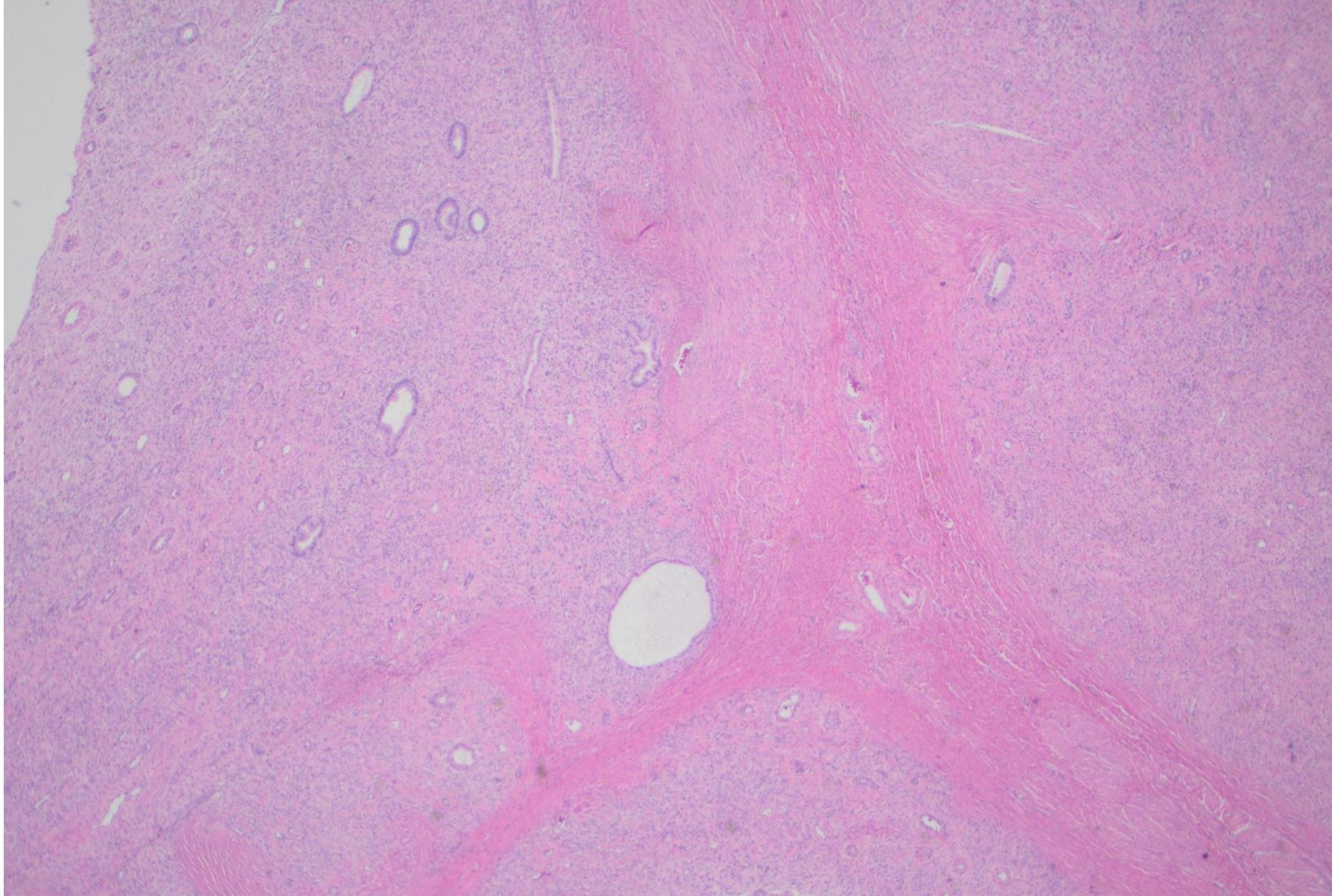

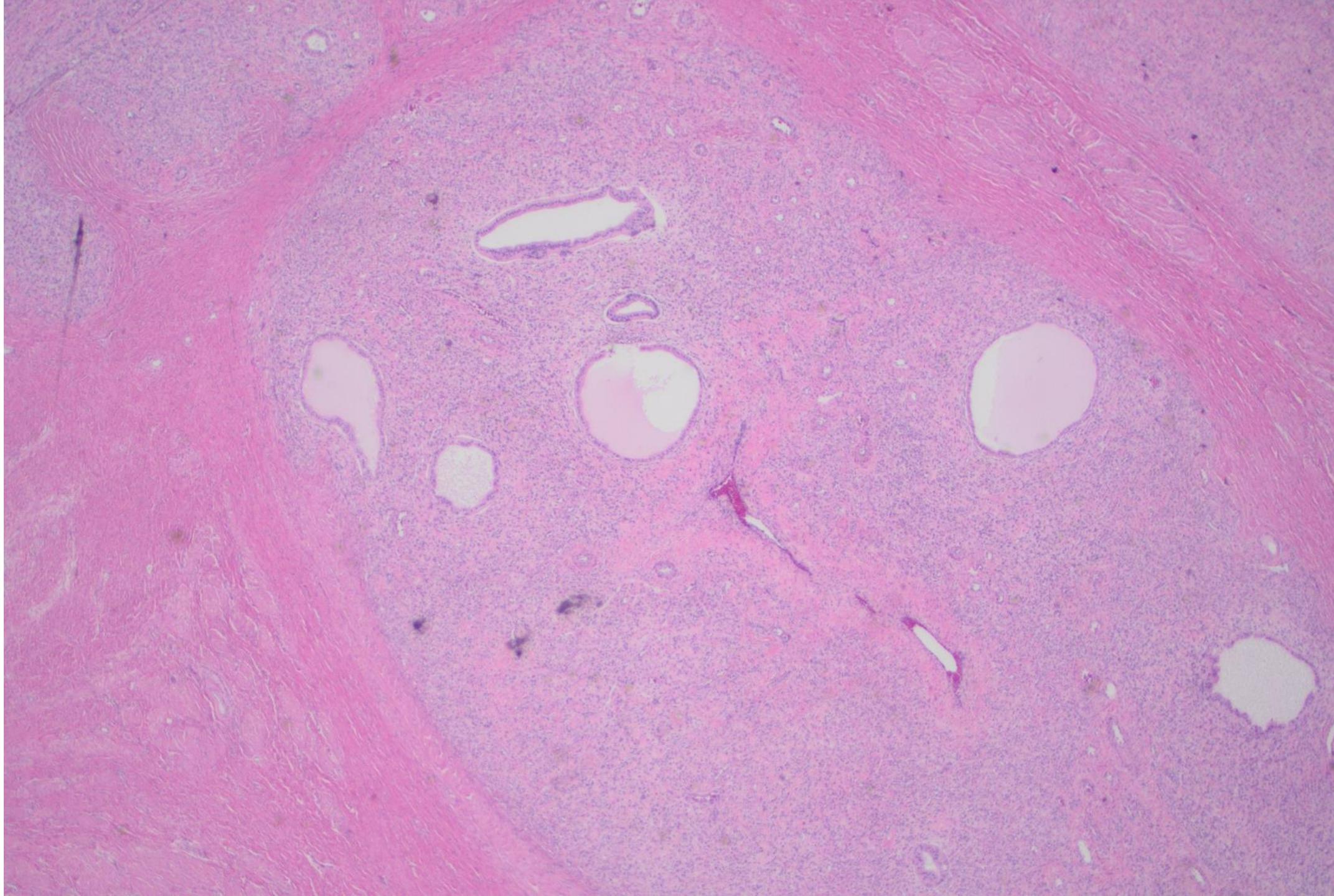

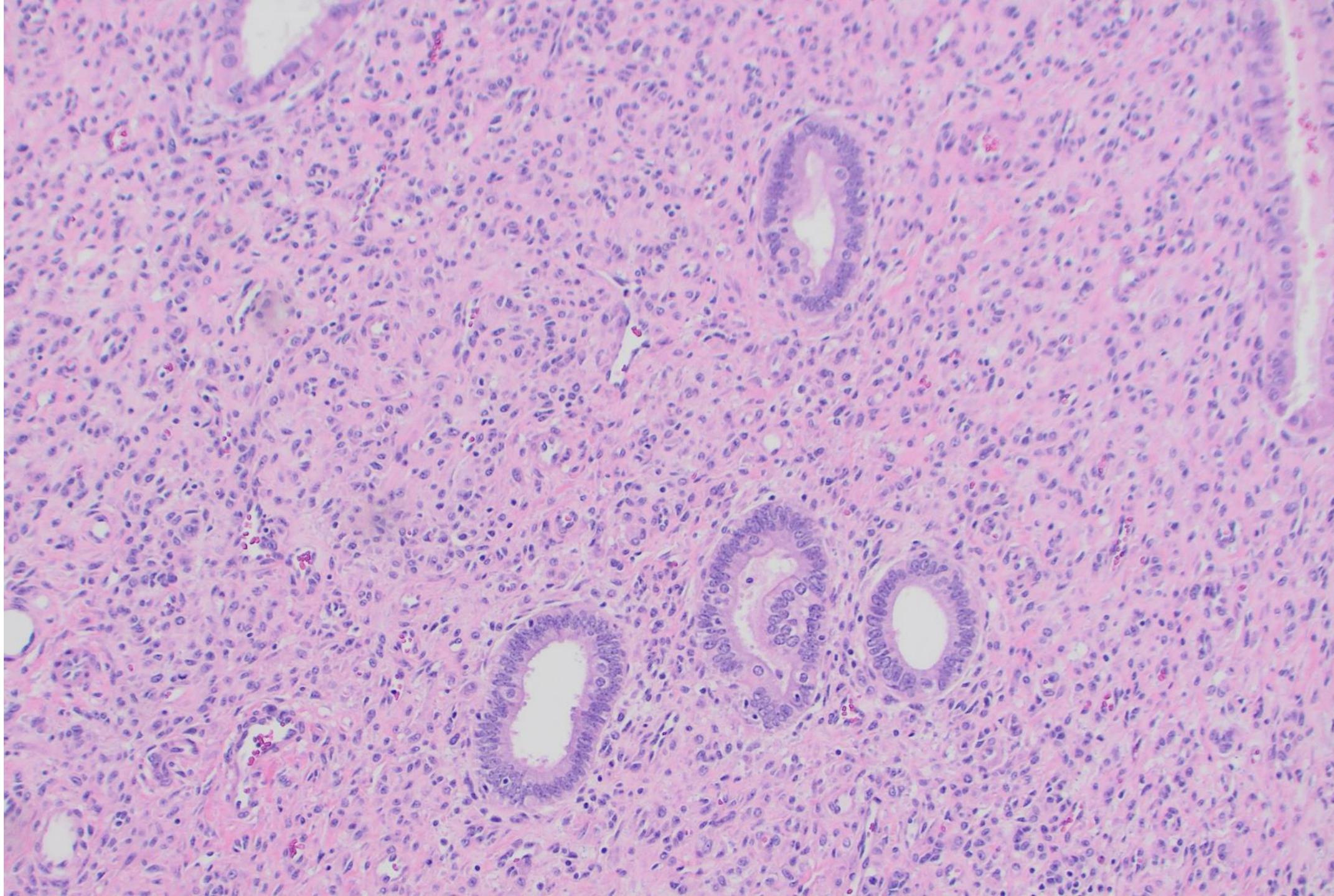

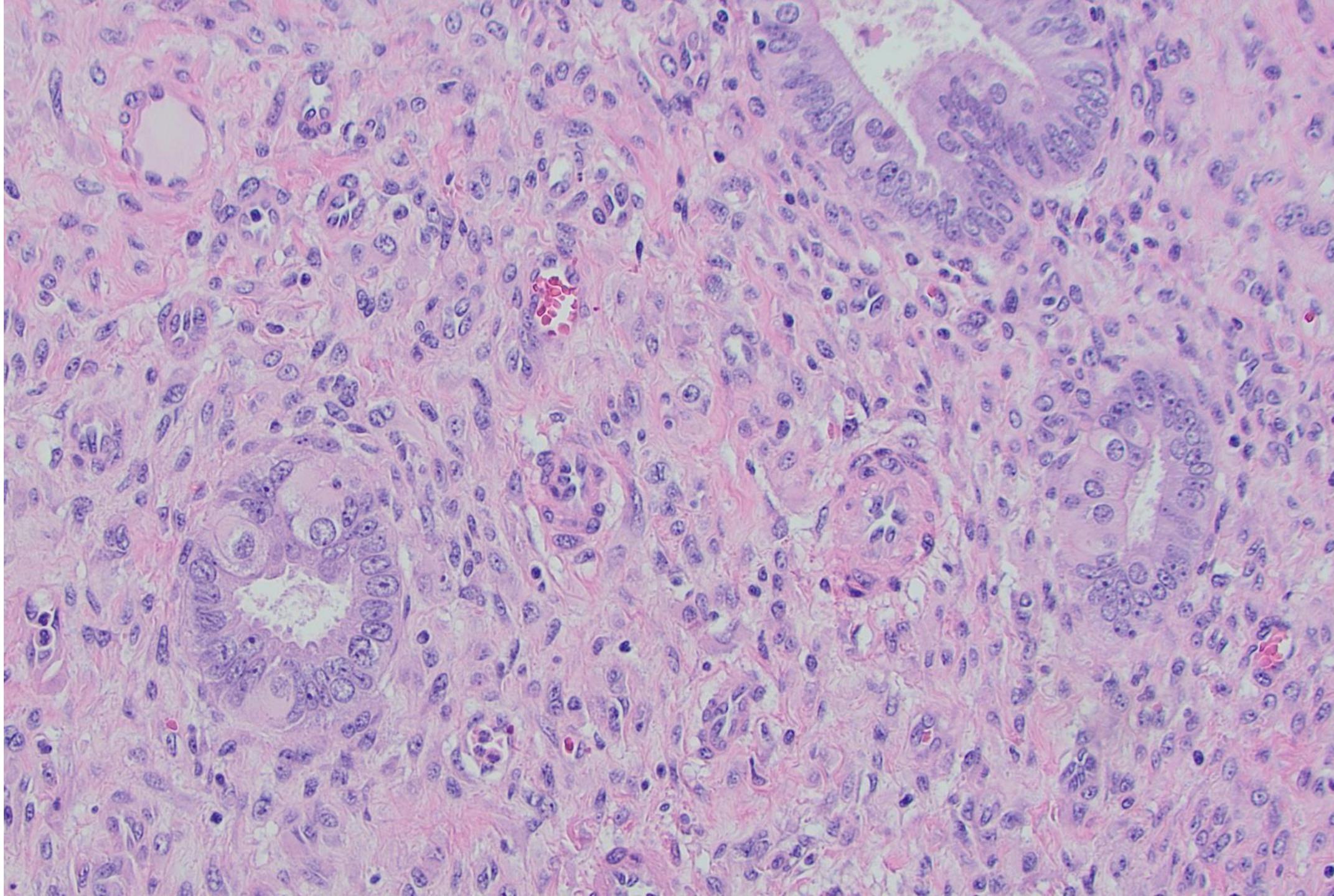

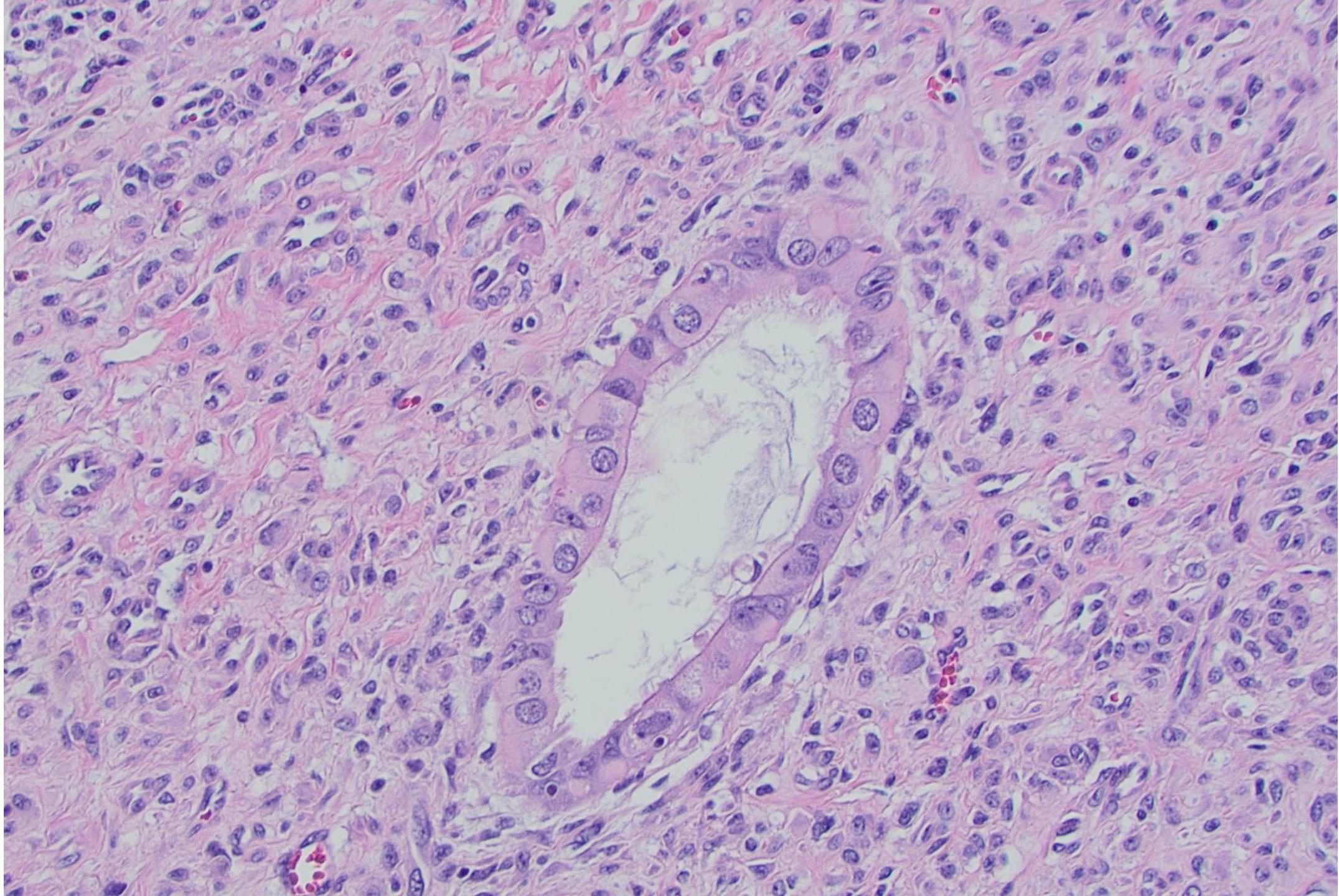

Left Fallopian tube





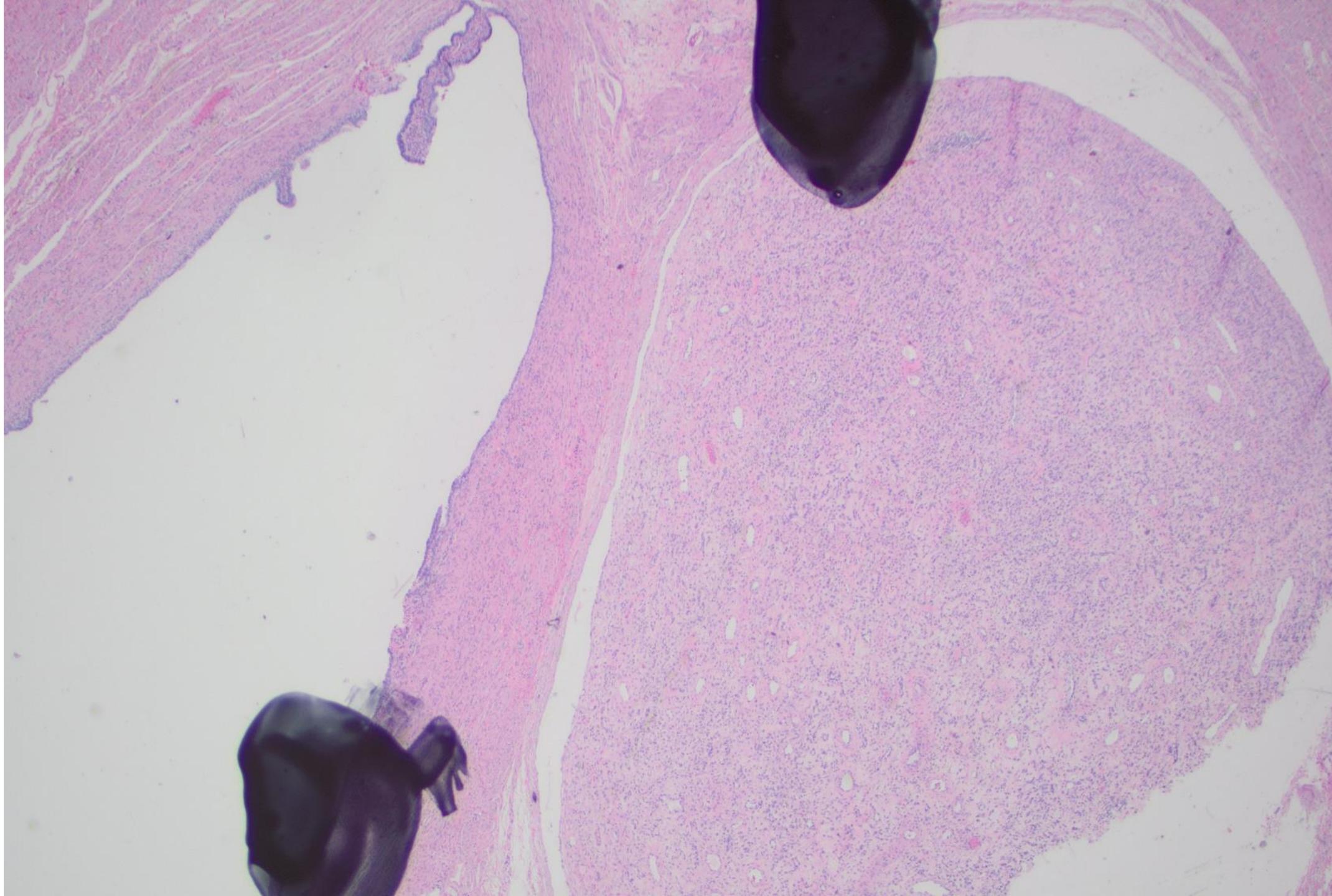

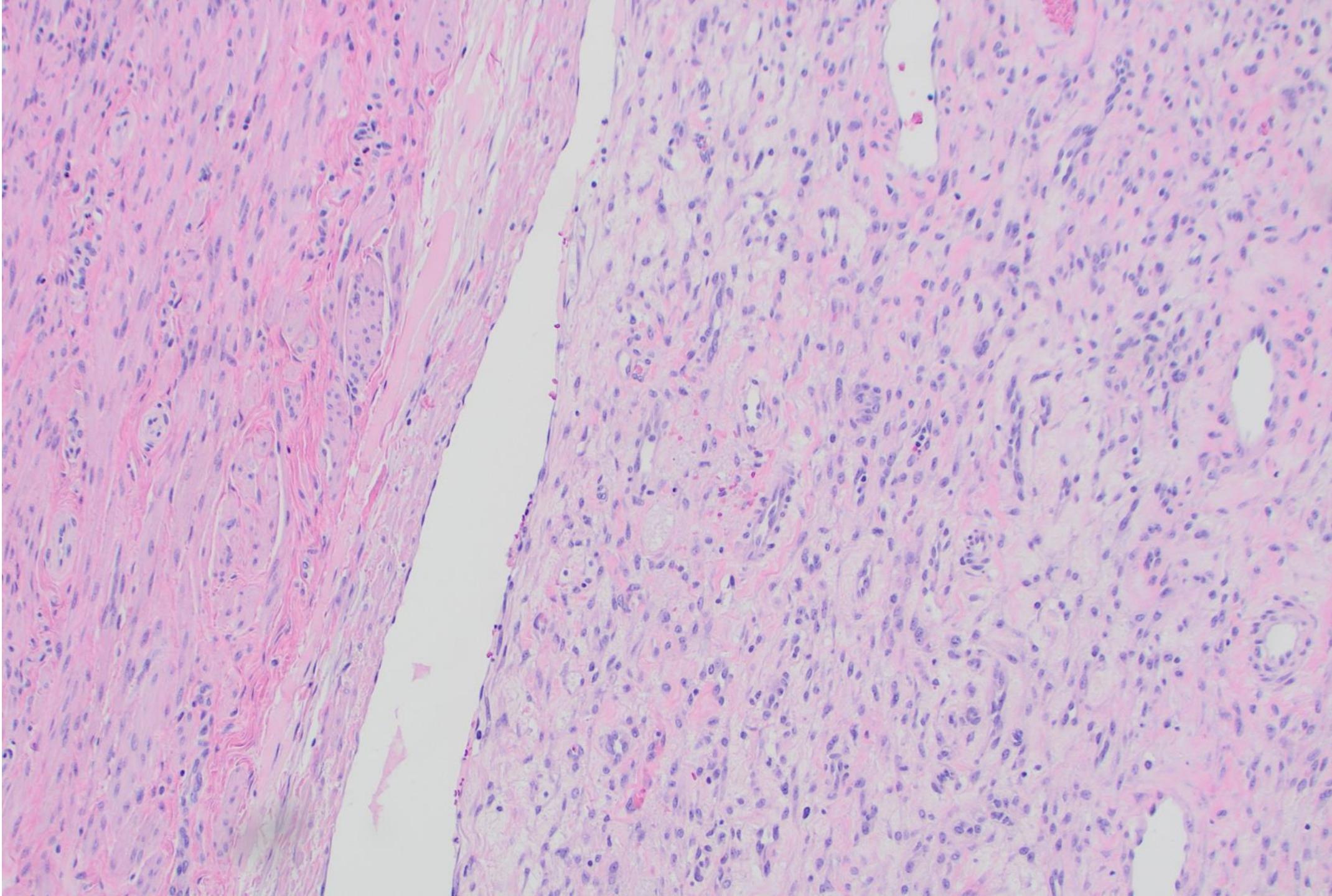

DIAGNOSIS?

23-1008

Megan Troxell/Adrian Lee Agostino; Stanford

70+ year old woman with bilateral renal masses? unilateral partial nephrectomy

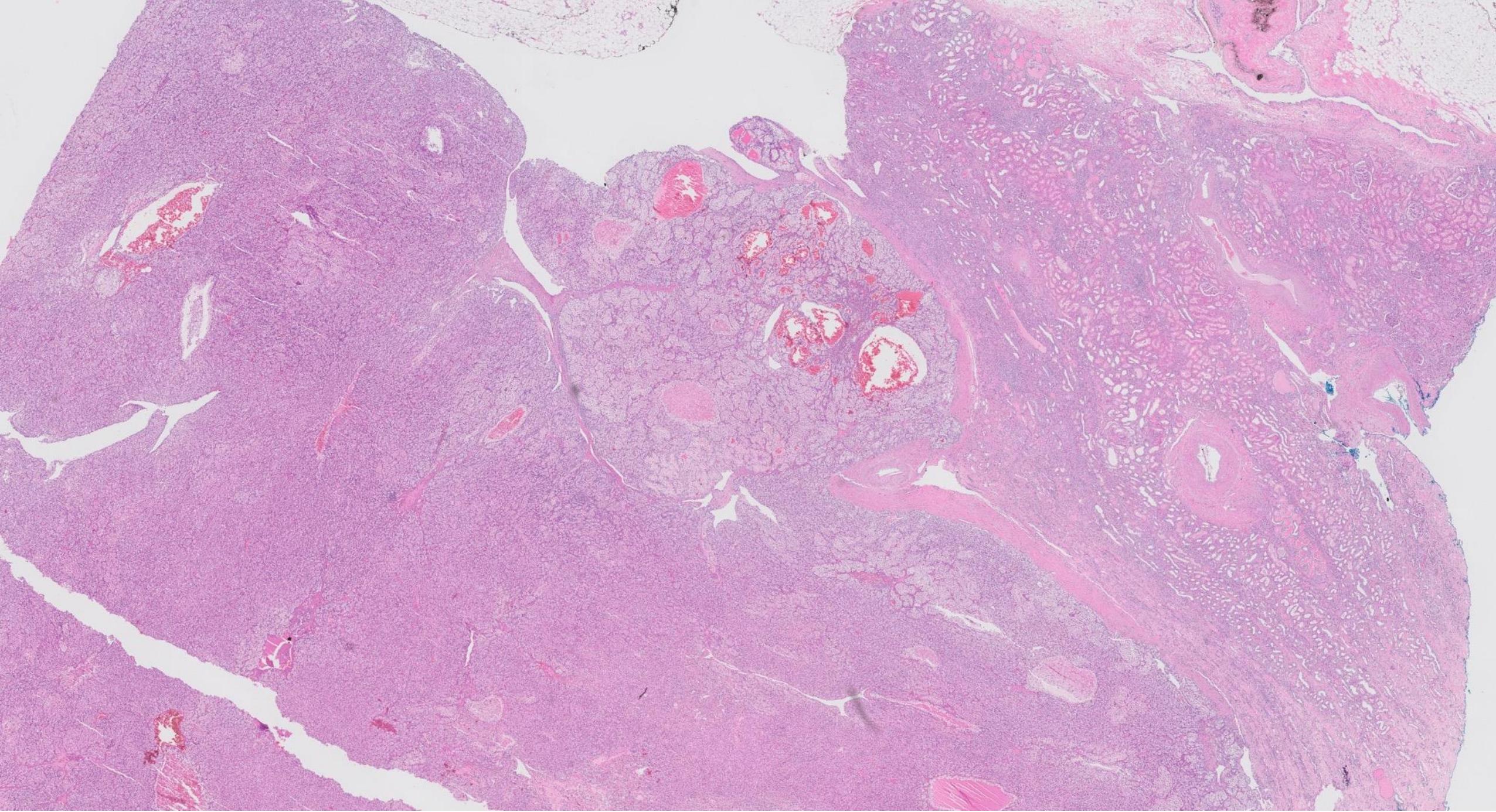

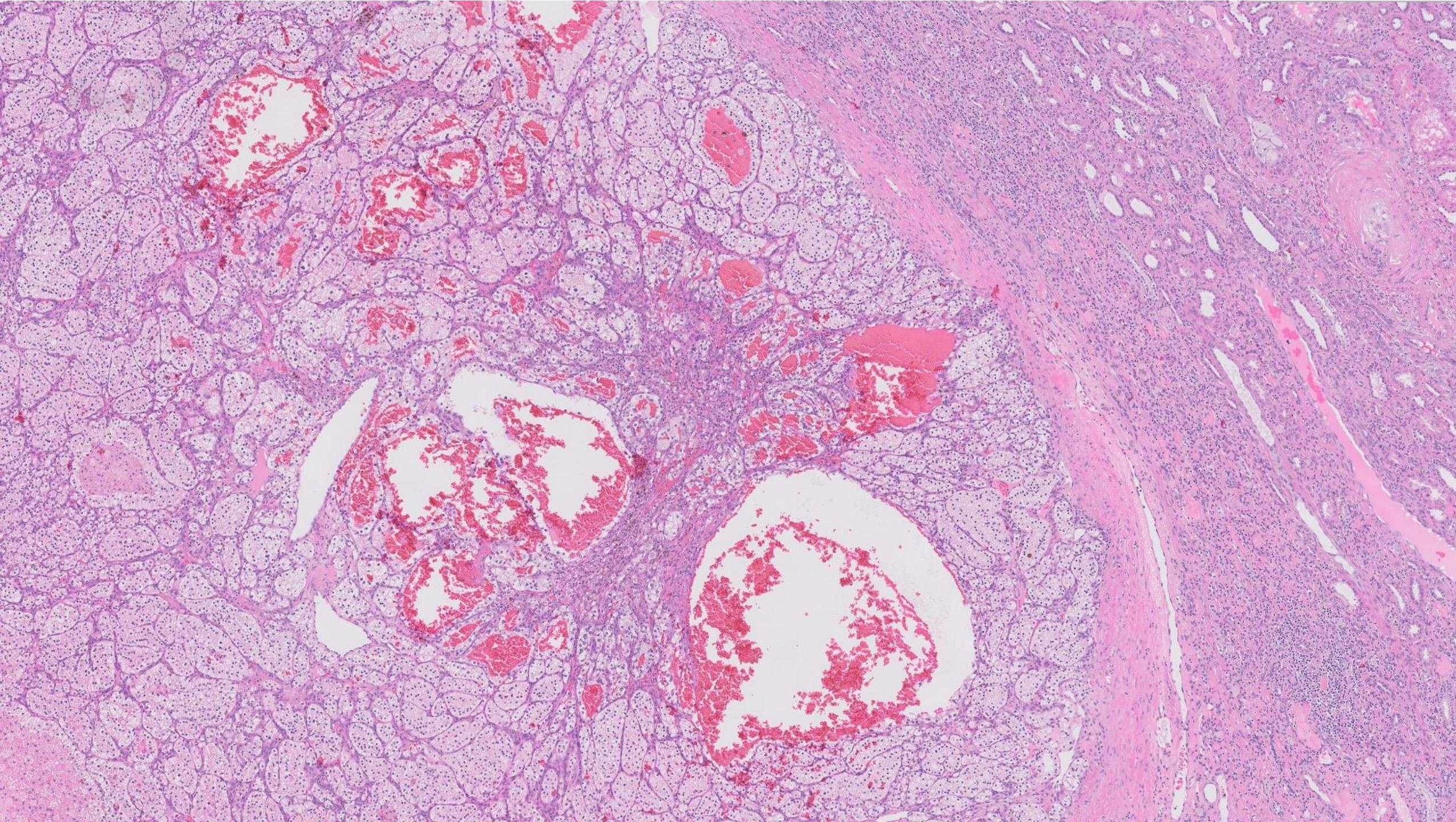

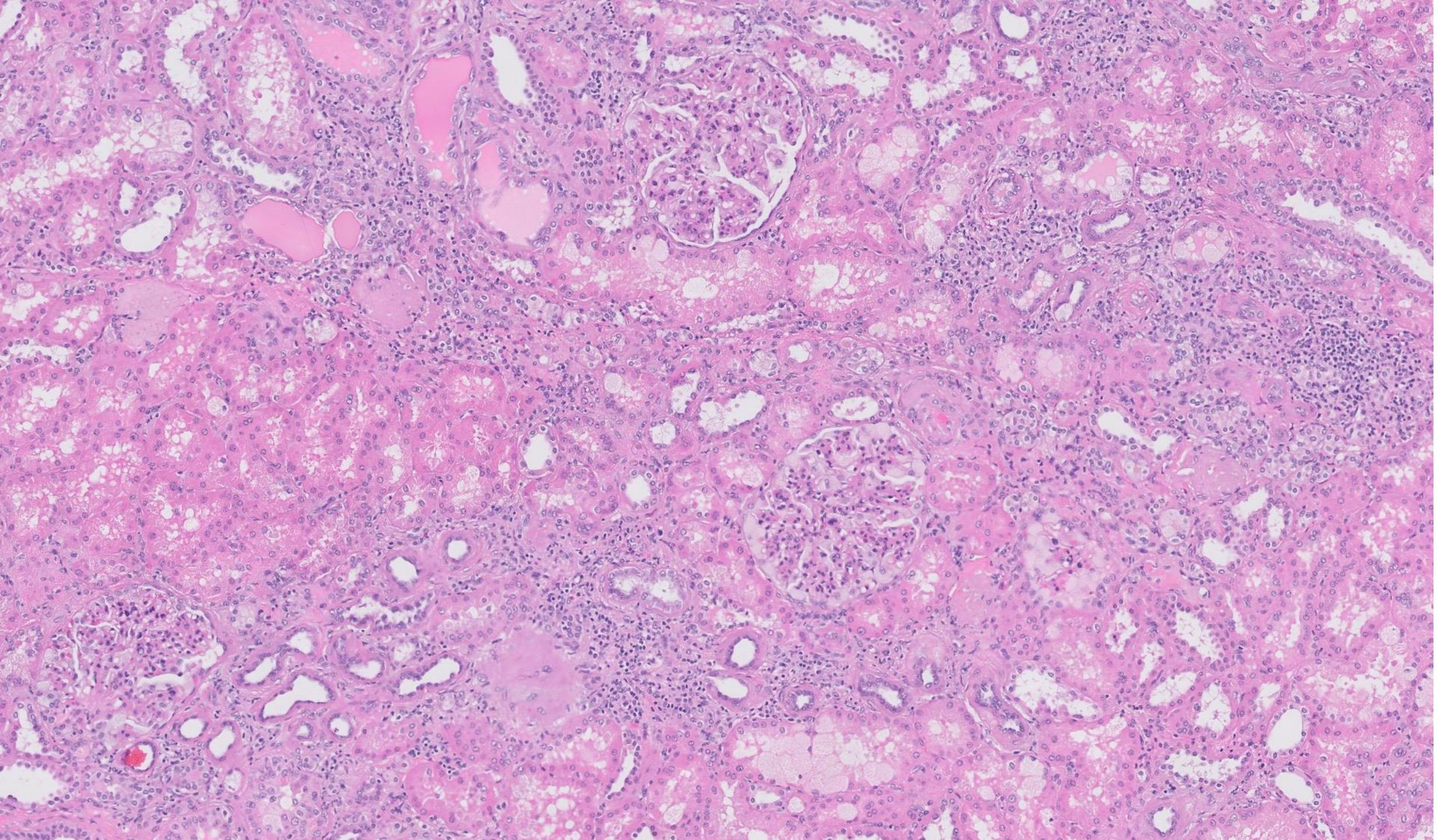

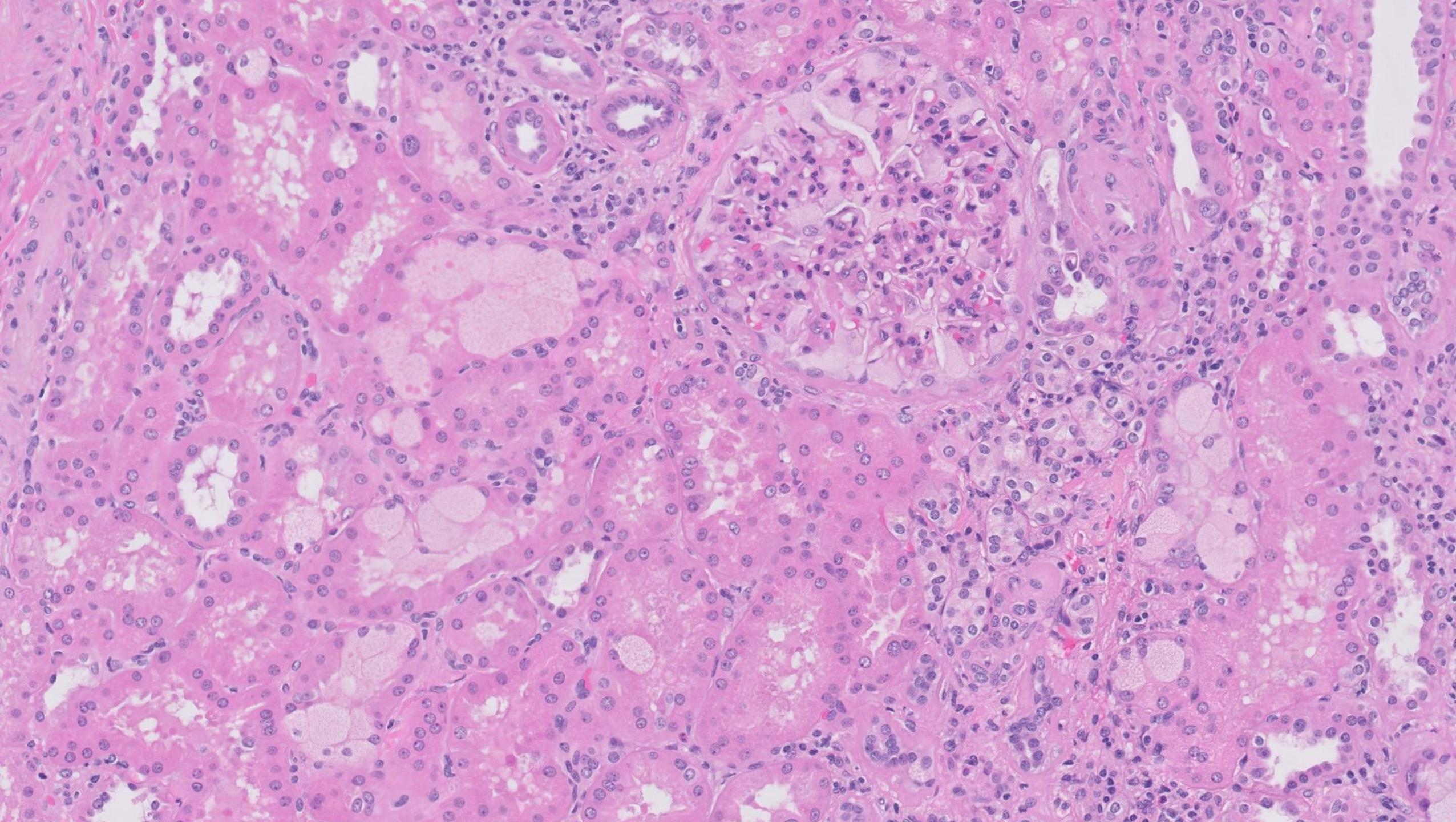

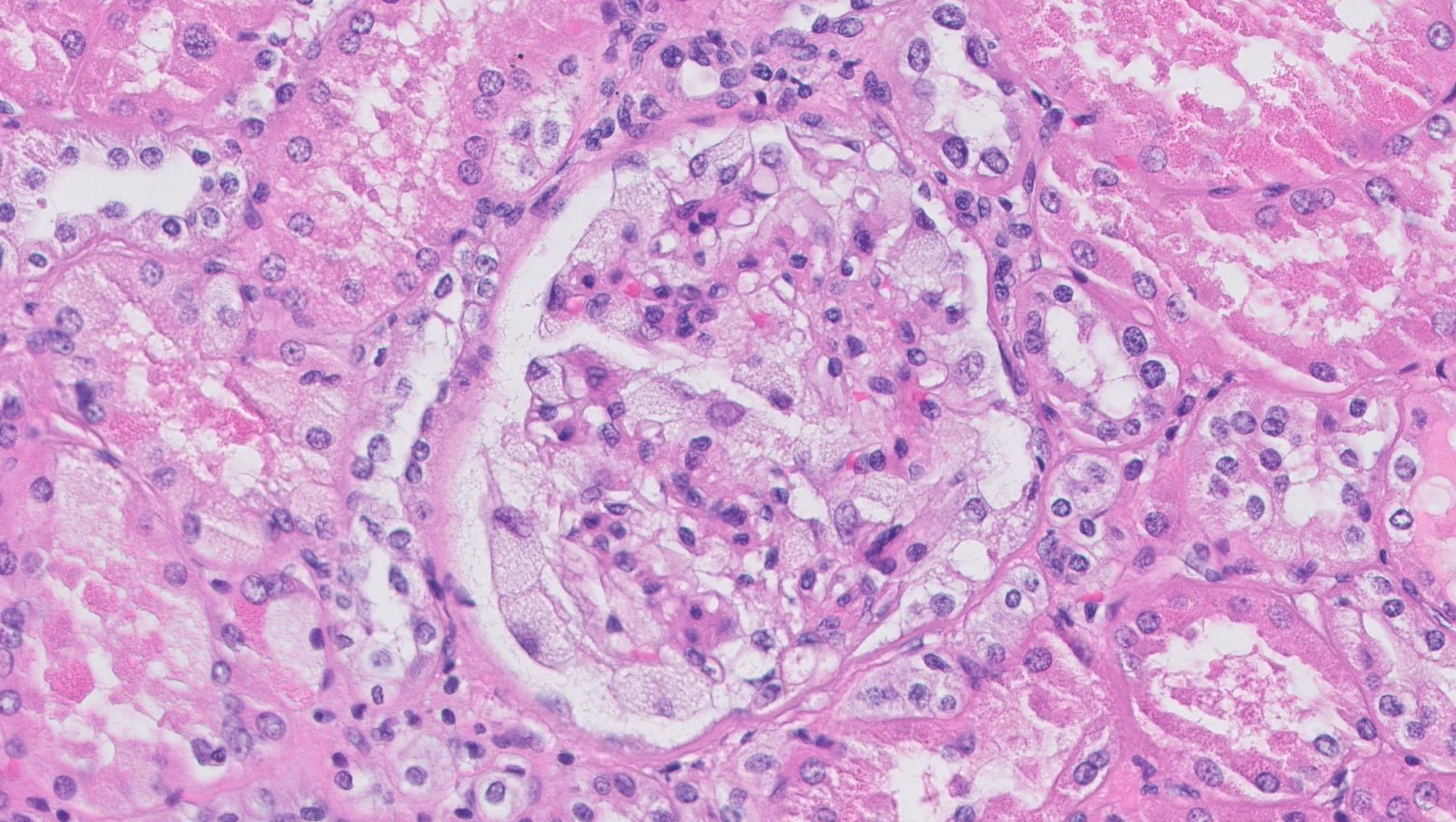

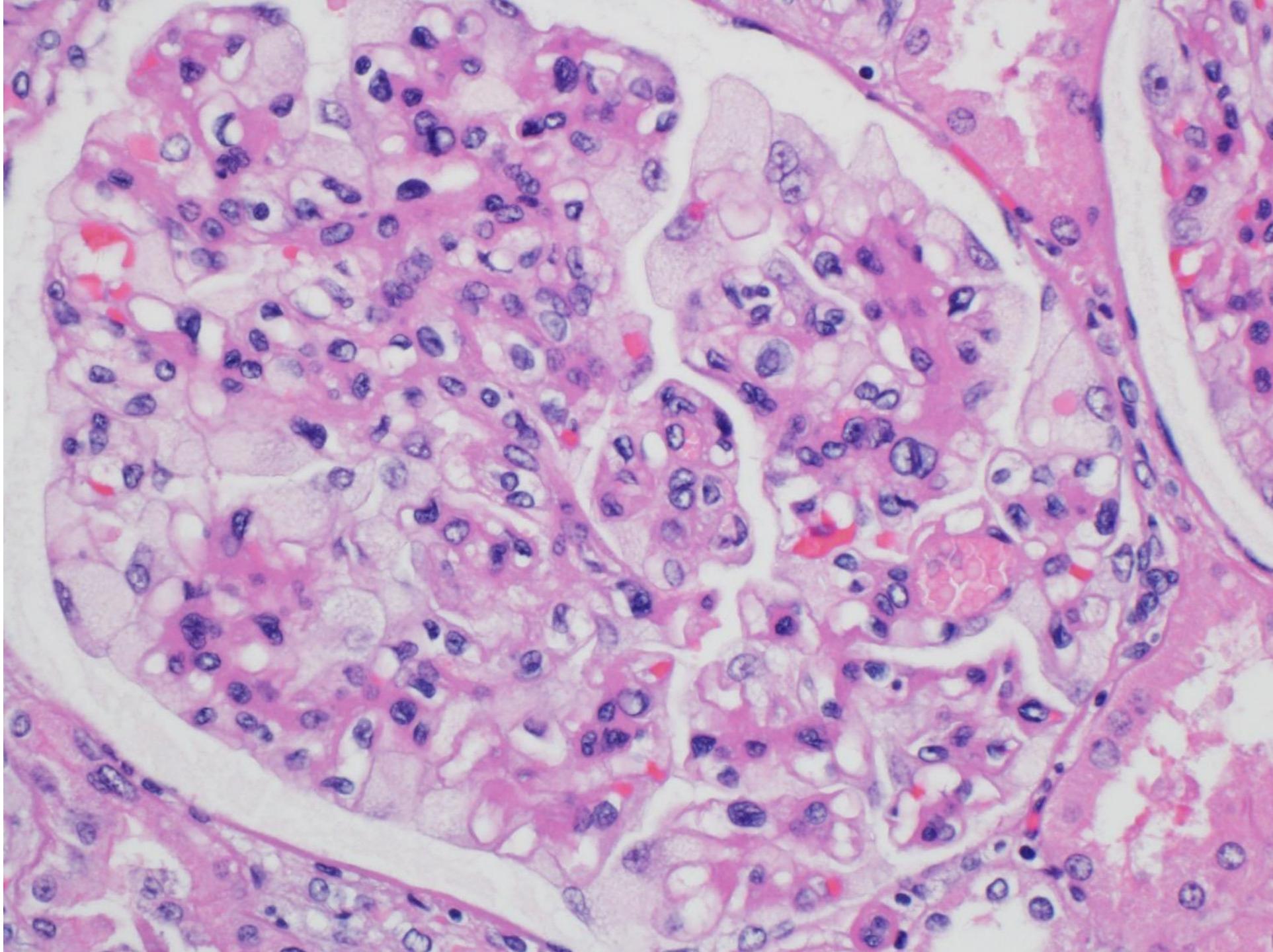

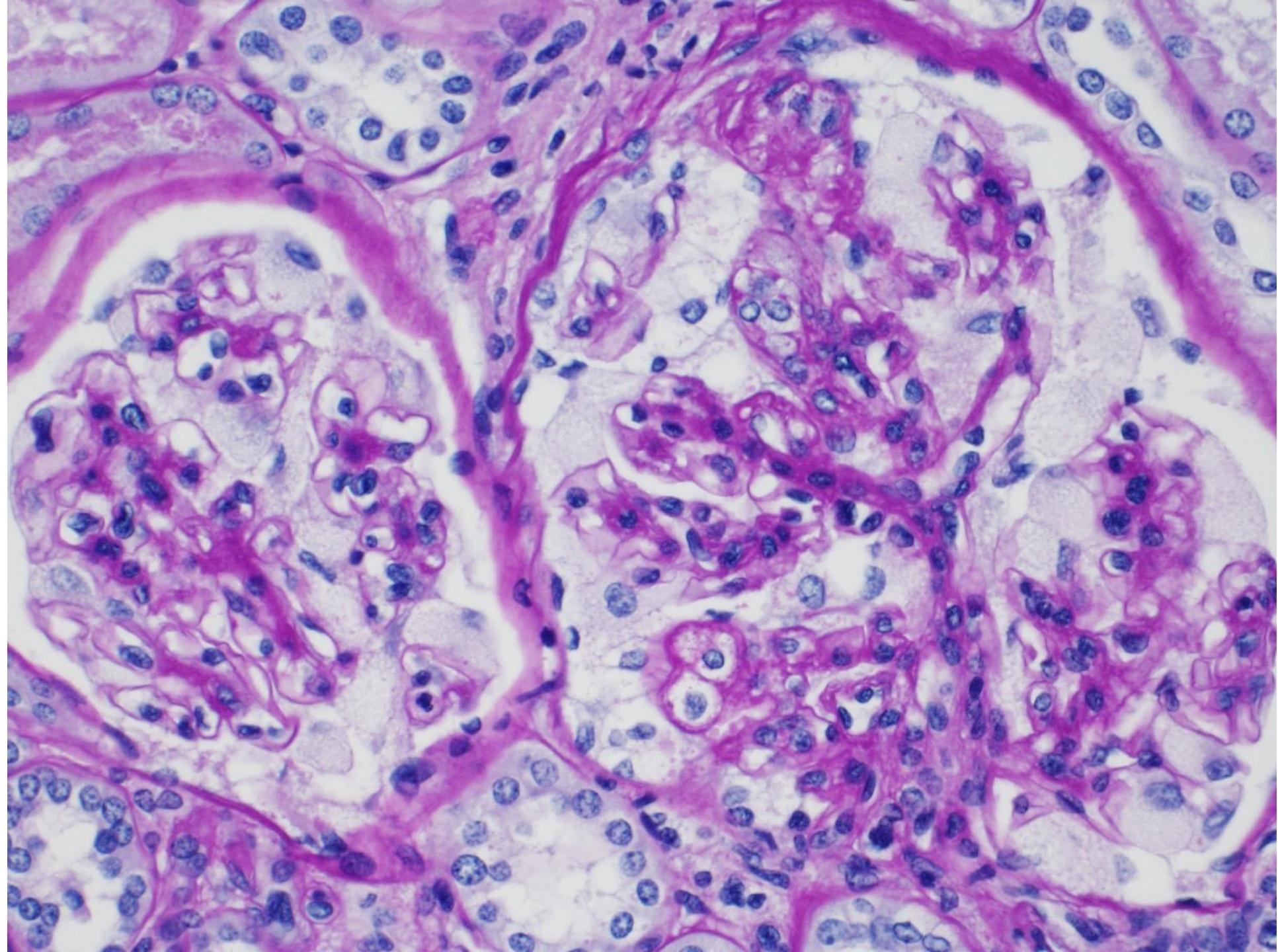

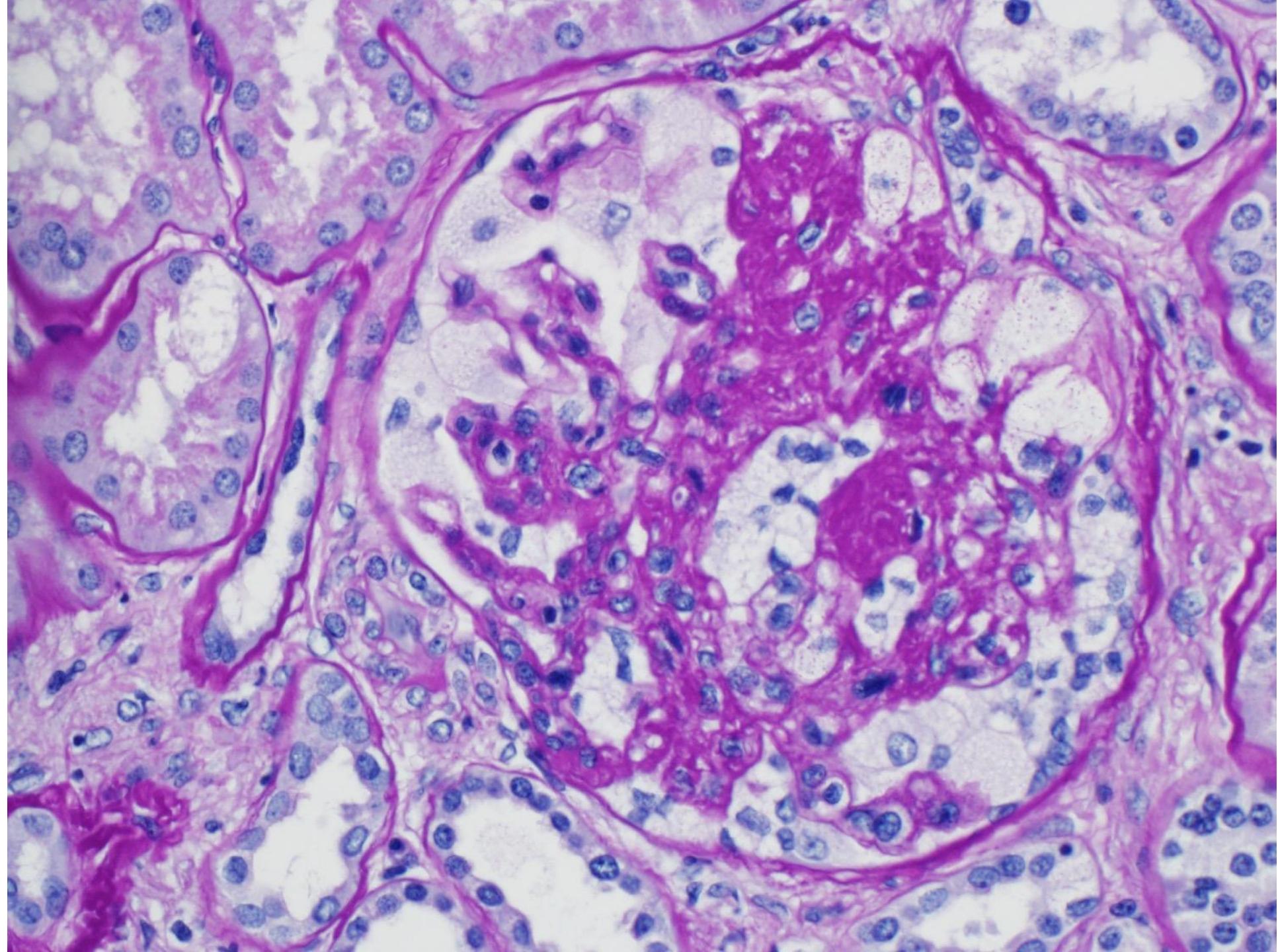

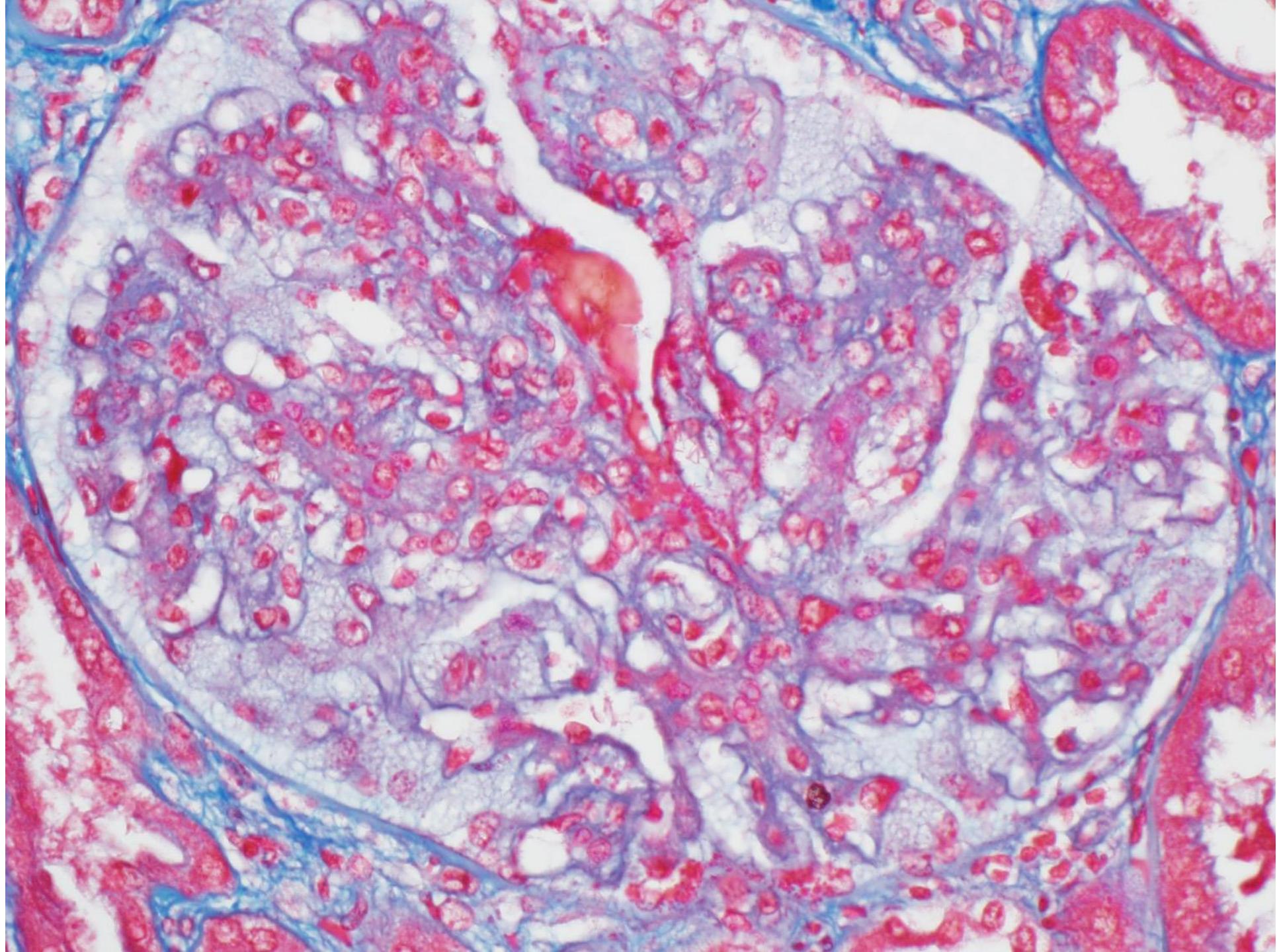

DIAGNOSIS?

